

Mitesh Karn

School of Medicine, Gandaki Medical College
Teaching Hospital and Research Center,
Pokhara, Nepal

Ranjan Sah

School of Medicine, Gandaki Medical College
Teaching Hospital and Research Center,
Pokhara, Nepal

Shabal Sapkota, MD

Neurosurgeon, Department of Neurosurgery,
Al Tadawi Specialty Hospital, Dubai,
United Arab Emirates

Phenytoin-induced gingival overgrowth



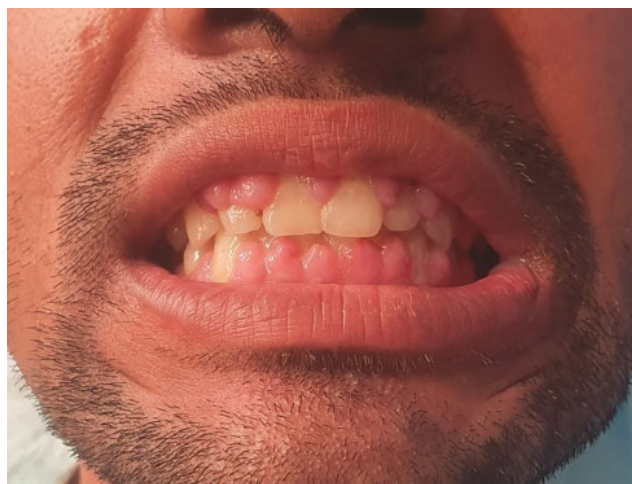

Figure 1. Pinkish overgrowths of the gingiva covering the tooth crowns.



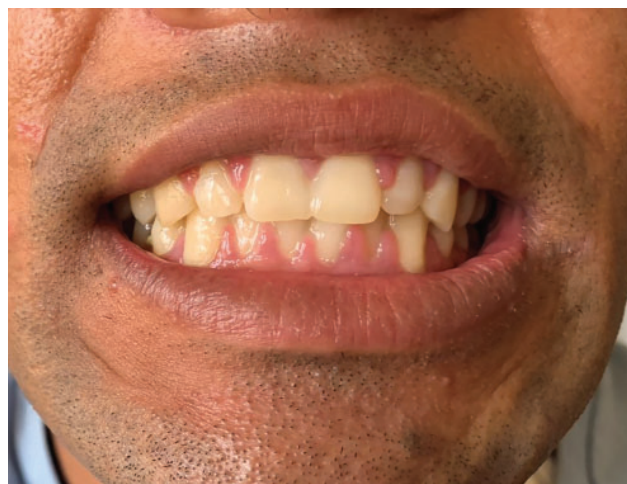

Figure 2. Follow-up examination showing regression of gingival growth.

A 27-YEAR-OLD MAN PRESENTED to our neurosurgery clinic with a 3-month history of lower-extremity weakness and slurred speech.

After a traffic accident 1 year earlier, he had undergone right decompressive hemicraniectomy to evacuate an acute subdural hematoma, and after an episode of posttraumatic seizure associated with the hemicraniectomy, he was prescribed phenytoin for seizure prophylaxis and has been taking it ever since.

The patient had no past history of significant neurologic abnormalities. On examination, a Medical Research Council grade of 4/5 was noted bilaterally in his lower limbs. Nerve conduction studies showed increased latency and decreased conduction velocity in major nerves of the lower limbs. No other abnormalities were noted relative to gait, reflexes, or autonomic

function, and he had no nystagmus or confusion.

Intraoral examination revealed generalized puffy, lobulated, swollen gums in the upper and lower jaws. The gingival swelling covered more than one-third of the tooth crown in the upper row and more than two-thirds in the lower row (**Figure 1**). The gingival lesions did not bleed on probing but were tender and suppurative at some places. In addition to gingival overgrowth, there was hypertrichosis over the upper and lower extremities.

Given the patient's history of phenytoin use and the known association of phenytoin with gingival overgrowth, his serum concentration of phenytoin was measured and was found to be greater than 40 µg/mL (reference range 10–20). Phenytoin-induced peripheral neuropathy and gingival overgrowth were diagnosed, and his antiseizure medication was changed to carbamazepine. After 2 months, the gingival growth had regressed significantly (**Figure 2**).

doi:10.3949/ccjm.89a.21107

Further, there was improved strength in the patient's lower extremities, and the hair growth over his arms and legs had lessened. We referred him to our periodontal department for further management.

■ GINGIVAL ENLARGEMENT

Inflammatory gingival enlargement is a risk in several clinical settings. It can occur after long-standing gingivitis secondary to local irritants such as dental plaque and calculus, as a complication of fractured teeth or ill-fitting dentures, and as a consequence of mouth-breathing.¹ Hereditary conditions such as gingival fibromatosis, Zimmermann-Laband syndrome, Rutherford syndrome, Ramon syndrome, and some lysosomal storage diseases can also cause gingival enlargement.^{2,3} Systemic conditions associated with generalized gingival enlargement include leukemia, granulomatosis with polyangiitis, sarcoidosis, and tuberculosis.

Drug-induced gingival overgrowth also causes diffuse gingival enlargement. In most cases, the diagnosis can be made on the basis of the history, physical examination, laboratory investigation, and histopathologic testing, as well as associated systemic features present in many of these conditions.

A drug side effect

Drug-induced gingival overgrowth is a notable side effect of anticonvulsant drugs (phenytoin, vigabatrin, ethosuximide, topiramate, lamotrigine, valproate, phenobarbital), immunosuppressants (cyclosporine, tacrolimus, sirolimus), and calcium channel blockers (nifedipine, felodipine, verapamil, diltiazem).⁴ Phenytoin is the most common culprit, and gingival enlargement is reported in up to 50% of patients who take the drug.⁵ It has a direct action on high-activity

gingival fibroblasts, and the related severity of gingival enlargement is dose-dependent.⁶

Drug-induced gingival overgrowth usually presents as enlargement of gingival tissue that encroaches on the tooth crowns. Secondary inflammation of these lesions leads to gum bleeding and discomfort with chewing or toothbrushing. It is diagnosed clinically when a patient has gingival enlargement, is taking a medication from one of the causative classes, and has no intraoral or general physical examination features that suggest an inflammatory, hereditary, or systemic condition.

Discontinuing the offending drug coupled with meticulous oral hygiene may lead to resolution, but surgical intervention to the gingiva is usually required.⁶ Seizure prophylaxis is not indicated in all cases of posttraumatic seizure. However, because our patient had a history of late posttraumatic seizure, we changed his medication from phenytoin to carbamazepine, a safer alternative, rather than stop his anti-seizure treatment.

Phenytoin treatment: Educate and monitor

Phenytoin is commonly used for prophylaxis and treatment of epilepsy. Clinicians who prescribe it are advised to educate their patients regarding the adverse effects of phenytoin-like drugs and to monitor patients at consistent intervals. Dental referral is advisable for patients who are taking phenytoin and develop gingival hypertrophy, not only for proper management of the condition but also to enhance motivation to maintain proper oral hygiene. ■

■ DISCLOSURES

The authors report no relevant financial relationships which, in the context of their contributions, could be perceived as a potential conflict of interest.

■ REFERENCES

1. **Agrawal AA.** Gingival enlargements: differential diagnosis and review of literature. *World J Clin Cases* 2015; 3(9):779–788. doi:10.12998/wjcc.v3.i9.779
2. **Pouloupoulos A, Kittas D, Sarigelou A.** Current concepts on gingival fibromatosis-related syndromes. *J Invest Clin Dent* 2011; 2(3): 156–161. doi:10.1111/j.2041-1626.2011.00054.x
3. **Machut KZ, Zoltowska A.** Manifestations of lysosomal storage diseases in the stomatognathic system—a literature review. *J Stoma* 2019; 72(3):129–134. doi:https://doi.org/10.5114/jos.2019.87532
4. **Tungare S, Paranjpe AG.** Drug induced gingival overgrowth. In: StatPearls. Treasure Island, FL: StatPearls Publishing; 2021.
5. **Urolagin SS, Swaroop D, Agrawal C, Dholakia P, Karalwad MB.** Management of phenytoin-induced gingival enlargement in a patient with antiphospholipid antibody syndrome: a rare case report. *J Indian Soc Periodontol* 2016; 20(5):561–564. doi:10.4103/0972-124X.201693
6. **Chacko LN, Abraham S.** Phenytoin-induced gingival enlargement. *BMJ Case Rep* 2014; 2014:bcr2014204670. doi:10.1136/bcr-2014-204670

Address: Shabal Sapkota, MD, Department Neurosurgery, Al Tadawi Specialist Hospital, 13079, Near Red Crescent, Garhoud Street, Al Garhoud, Dubai, UAE; shabalsapkota@gmail.com