

Firas El-Baba, MD

Division of Pulmonary, Critical Care and Sleep Medicine, Wayne State University School of Medicine, Detroit, MI

Donovan Watza, PhD

Division of Pulmonary, Critical Care and Sleep Medicine, Wayne State University School of Medicine, Detroit, MI

Ayman O. Soubani, MD

Professor of Medicine, Wayne State University School of Medicine; Medical Director, Medical ICU, Harper University Hospital; Service Chief, Pulmonary and Critical Care, Karmanos Cancer Center; Medical Director, Critical Care Service, Karmanos Cancer Center, Detroit, MI



**BRIEF ANSWERS
TO SPECIFIC
CLINICAL
QUESTIONS**

Q: Is *Aspergillus* isolated from respiratory cultures clinically significant?

A: It depends on the patient's symptoms, underlying lung condition, immune status, and radiologic findings.

Because *Aspergillus* is ubiquitous, many patients have false-positive findings on respiratory culture and need no additional workup or treatment. But positive respiratory cultures may also indicate underlying serious lung disease. A thorough history to detect symptoms, underlying chronic lung disease, or an immunocompromising state followed by targeted laboratory tests and radiologic evaluation are adequate to ascertain the significance of this finding in the vast majority of patients.

See Editorial page 541

■ THREE MAJOR GROUPS OF DISEASE

Aspergillus is an environmentally ubiquitous and easily aerosolized mold encountered through daily exposure.¹ Broadly, *Aspergillus*-related lung diseases can be categorized into 3 major groups (Figure 1).

Allergic bronchopulmonary aspergillosis (ABPA) is an inflammatory lung condition caused by hypersensitivity reaction to *Aspergillus* antigens that almost exclusively occurs in patients with asthma or cystic fibrosis.² Allergic reactions that do not fulfill the criteria for ABPA include *Aspergillus* sensitization and severe asthma with fungal sensitization.

Invasive pulmonary aspergillosis (IPA). IPA, unlike ABPA and chronic aspergillosis, is a severe, life-threatening, and often systemic disease process caused by *Aspergillus* species invading blood vessels, classically presenting in severely immunocompromised hosts and critically ill patients.³ A rare form of IPA is invasive *Aspergillus* tracheobronchitis.

Chronic pulmonary aspergillosis is an umbrella term for a spectrum of disease patterns typically occurring in immunocompetent hosts with underlying lung diseases such as tuberculosis, chronic obstructive pulmonary disease, sarcoidosis, lung cancer, and lung radiation exposure and presenting with cavitary lesions that may progress slowly over time.⁴

■ WHEN IS A POSITIVE CULTURE CLINICALLY SIGNIFICANT?

Aspergillus infections, most commonly with *A fumigatus* and *A flavus*, account for approximately 15,000 hospitalizations and an estimated \$1.2 billion in hospital costs annually across the United States.⁵ Therefore, it is not uncommon for physicians to encounter an *Aspergillus*-positive respiratory culture in the clinical setting. This begets the question, Is the finding clinically significant?

In an adult patient without significant medical history, isolation of *Aspergillus* species in respiratory culture is likely a false-positive finding due to contamination or colonization of the respiratory flora by these ubiquitous fungal organisms. In hospitalized patients who undergo routine respiratory cultures, 80% to 90% of those with positive *Aspergillus* findings do not have significant aspergillosis lung disease.^{6,7} Even in patients with proven *Aspergillus* pulmonary infection, respiratory cultures are positive in 20% to 50% of patients, and as such the isolation of *Aspergillus* in respiratory cultures is neither sensitive nor specific in the diagnosis of most fungal respiratory infections and is not an integral part of the diagnostic criteria for *Aspergillus*-related lung diseases.⁸ Under these circumstances, in a patient who has no underlying lung disease and no immunocompromised state, we recommend obser-

Because *Aspergillus* is ubiquitous, many patients will have false-positive findings on respiratory culture

doi:10.3949/ccjm.88a.20188

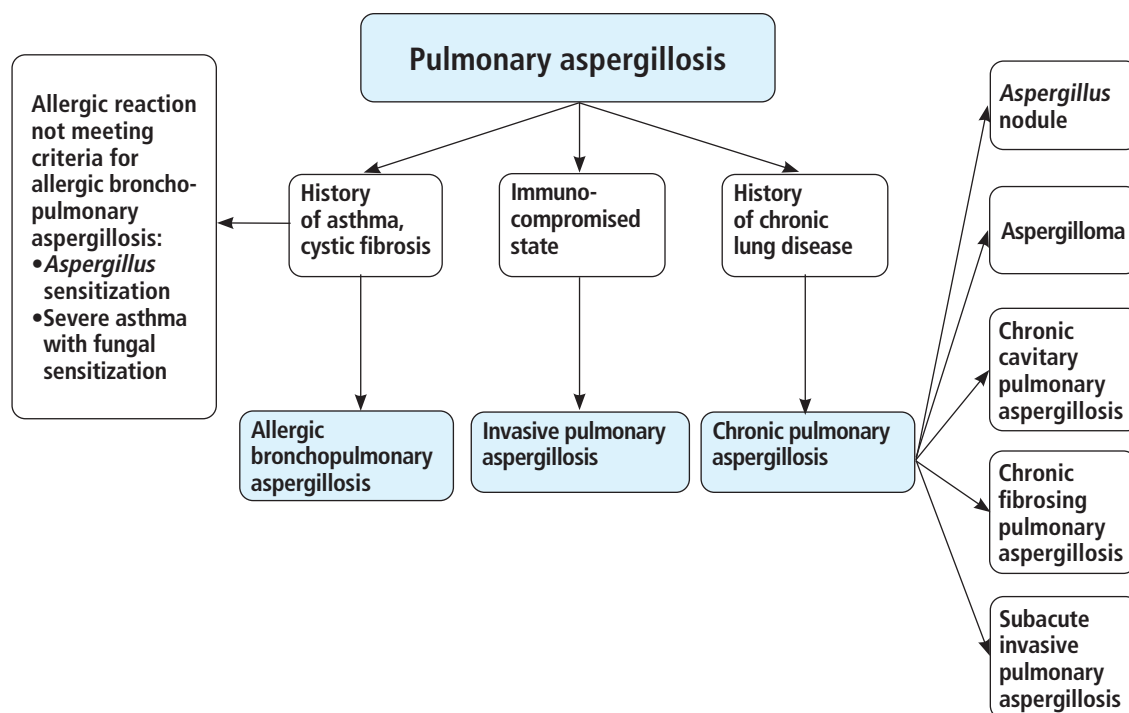

Figure 1. Pulmonary aspergillosis types, based on the patient's medical history.

vation and no further diagnostic or therapeutic intervention.

On the other hand, in a patient with respiratory symptoms, critical illness, underlying chronic lung disease, or an immunocompromising condition, detection of *Aspergillus* in respiratory culture may indicate underlying *Aspergillus* lung disease.³ In these situations, we recommend additional workup, and if the *Aspergillus* is proven to be the causative agent, then appropriate treatment should be started.

THE HISTORY AND PHYSICAL

It is imperative to assess the patient's history to quickly identify risk factors for pulmonary aspergillosis. We recommend first obtaining a thorough history and physical examination for all patients.

Key factors to consider include symptoms such as hemoptysis, chest pain, fever, and recent respiratory illness. Carefully assess for underlying chronic lung conditions including asthma, cystic fibrosis, chronic obstructive pulmonary disease, tuberculosis, lung surgery, radiation, pneumoconiosis, or sarcoidosis. In addition, a thorough evaluation should be done for conditions that may affect the immune system

including leukemia, hematopoietic stem cell or solid-organ transplant, immunosuppressive therapy, and chronic corticosteroid therapy.^{3,5-10} In immunocompromised patients who present with sepsis and demonstrate tachypnea, tachycardia, fever, hypotension, and hypoxia, IPA should be considered, and rapid identification and treatment of the causative agent are crucial, as the mortality rate is high.

LABORATORY TESTS AND IMAGING

In patients with clinical presentations suggestive of aspergillosis, we suggest pairing a basic laboratory assessment (ie, a complete blood cell count) with radiographic imaging. Initial laboratory findings may narrow the differential diagnosis by identifying eosinophilia, which suggests ABPA, or severe neutropenia, which suggests IPA.

For imaging, we recommend high-resolution computed tomography (CT) of the chest rather than chest radiography to evaluate for *Aspergillus*-related lung disease, as it has superior ability to identify nodules, consolidation, cavitary lesions, and bronchiectasis. The finding of a cavitary lesion with or without intra-

Invasive pulmonary aspergillosis is a severe, life-threatening, and often systemic disease process

cavitary radiopacity suggests chronic aspergillosis, whereas the “halo” sign or “air crescent” sign suggests IPA (Figure 2), and bronchiectasis is seen in patients with ABPA.¹¹ In evaluating chest CT findings, it is always useful to compare against previous imaging results and to consider other conditions that may coexist with positive *Aspergillus* in the respiratory sample.

Galactomannan and beta-D-glucan

In patients with risk factors and suspicious imaging findings, we recommend next testing for the serologic markers galactomannan and beta-D-glucan.

The specificity and sensitivity of these tests in the diagnosis of IPA depend on the host and cutoff value. When a cutoff assay index of 0.5 is used, the combined sensitivity for serum galactomannan has been calculated as 74% (95% confidence interval [CI] 64–82) and its sensitivity as 85% (95% CI 77–90). Serum beta-D-glucan had a sensitivity of 81% (95% CI 73–87) and specificity of 61% (95% CI 46–75).¹⁰

The detection of galactomannan in bronchoalveolar lavage fluid is more sensitive and specific in the diagnosis of IPA, with a combined sensitivity of 79% (95% CI 65–88) and specificity of 84% (95% CI 74–91). The procedure is relatively safe and should be considered in patients who have risk factors or have significant radiologic findings that suggest *Aspergillus* lung disease.

If the clinical or radiologic picture suggests ABPA, measuring serum total and *Aspergillus*-specific immunoglobulin E levels is needed to confirm the diagnosis.

Biopsy is the gold standard but rarely needed

The gold standard for diagnosis of most cases of *Aspergillus*-related lung disease is surgical biopsy and histopathologic confirmation. Unfortunately, biopsy often cannot be done owing to concomitant pulmonary comorbidities, severe immunocompromise, or critical illness with respiratory failure. Innovations in bronchoscopic procedures for microbiologic and pathologic samples, coupled with advances in radiology and *Aspergillus* biomarkers, have significantly reduced the need for surgical lung biopsy in these patients.

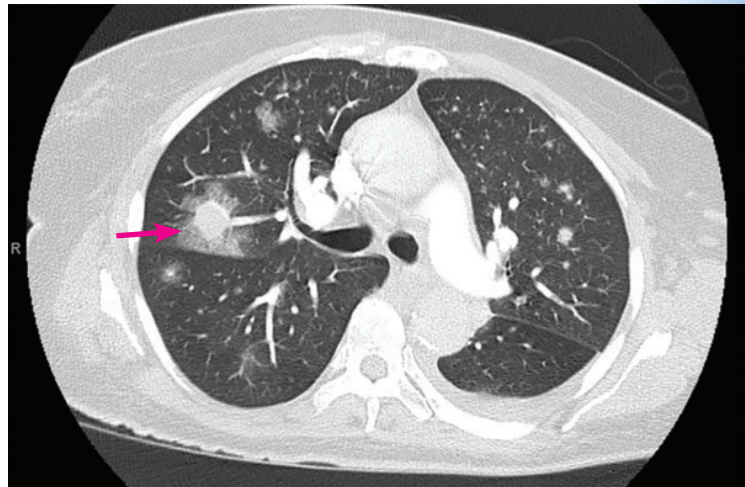

Figure 2. Computed tomography shows multiple pulmonary nodules, some surrounded by ground-glass changes consistent with the “halo” sign (arrow) in a patient with invasive pulmonary aspergillosis.

MANAGEMENT

Management depends on the *Aspergillus*-related diagnosis and the patient’s clinical status. When considering conditions such as ABPA or chronic aspergillosis, we suggest waiting until the diagnosis is confirmed before initiating treatment.

However, IPA is more rapidly progressive and has a high mortality rate. Therefore, if clinical suspicion is high, therapy should not be delayed for the establishment of the diagnosis of proven or probable disease. In these situations, we suggest starting empiric therapy with a triazole agent while waiting for the results of cultures and biomarkers.

ALWAYS CONSIDER THE CLINICAL PICTURE

Due to the ubiquity of *Aspergillus*, many patients have false-positive findings on respiratory culture and require no additional workup or treatment. However, *Aspergillus*-positive respiratory cultures may be an indication of underlying serious *Aspergillus* lung disease. A thorough history to detect symptoms, underlying chronic lung disease, or immunocompromising state, followed by targeted laboratory tests and radiologic evaluation, is adequate to ascertain the significance of this finding in most patients. ■

DISCLOSURES

The authors report no relevant financial relationships which, in the context of their contributions, could be perceived as a potential conflict of interest.

REFERENCES

1. Hsopenthal DR, Kwon-Chung KJ, Bennett JE. Concentrations of airborne *Aspergillus* compared to the incidence of invasive aspergillosis: lack of correlation. *Med Mycol* 1998; 36(3):165–168. PMID:9776829
2. El-Baba F, Gao Y, Soubani AO. Pulmonary aspergillosis: what the generalist needs to know. *Am J Med* 2020; 133(6):668–674. doi:10.1016/j.amjmed.2020.02.025
3. Manuel RJ, Kibbler CC. The epidemiology and prevention of invasive aspergillosis. *J Hosp Infect* 1998; 39(2):95–109. doi:10.1016/s0195-6701(98)90323-1
4. Smith NL, Denning DW. Underlying conditions in chronic pulmonary aspergillosis including simple aspergilloma. *Eur Respir J* 2011; 37(4):865–872. doi:10.1183/09031936.00054810
5. Benedict K, Jackson BR, Chiller T, Beer KD. Estimation of direct healthcare costs of fungal diseases in the United States. *Clin Infect Dis* 2019; 68(11):1791–1797. doi:10.1093/cid/ciy776
6. Soubani AO, Khanchandani G, Ahmed HP. Clinical significance of lower respiratory tract *Aspergillus* culture in elderly hospitalized patients. *Eur J Clin Microbiol Infect Dis* 2004; 23(6):491–494. doi:10.1007/s10096-004-1137-1
7. Treger TR, Visscher DW, Bartlett MS, Smith JW. Diagnosis of pulmonary infection caused by *Aspergillus*: usefulness of respiratory cultures. *J Infect Dis* 1985; 152(3):572–576. doi:10.1093/infdis/152.3.572
8. Fayemiwo S, Moore CB, Foden P, Denning DW, Richardson MD. Comparative performance of *Aspergillus* galactomannan ELISA and PCR in sputum from patients with ABPA and CPA. *J Microbiol Methods* 2017; 140:32–39. doi:10.1016/j.mimet.2017.06.016
9. Haydour Q, Hage CA, Carmona EM, et al. Diagnosis of fungal infections: a systematic review and meta-analysis supporting American Thoracic Society Practice guideline. *Ann Am Thorac Soc* 2019; 16(9):1179–1188. doi:10.1513/AnnalsATS.201811-766OC
10. Hage CA, Carmona EM, Epelbaum O, et al. Microbiological laboratory testing in the diagnosis of fungal infections in pulmonary and critical care practice. An official American Thoracic Society Clinical Practice guideline. *Am J Respir Crit Care Med* 2019; 200(5):535–550. doi:10.1164/rccm.201906-1185ST
11. Prasad A, Agarwal K, Deepak D, Atwal SS. Pulmonary aspergillosis: what CT can offer before it is too late! *J Clin Diagn Res* 2016; 10(4):TE01–TE5. doi:10.7860/JCDR/2016/17141.7684

Address: Ayman O. Soubani, MD, Critical Care Service, Karmanos Cancer Center, 3990 John R Street, 3 Hudson, Detroit, MI 48201; asoubani@med.wayne.edu