

THE CLINICAL PICTURE

Yudai Yano, MD

Emergency and Critical Care Center,
Kurashiki Central Hospital,
Okayama, Japan

Akira Kuriyama, MD, MPH

Emergency and Critical Care Center,
Kurashiki Central Hospital,
Okayama, Japan

5-Fluorouracil–induced encephalopathy



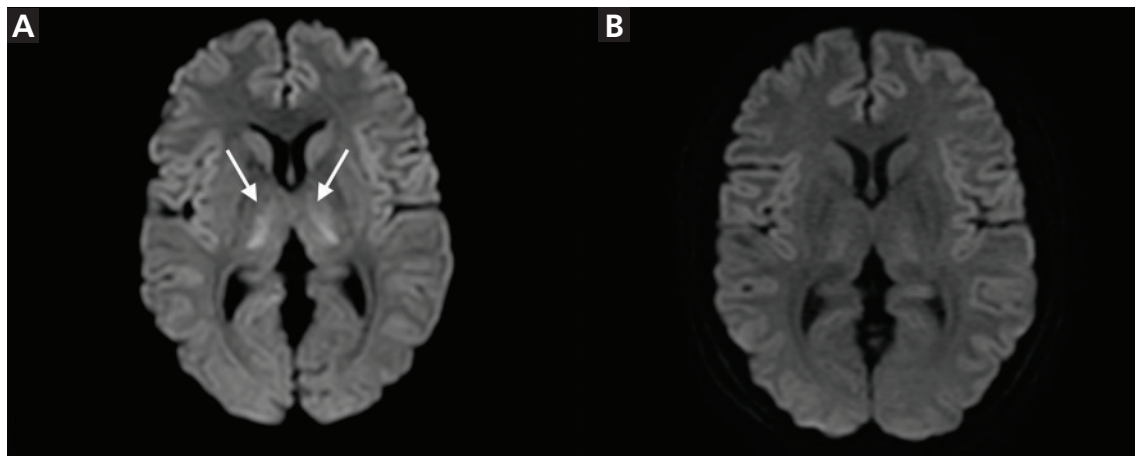

A woman on chemotherapy for rectal cancer presents with mental status changes

Figure 1. (A) Symmetrical, bilateral, high-intensity areas in the insular cortex, cingulate gyrus, and thalamus (arrows) on diffusion-weighted brain magnetic resonance imaging. (B) The high-intensity area in the thalamus disappeared and those in the insular cortex and cingulate gyrus decreased on hospital day 2.

A 40-YEAR-OLD WOMAN presented with altered mental status, having been found by her family after she had been in the bathroom for more than 7 hours. She was on chemotherapy with mFOLFOX6 for metastatic rectal cancer. Her regimen consisted of 5-fluorouracil (5-FU) in a 400-mg/m² bolus and 2,400 mg/m² by continuous infusion for 3 days, levofolinate 200 mg/m², and oxaliplatin 85 mg/m². She was currently on her 10th course and had been experiencing general malaise and appetite loss. At the onset of her current symptoms, her cumulative dose of 5-FU was 40.2 g. She had no known metastasis to the liver, nor did she have a history of liver disease.

Her Glasgow Coma Scale score on arrival was 10 on a scale of 15, with the following elements:

- Eye opening 3 of 4 (opens eyes to sound)
- Verbal response 1 of 5 (no response)
- Motor response 6 of 6 (obeys commands).

Her eyes were deviated upward. She had urinary incontinence.

On arterial blood gas analysis, oxygen and carbon dioxide levels were normal; lactate was elevated (4.1 mmol/L) without acidemia (pH 7.445, bicarbonate 24.8 mmol/L).

Results of a complete metabolic panel revealed elevated serum ammonia (109 µg/dL) and blood urea nitrogen (23 mg/dL) levels, and normal levels of electrolytes, glucose, hepatobiliary markers, serum creatinine, and serum thiamine (27 ng/mL). A urine drug screening test was negative.

Electroencephalography showed diffuse slow and triphasic waves without epileptiform patterns.

Diffusion-weighted brain magnetic reso-

doi:10.3949/ccjm.87a.19126

nance imaging (MRI) showed symmetrical, bilateral high-intensity areas in the insular cortex, cingulate gyrus, and thalamus (**Figure 1a**).

5-FU was discontinued. Her mental status recovered, and MRI findings normalized by hospital day 2 (**Figure 1b**). Her symptoms were diagnosed as 5-FU-induced encephalopathy, and she was discharged on day 5. Her chemotherapy regimen was changed, and no mental status changes recurred.

■ 5-FU-INDUCED ENCEPHALOPATHY

5-FU is one of the most widely used anticancer drugs. It can induce encephalopathy that presents with altered mental status or seizures, although this effect is rare, with an incidence of 0.6%.¹ The encephalopathy can present as hyperammonemic encephalopathy, leukoencephalopathy, or Wernicke encephalopathy. Risk factors include azotemia, dehydration, and bacterial infection.²

Main mechanisms

Krebs cycle suppression, caused by fluoroacetate, a 5-FU catabolite, inhibits the adenosine triphosphate-dependent urea cycle, leading to hyperammonemia.³ This mechanism also produces lactic acid, causing hyperlactatemia.

Dihydropyrimidine dehydrogenase (DPD) deficiency. DPD is an enzyme involved in 5-FU catabolism. DPD deficiency leads to 5-FU accumulation, with neurotoxic effects such as demyelination.⁴ 5-FU also increases cellular thiamine metabolism, thereby causing Wernicke encephalopathy.⁵

Although the DPD level was not measured

in this case, the mechanism likely involved Krebs cycle suppression rather than DPD deficiency because serum ammonium and lactate levels were elevated.

Diagnosis and prognosis

The diagnostic criteria for 5-FU-induced encephalopathy include development of encephalopathy during or shortly after 5-FU administration, along with exclusion of other metabolic, somatic, and drug-related causes.⁶ The differential diagnosis includes stroke, nonconvulsive status epilepticus, other encephalopathy (eg, uremic, hepatic, drug-induced), infection, and psychogenic disorders. However, the history of recent 5-FU administration is crucial.

This disorder has a diverse MRI presentation. In the leukoencephalopathy type, the lesions are found in the deep white matter and corpus callosum.¹ The gray matter, including the bilateral basal ganglia, thalamus, and parasagittal frontal cortices can occasionally be involved, as in our patient.⁷ Regardless of the presentation, abnormal MRI findings improve after 5-FU is stopped.^{1,7} Bilateral, symmetrical lesions in the insular cortex and cingulate gyrus, as in our patient, are characteristics of hyperammonemic encephalopathy.⁸

Discontinuing 5-FU and providing supportive therapy usually lead to rapid symptom resolution,⁸ although fatal outcomes have been reported.⁹ Uridine triacetate, the antidote for 5-FU, has been proposed as a treatment for severe 5-FU toxicity and should be considered for severe cases.¹⁰ ■

Acknowledgment: The authors would like to sincerely thank Ms. Ryoko Yoshida for editing the figure.

■ REFERENCES

1. Lucato LT, McKinney AM, Short J, Teksam M, Truwit CL. Reversible findings of restricted diffusion in 5-fluorouracil neurotoxicity. *Australas Radiol* 2006; 50(4):364–368. doi:10.1111/j.1440-1673.2006.01602.x
2. Liaw CC, Wang HM, Wang CH, et al. Risk of transient hyperammonemic encephalopathy in cancer patients who received continuous infusion of 5-fluorouracil with the complication of dehydration and infection. *Anticancer Drugs* 1999; 10(3):275–281. doi:10.1097/00001813-199903000-00004
3. Koenig H, Patel A. Biochemical basis for fluorouracil neurotoxicity. The role of Krebs cycle inhibition by fluoroacetate. *Arch Neurol* 1970; 23(2):155–160. doi:10.1001/archneur.1970.00480260061008
4. Diasio RB, Beavers TL, Carpenter JT. Familial deficiency of dihydropyrimidine dehydrogenase. Biochemical basis for familial pyrimidinemia and severe 5-fluorouracil-induced toxicity. *J Clin Invest* 1988; 81(1):47–51. doi:10.1172/JCI113308
5. Heier MS, Dornish JM. Effect of the fluoropyrimidines 5-fluorouracil and doxifluridine on cellular uptake of thiamin. *Anticancer Res* 1989; 9(4):1073–1077. PMID:2530931
6. Yeh KH, Cheng AL. High-dose 5-fluorouracil infusional therapy is associated with hyperammonemia, lactic acidosis and encephalopathy. *Br J Cancer* 1997; 75(3):464–465. doi:10.1038/bjc.1997.79
7. Lee WW, Kim JS, Son KR, Kwon HM. Atypical diffusion-restricted lesion in 5-fluorouracil encephalopathy. *AJNR Am J Neuroradiol* 2012; 33(7):E102–E103. doi:10.3174/ajnr.A2781
8. Mitani S, Kadowaki S, Komori A, et al. Acute hyperammonemic encephalopathy after fluoropyrimidine-based chemotherapy: a case series and review of the literature. *Medicine (Baltimore)* 2017; 96(22):e6874. doi:10.1097/MD.0000000000006874
9. Lukaszek J, Nufer M, Maurer D, et al. Cardiotoxicity and neurotoxicity of high-dose continuous fluorouracil as a result of degradation compounds in the drug vials. *J Clin Oncol* 2004; 22(24):5022–5025. doi:10.1200/JCO.2004.04.272
10. Ma WW, Saif MW, El-Rayes BF, et al. Emergency use of uridine triacetate for the prevention and treatment of life-threatening 5-fluorouracil and capecitabine toxicity. *Cancer* 2017; 123(2):345–356. doi:10.1002/cncr.30321

Address: Akira Kuriyama, MD, MPH, Emergency and Critical Care Center, Kurashiki Central Hospital, 1-1-1 Miwa Kurashiki, Okayama 710-8602 Japan; ak13568@kchnet.or.jp