

THE CLINICAL PICTURE

RISHI RAJ, MD

Chief Resident, Department of
Internal Medicine, Monmouth
Medical Center, Long Branch, NJ

NASREEN SHAIKH, MD

Monmouth Medical Center,
Long Branch, NJ

LEON O'NEILL IV, MD

Monmouth Medical Center,
Long Branch, NJ

Wolff-Parkinson-White pattern unmasked by severe musculoskeletal pain

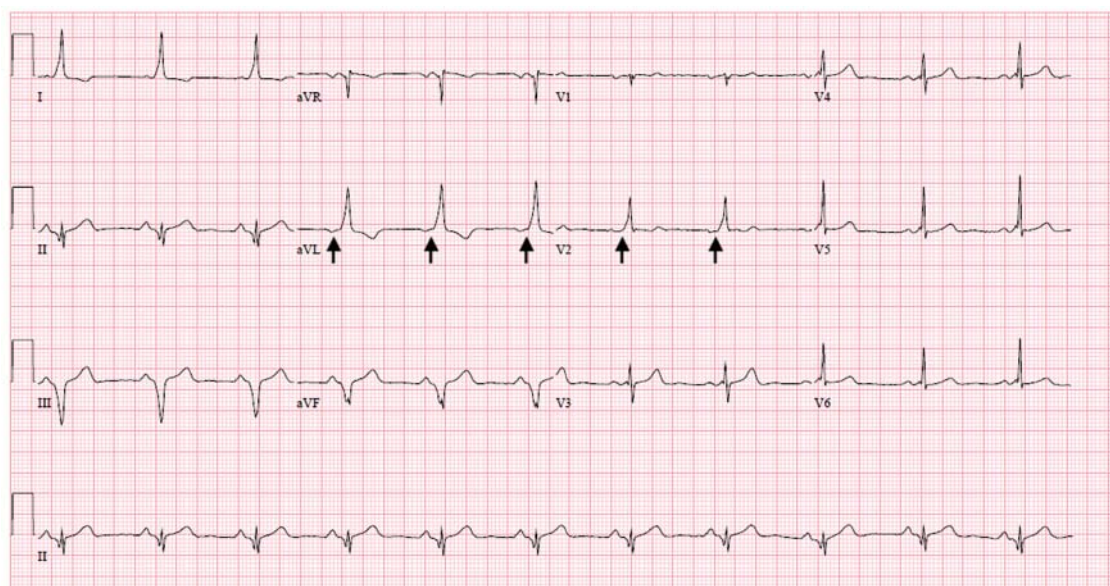

Figure 1. Electrocardiogram showing normal sinus rhythm with delta waves, most pronounced in lead V₂ (arrows).

A construction worker presents with flank pain and delta and Q waves on ECG

A 55-YEAR-OLD man with no significant medical history presented to the emergency department with left-sided flank pain that had begun 3 days earlier. He described the pain as continuous, sharp, and aggravated by movement. He worked in construction, and before the pain started he had moved 8 sheets of dry-wall and lifted 5-gallon buckets of spackling compound. He denied any associated chest pain, palpitations, dyspnea, cough, or lightheadedness. His family history included sudden cardiac death in 2 second-degree relatives.

On arrival in the emergency department, his vital signs were normal, as were the rest of

the findings on physical examination except for reproducible point tenderness below the left scapula.

Laboratory workup revealed normal blood cell counts, liver enzymes, and kidney function. His initial troponin test was negative.

A routine electrocardiogram (Figure 1) showed normal sinus rhythm with a rate of 65 beats per minute, delta waves (most pronounced in V₂), and Q waves in leads II, III, and aVF: the Wolff-Parkinson-White (WPW) pattern. Three subsequent electrocardiograms showed consistent findings.

He was admitted to the hospital and was conservatively treated with nonsteroidal anti-inflammatory drugs for his musculoskeletal back

doi:10.3949/ccjm.85a.17131

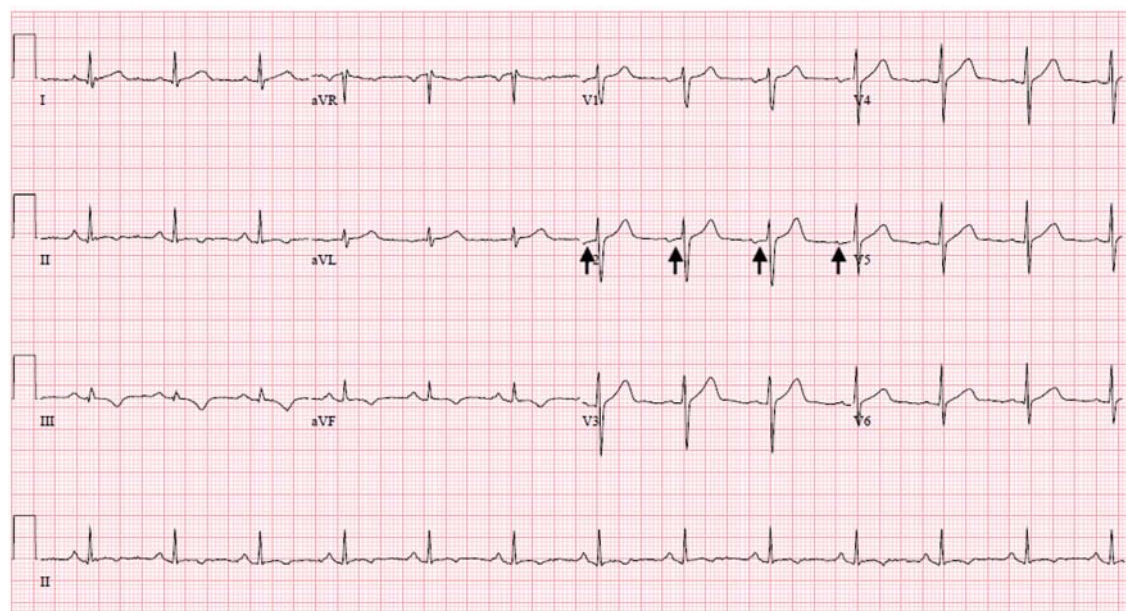

Figure 2. Electrocardiography 24 hours after presentation and after the patient's musculoskeletal pain had been brought under control showed resolution of the delta waves (arrows) and normal PR intervals.

pain. A follow-up electrocardiogram 24 hours later no longer showed delta waves (**Figure 2**). Echocardiography showed a normal ejection fraction with no valvular disease. An exercise stress test was negative for reversible ischemia.

The patient was referred to an electrophysiologist for further evaluation, but he returned to his home country (Haiti) after discharge and was lost to follow-up.

■ WOLFF-PARKINSON-WHITE PATTERN VS SYNDROME

WPW *syndrome* is a disorder of the conduction system leading to preexcitation of the ventricles by an accessory pathway between the atria and ventricles. It is characterized by preexcitation manifested on electrocardiography and by symptomatic arrhythmias.

In contrast, the WPW *pattern* is defined only by preexcitation findings on electrocardiography without symptomatic arrhythmias. Patients with WPW syndrome can present with palpitation, dizziness, and syncope resulting from underlying arrhythmia.¹ This is not seen in patients with the WPW pattern.

A short PR interval with or without delta waves can also be seen in the absence of an accessory pathway, eg, in hypoplastic left

heart syndrome, atrioventricular canal defect, and Ebstein anomaly. These conditions are termed pseudopreexcitation syndrome.²

Our patient presented with severe musculoskeletal pain that precipitated the electrocardiographic changes of the WPW pattern and resolved with adequate pain control. The WPW pattern can be unmasked under different scenarios, including anesthesia, sympathomimetic drugs, and postoperatively.³⁻⁵

Catecholamine challenge has been used to unmask high-risk features in WPW syndrome.³ Our patient may have had a transient spike in catecholamine levels because of severe musculoskeletal pain, leading to unmasking of accessory pathways and resulting in the WPW pattern on electrocardiography.

Most patients with the WPW pattern experience no symptoms, but a small percentage develop arrhythmias.

In rare cases, sudden cardiac death can be the presenting feature of WPW syndrome. The estimated risk of sudden cardiac death in patients with the WPW pattern is 1.25 per 1,000 person-years; ventricular fibrillation is the underlying mechanism.⁶ As our patient had a family history of sudden cardiac death, he was considered at high risk and was therefore referred to an electrophysiologist.

In rare cases, sudden cardiac death can be the presenting feature of WPW syndrome

REFERENCES

1. **Munger TM, Packer DL, Hammill SC, et al.** A population study of the natural history of Wolff-Parkinson-White syndrome in Olmsted County, Minnesota, 1953–1989. *Circulation* 1993; 87(3):866–873. pmid:8443907
2. **Carlson AM, Turek JW, Law IH, Von Bergen NH.** Pseudo-preexcitation is prevalent among patients with repaired complex congenital heart disease. *Pediatr Cardiol*.2015; 36(1):8–13. doi:10.1007/s00246-014-0955-x
3. **Aleong RG, Singh SM, Levinson JR, Milan DJ.** Catecholamine challenge unmasking high-risk features in the Wolff-Parkinson-White syndrome. *Europace* 2009; 11(10):1396–1398. doi:10.1093/europace/eup211
4. **Sahu S, Karna ST, Karna A, Lata I, Kapoor D.** Anaesthetic management of Wolff-Parkinson-White syndrome for hysterectomy. *Indian J Anaesth* 2011; 55(4):378–380. doi:10.4103/0019-5049.84866
5. **Tseng ZH, Yadav AV, Scheinman MM.** Catecholamine dependent accessory pathway automaticity. *Pacing Clin Electrophysiol* 2004; 27(7):1005–1007. doi:10.1111/j.1540-8159.2004.00574.x
6. **Obeyesekere MN, Leong-Sit P, Massel D, et al.** Risk of arrhythmia and sudden death in patients with asymptomatic preexcitation: a meta-analysis. *Circulation* 2012; 125(19):2308–2315. doi:10.1161/CIRCULATIONAHA.111.055350

ADDRESS: Rishi Raj, MD, Department of Internal Medicine, Monmouth Medical Center, 300 2nd Avenue, Long Branch, NJ 07740; rishiraj91215@gmail.com