

THE CLINICAL PICTURE

HIROMICHI HARA, MD, PhD

Division of Respiratory Diseases, Department of Internal Medicine, Jikei University School of Medicine, Minatoku, Tokyo, Japan

HIROFUMI UTSUMI, MD, PhD

Division of Respiratory Diseases, Department of Internal Medicine, Jikei University School of Medicine, Minatoku, Tokyo, Japan

HIROSHI WAKUI, MD, PhD

Division of Respiratory Diseases, Department of Internal Medicine, Jikei University School of Medicine, Minatoku, Tokyo, Japan

HARUHIKO YANAGISAWA, MD, PhD

Division of Respiratory Diseases, Department of Internal Medicine, Jikei University School of Medicine, Minatoku, Tokyo, Japan

MITSUO HASHIMOTO, MD, PhD

Division of Respiratory Diseases, Department of Internal Medicine, Jikei University School of Medicine, Minatoku, Tokyo, Japan

KAZUYOSHI KUWANO, MD, PhD

Division of Respiratory Diseases, Department of Internal Medicine, Jikei University School of Medicine, Minatoku, Tokyo, Japan

Drug reaction or metastatic lung cancer?

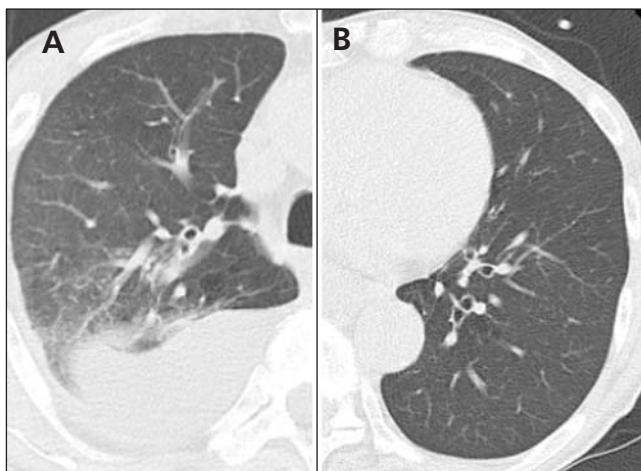

Figure 1. Computed tomography at the time of presentation showed infiltrates and pleural effusion in the upper lobe of the right lung (A). The left lung appeared normal (B).

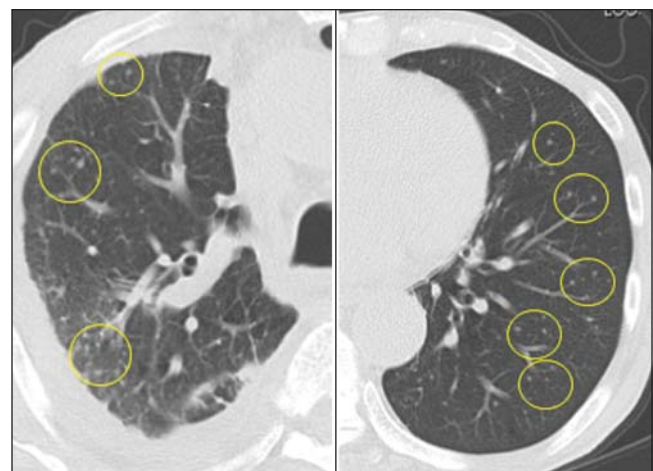

Figure 2. Computed tomography after 3 months of tuberculosis treatment showed randomly distributed nodules in both lungs that resembled metastatic lung cancer.

A 76-YEAR-OLD MAN WITH ulcerative colitis presented with a 1-week history of low-grade fever and progressive dyspnea. He was taking infliximab for the ulcerative colitis. He was known to be negative for human immunodeficiency virus.

Computed tomography (CT) of the chest revealed infiltrates in the upper lobe of the right lung and right pleural effusion (**Figure 1**). A sputum smear was positive for acid-fast bacilli, and *Mycobacterium tuberculosis* was isolated from both sputum and the pleural effusion. He was diagnosed with pulmonary tuberculosis and pleuritis. Infliximab treatment was discontinued and induction chemotherapy for tuberculosis was started.

After 2 months of combination therapy with isoniazid, rifampicin, ethambutol, and

pyrazinamide, maintenance therapy with isoniazid and rifampicin was started. However, after 1 month on maintenance therapy (ie, a total of 3 months of therapy), the patient still had low-grade fever, and repeat chest CT showed randomly distributed nodules mimicking metastatic lung cancer throughout both lungs (**Figure 2**).

Since the *M tuberculosis* cultured from his lung proved to be sensitive to the antituberculosis drugs, we suspected that the nodules were a paradoxical reaction to the drug therapy, and thus we continued the treatment because of the continued low-grade fever. After 9 months of therapy, the fever had resolved and the nodules had disappeared, confirming our suspicion of a paradoxical reaction. The number of lymphocytes gradually increased during drug therapy.

Paradoxical reaction during tuberculosis

doi:10.3949/ccjm.84a.17005

treatment is defined as a worsening of pre-existing lesions or as the emergence of new lesions during appropriate therapy.^{1,2} The diagnosis is sometimes difficult, since new lesions can resemble other lung diseases. However, a

paradoxical reaction involving randomly distributed nodules is rare and radiographically resembles metastatic lung cancer. Clinicians should be aware of this type of reaction in patients on tuberculosis therapy. ■

REFERENCES

1. Cheng SL, Wang HC, Yang PC. Paradoxical response during anti-tuberculosis treatment in HIV-negative patients with pulmonary tuberculosis. *Int J Tuberc Lung Dis* 2007; 11:1290–1295.
2. Narita M, Ashkin D, Hollender ES, Pitchenik AE. Paradoxical worsening of tuberculosis following antiretroviral

therapy in patients with AIDS. *Am J Respir Crit Care Med* 1998; 158:157–161.

ADDRESS: Hiromichi Hara, MD, PhD, Division of Respiratory Diseases, Department of Internal Medicine, Jikei University School of Medicine, 3-19-18 Nishishimbashi, Minatoku, Tokyo, Japan; hirohara@jikei.ac.jp