

Advanced-stage calciphylaxis: Think before you punch



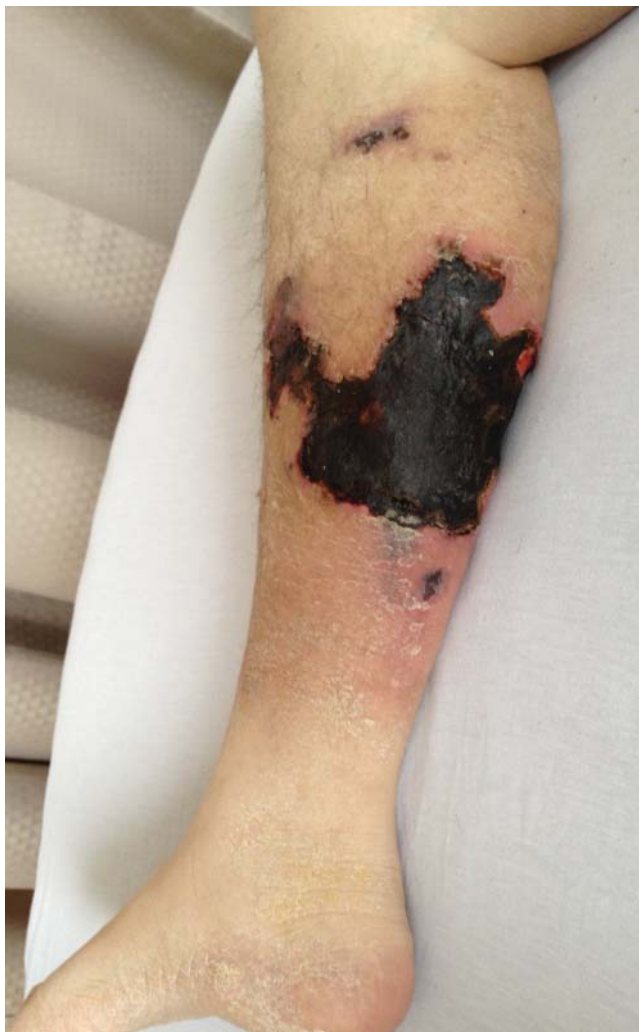

FIGURE 1. The patient presented with extensive necrotic, leathery, violaceous lesions on both calves that resembled eschar. Also noted were adjacent discrete focal violaceous lesions in evolution.

A 53-YEAR-OLD WOMAN PRESENTED with extensive, nonulcerated, painful plaques on both calves. She had long-standing diabetes mellitus and had recently started hemodialysis. She had no fever or trauma and did not appear to be in shock.

On physical examination, she had extensive, well-demarcated, nonulcerated, indurated dark eschar over the right calf (**Figure 1**). Her left calf had similar lesions that appeared as focal, discrete, nonulcerated, violaceous plaques, with associated tenderness. No significant erythema, edema, drainage, or fluctuance was noted.

A broad-spectrum antibiotic was started empirically but was discontinued when routine blood testing and magnetic resonance imaging showed no evidence of infection. Histologic study of a full-thickness skin biopsy specimen (**Figure 2**) showed tissue necrosis, ulceration, and concentric calcification of small and medium-sized blood vessels, many with luminal thrombi, all of which together were diagnostic for calciphylaxis.

Treatment was started with cinacalcet, low-calcium dialysis baths, phosphate binders, and sodium thiosulfate. However, within a few days of the biopsy procedure, an infection developed at the biopsy site, and the patient developed sepsis and septic shock. She received broad-spectrum antibiotics and underwent extensive debridement with wound care. After a protracted hospital course, the infection resolved.

■ CALCIPHYLAXIS RISK FACTORS

Calciphylaxis, also referred to as calcific uremic arteriolopathy, is a rare and often fatal condition in patients with end-stage renal disease who are on hemodialysis (1% to 4% of dialysis patients).¹⁻³ It is also seen in patients who have undergone renal transplant and in patients with chronic kidney disease who have a chronic inflammatory disease or who have been exposed to corticosteroids or warfarin. However, it can also occur

in patients without chronic kidney disease or end-stage renal disease.

The term “calcific uremic arteriopathy” is a misnomer, as this condition can occur in patients with normal renal function (nonuremic calciphylaxis). Also, despite what the term calciphylaxis implies, there is no systemic anaphylaxis.^{3–5}

Documented risk factors include obesity; female sex; use of warfarin, corticosteroids, or vitamin D analogues; low serum albumin; hypercoagulable states; hyperparathyroidism; alcoholic liver disease; elevated calcium-phosphorus product; inflammation; connective tissue disease; and cancer.^{4–6}

■ DIAGNOSTIC CLUES

There are no strict guidelines for the diagnosis of calciphylaxis, and the exact pathophysiology of calciphylaxis is not understood.^{1–4}

Ulceration is considered the clinical hallmark, but there are increasing reports of patients presenting with nonulcerated plaques, as in our patient. The literature suggests a mortality rate of 33% at 6 months in these patients, but ulceration increases the risk of death to over 80%, and sepsis is the leading cause of death.^{7,8}

Histologic features identified on full-thickness biopsy specimens are intravascular deposition of calcium in the media of the blood vessels, as well as fibrin thrombi formation, intimal proliferation, tissue necrosis, and resultant ischemia. However, as in our patient and as discussed below, the biopsy procedure can induce or exacerbate ulceration, increasing the risk of sepsis, and is thus controversial.⁷

In the early stages, lesions of calciphylaxis are focal and appear as erythema or livedo reticularis with or without subcutaneous plaques or ulcers. As the disease progresses, the ischemic changes coalesce to form denser violaceous, painful, plaquelike subcutaneous nodules with eschar. In the advanced stages, the eschar or ulceration involves an extensive area.

Diagnosis in the early stages is challenging because of the focal nature of involvement. The differential diagnosis includes potentially fatal conditions such as systemic vasculitis, nephrogenic systemic fibrosis, pyoderma gangrenosum, gangrene from peripheral arterial disease, cholesterol embolization, warfarin-induced necrosis, purpura fulminans, and oxalate vasculopathy.⁷

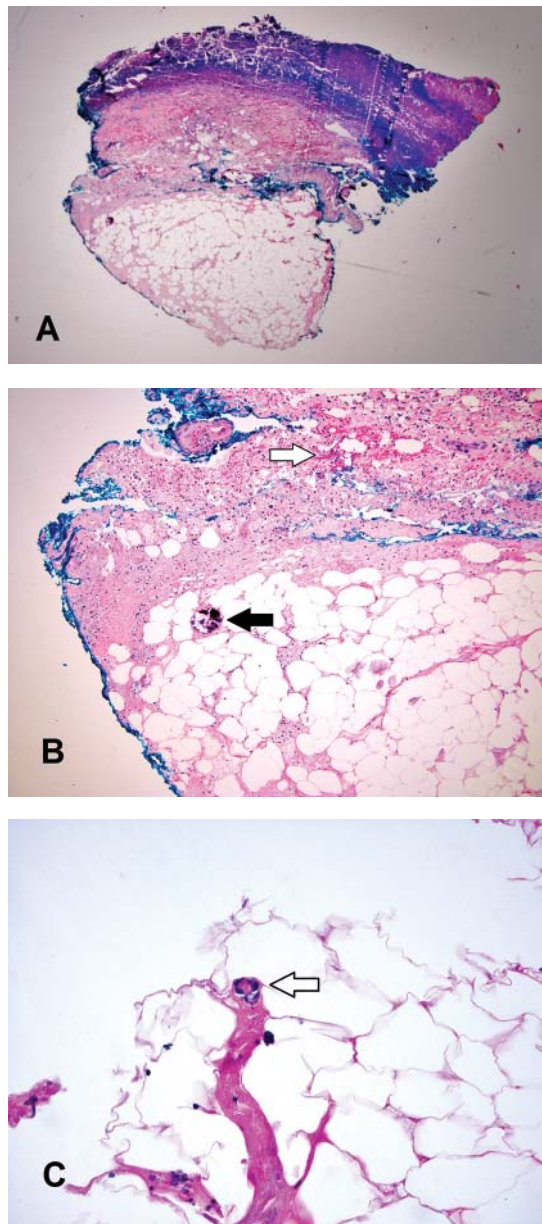

FIGURE 2. (A) Histologic study of the full-thickness biopsy specimen under low magnification showed ulceration and necrosis of the skin and subcutis (hematoxylin and eosin, $\times 4$). (B) Medium magnification showed concentric calcification of a small blood vessel in the subcutis (black arrow) and adjacent ischemic necrosis of the subcutis (white arrow) (hematoxylin and eosin, $\times 10$). (C) High magnification showed concentric deposits of calcium in a small blood vessel in the subcutis, with luminal thrombus (white arrow). Involvement of blood vessels of this caliber is most specific for calciphylaxis (hematoxylin and eosin, $\times 20$).

Biopsy can cause or worsen ulceration at the incision site, increasing the risk of infection and sepsis

In the advanced stages, the diagnosis of calciphylaxis is clinically more evident, and the differential diagnosis usually narrows. Well-demarcated, necrotic, indurated lesions that are bilateral in a patient with end-stage renal disease without shock makes the diagnosis very likely.

The dangers of biopsy

As seen in our patient, biopsy for histologic confirmation of calciphylaxis can increase the risk of infection and sepsis.⁷ Also, the efficacy and clinical utility are uncertain because the quantity or depth of tissue obtained may not be enough for diagnosis. Deep incisional cutaneous biopsy is needed rather than punch biopsy to provide ample subcutaneous tissue for histologic study.³

Further, the biopsy procedure induces ulceration in the region of the incision, increasing the risk of infection and poor healing and escalating the risk of sepsis and death.⁷⁻⁹ Since extensive necrosis predisposes to a negative biopsy, a high clinical suspicion should drive early treatment of calciphylaxis.¹⁰ Noninvasive imaging studies such as plain radiography and bone scintigraphy can aid the diagnosis by detecting moderate to severe soft-tissue vascular calcification in these areas.⁷⁻¹¹

DEBRIDEMENT IS CONTROVERSIAL

Conservative measures are the mainstay of care and include dietary alterations, noncalcium and nonaluminum phosphate binders, and low-calcium bath dialysis. There is mounting

evidence for the use of calcimimetics and sodium thiosulfate.^{7,12-14}

The role of wound debridement is controversial, as concomitant poor peripheral vascular perfusion can delay wound healing and, if ulceration ensues, there is a dramatic escalation of mortality risk. The decision for wound debridement is determined case by case, based on an assessment of the comorbidities, vascular perfusion, and status of the eschar.

Extensive wound debridement should be considered immediately after biopsy or with any signs of ulceration or infection—this in addition to meticulous wound care, which will promote healing and prevent serious complications secondary to infection.¹⁵

A TEAM APPROACH IMPROVES OUTCOMES

A multidisciplinary approach involving surgeons, nephrologists, dermatologists, dermatopathologists, wound or burn care team, nutrition team, pain management team, and infectious disease team is important to improve outcomes.⁷

Management mainly involves controlling pain; avoiding local trauma; treating and preventing infection; stopping causative agents such as warfarin and corticosteroids; intensive hemodialysis with an increase in both frequency and duration; intravenous sodium thiosulfate; non-calcium-phosphorus binders and cinacalcet in patients with elevated parathyroid hormone; and hyperbaric oxygen.¹²⁻¹⁴ There are also reports of success with oral etidronate and intravenous pamidronate.^{16,17}

REFERENCES

- Spanakis EK, Sellmeyer DE. Nonuremic calciphylaxis precipitated by teriparatide [rhPTH(1-34)] therapy in the setting of chronic warfarin and glucocorticoid treatment. *Osteoporos Int* 2014; 25:1411-1414.
- Brandenburg VM, Cozzolino M, Ketteler M. Calciphylaxis: a still unmet challenge. *J Nephrol* 2011; 24:142-148.
- Wilmer WA, Magro CM. Calciphylaxis: emerging concepts in prevention, diagnosis, and treatment. *Semin Dial* 2002; 15:172-186.
- Rimtepathip P, Cohen D. A rare presentation of calciphylaxis in normal renal function. *Int J Case Rep Images* 2015; 6:366-369.
- Lonowski S, Martin S, Worswick S. Widespread calciphylaxis and normal renal function: no improvement with sodium thiosulfate. *Dermatol Online J* 2015; 21:13030/qt76845802.
- Zhou Q, Neubauer J, Kern JS, Grotz W, Walz G, Huber TB. Calciphylaxis. *Lancet* 2014; 383:1067.
- Nigwekar SU, Kroshinsky D, Nazarian RM, et al. Calciphylaxis: risk factors, diagnosis, and treatment. *Am J Kidney Dis* 2015; 66:133-146.
- Fine A, Zacharias J. Calciphylaxis is usually non-ulcerating: risk factors, outcome and therapy. *Kidney Int* 2002; 61:2210-2217.
- Hayashi M. Calciphylaxis: diagnosis and clinical features. *Clin Exp Nephrol* 2013; 17:498-503.
- Stavros K, Motiwala R, Zhou L, Sejdin F, Shin S. Calciphylaxis in a dialysis patient diagnosed by muscle biopsy. *J Clin Neuromuscul Dis* 2014; 15:108-111.
- Bonchak JG, Park KK, Vethanayagamony T, Sheikh MM, Winterfield LS. Calciphylaxis: a case series and the role of radiology in diagnosis. *Int J Dermatol* 2015. [Epub ahead of print]
- Ross EA. Evolution of treatment strategies for calciphylaxis. *Am J Nephrol* 2011; 34:460-467.
- Cicone JS, Petronis JB, Embert CD, Spector DA. Successful treatment of calciphylaxis with intravenous sodium thiosulfate. *Am J Kidney Dis* 2004; 43:1104-1108.
- Brandenburg VM, Kramann R, Specht P, Ketteler M. Calciphylaxis in CKD and beyond. *Nephrol Dial Transplant* 2012; 27:1314-1318.
- Martin R. Mysterious calciphylaxis: wounds with eschar—to debride or not to debride? *Ostomy Wound Manage* 2004; 50:64-66.
- Shiraishi N, Kitamura K, Miyoshi T, et al. Successful treatment of a patient with severe calcific uremic arteriopathy (calciphylaxis) by etidronate disodium. *Am J Kidney Dis* 2006; 48:151-154.
- Hanafusa T, Yamaguchi Y, Tani M, Umegaki N, Nishimura Y, Katayama I. Intractable wounds caused by calcific uremic arteriopathy treated with bisphosphonates. *J Am Acad Dermatol* 2007; 57:1021-1025.

ADDRESS: Arsha Sreedhar, MD, Department of Internal Medicine, Lehigh Valley Health Network, 6690 Hauser Road, Apt. J 207, Macungie, PA 18062; arshasreedhar@gmail.com