

THE CLINICAL PICTURE

HADI MIRFAZELIAN, MD

Department of Emergency Medicine,
Tehran University of Medical Sciences,
Tehran, Iran

AHMAD MOSALEI, MD

Department of Radiation Oncology,
Shiraz University of Medical Sciences,
Shiraz, Iran

SHAHRZAD NEGAHBAN, MD

Department of Pathology, Dr. Daneshbod
Laboratory, Shiraz, Iran

AZITA ALEDAVOOD, MD

Department of Pathology,
Dr. Daneshbod Laboratory,
Shiraz, Iran

YAHYA DANESHBOD, MD

Department of Pathology,
Dr. Daneshbod Laboratory,
Shiraz, Iran

A lump in the umbilicus



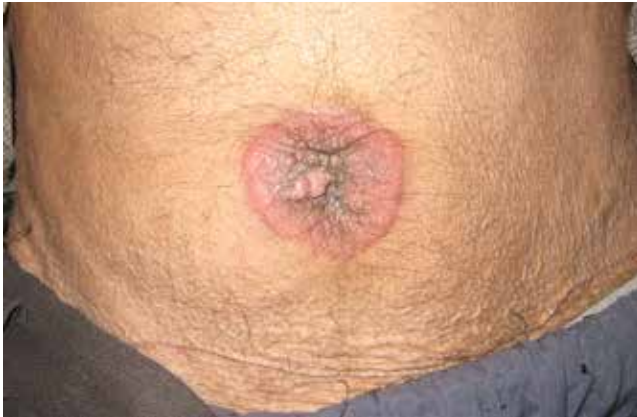

FIGURE 1. The nodule was small (15 mm by 6 mm) and was not painful. Such nodules usually have a mean diameter of 2 to 3 cm.

A 60-YEAR-OLD MAN presented to the emergency department with abdominal pain. The pain was dull and constant, with no radiation and no aggravating or relieving factors. He also reported decreased appetite, weight loss, and constipation over the past 3 months.

He had no history of significant medical problems and was not taking any medications. He had no fever and no evidence of gastrointestinal bleeding.

Physical examination showed mild tenderness around the umbilicus and a painless, small nodule (15 mm by 6 mm) protruding through the umbilicus with surrounding erythematous discoloration (FIGURE 1). A digital rectal examination was normal. Laboratory studies showed only mild normocytic anemia.

The patient underwent abdominal ultrasonography, which showed free fluid in the abdominopelvic cavity. This was followed by computed tomography of the abdominopelvic cavity, which revealed ascites and a small mass in the umbilicus. Punch biopsy of the umbilical lesion was performed, and histologic study indicated a diagnosis of adenocarcinoma.

Based on the biopsy results and the patient's history of gastrointestinal symptoms, colonoscopy was performed, which showed an exophytic tumor of the

transverse colon. The tumor was biopsied, and pathologic evaluation confirmed adenocarcinoma. A diagnosis of metastatic colon cancer was made. The patient received chemotherapy and underwent surgery to relieve the bowel obstruction.

SISTER MARY JOSEPH NODULE

A periumbilical nodule representing metastatic cancer, also known as Sister Mary Joseph nodule,¹ is typically associated with intra-abdominal malignancy. An estimated 1% to 3% of patients with abdominopelvic malignancy present with this nodule,² most often from gastrointestinal cancer but also from gynecologic malignancies. In about 15% to 30% of cases, no origin is identified.³

How these cancers spread to the umbilicus is not known. Proposed mechanisms include direct transperitoneal, lymphatic, or hematogenous spread, and even iatrogenic spread during laparotomy.^{4,5}

The differential diagnosis includes umbilical hernia, cutaneous endometriosis, lymphangioma, melanoma, pilonidal sinus, and pyogenic granuloma. It is usually described as a painful nodule with irregular margins and a mean diameter of 2 to 3 cm.² The condition is always a sign of metastatic cancer. Although it can be useful for diagnosing advanced disease, whether this would lead to earlier diagnosis is doubtful. Palliative treatment is generally most appropriate.

REFERENCES

1. Albano EA, Kanter J. Images in clinical medicine. Sister Mary Joseph's nodule. *N Engl J Med* 2005; 352:1913.
2. Iavazzo C, Madhuri K, Essapen S, Akrivos N, Tailor A, Butler-Manuel S. Sister Mary Joseph's nodule as a first manifestation of primary peritoneal cancer. *Case Rep Obstet Gynecol* 2012; 2012:467240.
3. Gabriele R, Borghese M, Conte M, Basso L. Sister Mary Joseph's nodule as a first sign of cancer of the cecum: report of a case. *Dis Colon Rectum* 2004; 47:115–117.
4. Dar IH, Kamili MA, Dar SH, Kuchai FA. Sister Mary Joseph nodule—a case report with review of literature. *J Res Med Sci* 2009; 14:385–387.
5. Martínez-Palones JM, Gil-Moreno A, Pérez-Benavente MA, García-Giménez A, Xercavins J. Umbilical metastasis after laparoscopic retroperitoneal paraaortic lymphadenectomy for cervical cancer: a true port-site metastasis? *Gynecol Oncol* 2005; 97:292–295.

ADDRESS: Hadi Mirfazaelian, MD, Department of Emergency Medicine, Tehran University of Medical Sciences, Keshavars St., Hospital Complex, Tehran, 15686 16814 Iran; e-mail: h-mirfazaelian@razi.tums.ac.ir