

FAYSAL ALTAHAWI

Cleveland Clinic Lerner College of Medicine
of Case Western Reserve University,
Cleveland, OH

ABDUL HAMID ALRAIYES, MD

Pulmonary Diseases, Critical Care, and
Environmental Medicine, Tulane University
Hospital, New Orleans, LA

M. CHADI ALRAIES, MD, FACP

Department of Hospital Medicine,
Cleveland Clinic

The Clinical Picture

Unmasking gastric cancer

A 50-YEAR-OLD male Japanese immigrant with a history of smoking and occasional untreated heartburn presented with the recent onset of flank pain, weight loss, headache, syncope, and blurred vision.

Previously healthy, he began feeling moderate pain in his left flank 1 month ago; it was diagnosed as kidney stones and was treated conservatively. Two weeks later he had an episode of syncope and soon after developed blurred vision, mainly in his left eye, along with severe bifrontal headache. An eye examination and magnetic resonance imaging of the brain indicated optic neuritis, for which he was given glucocorticoids intravenously for 3 days, with moderate improvement.

As his symptoms continued over the next 2 weeks, he lost 20 lb (9.1 kg) due to the pain, loss of appetite, nausea, and occasional vomiting.

Computed tomography (CT) at our clinic revealed an extensive heterogeneous ill-defined infiltrative process in the retroperitoneum extending into the left pelvis, invading the left psoas, left hemidiaphragm, and left adrenal gland (FIGURE 1A). Also noted were left hydronephrosis, related to compression of the left ureter, and stomach-wall thickening, most marked near the cardia (FIGURE 1B).

Positron emission tomography showed the retroperitoneal infiltrative process and the thickened gastric cardia to be hypermetabolic (FIGURE 1C).

The area of retroperitoneal infiltration was biopsied under CT guidance, and pathologic study showed poorly differentiated carcinoma with signet-ring cells, a feature of gastric cancer.

doi:10.3949/ccjm.78a.10129

The patient underwent lumbar puncture. His cerebrospinal fluid had 206 white blood cells/ μ L (reference range 0–5) and large numbers of poorly differentiated malignant cells, most consistent with adenocarcinoma on cytologic study.

Esophagogastroduodenoscopy (EGD) revealed a large, ulcerated, submucosal, nodular mass in the cardia of the stomach extending to the gastroesophageal junction (FIGURE 2A). Biopsy of the mass again revealed poorly differentiated adenocarcinoma with scattered signet-ring cells undermining the gastric mucosa, favoring a gastric origin (FIGURE 2B).

■ THREE SUBTYPES OF GASTRIC CANCER

Worldwide, gastric cancer is the third most common type of cancer and the second most common cause of cancer-related deaths.¹ In the United States, blacks and people of Asian ancestry have almost twice the risk of death, with the highest incidence and mortality rates.^{2,3}

Most cases of gastric adenocarcinoma can be categorized as either intestinal or diffuse, but a new proximal subtype is emerging.⁴

Intestinal-type gastric adenocarcinoma is the most common subtype and accounts for almost all the ethnic and geographic variation in incidence.² The lesions are often ulcerative and distal; the pathogenesis is stepwise and is initiated by chronic inflammation. Risk factors include old age, *Helicobacter pylori* infection, tobacco smoking, family history, and high salt intake, with an observed risk-reduction with the use of nonsteroidal anti-inflammatory drugs and with a high intake of fruits and vegetables.³

In the United States, Asians and blacks have a risk of gastric cancer twice that of whites

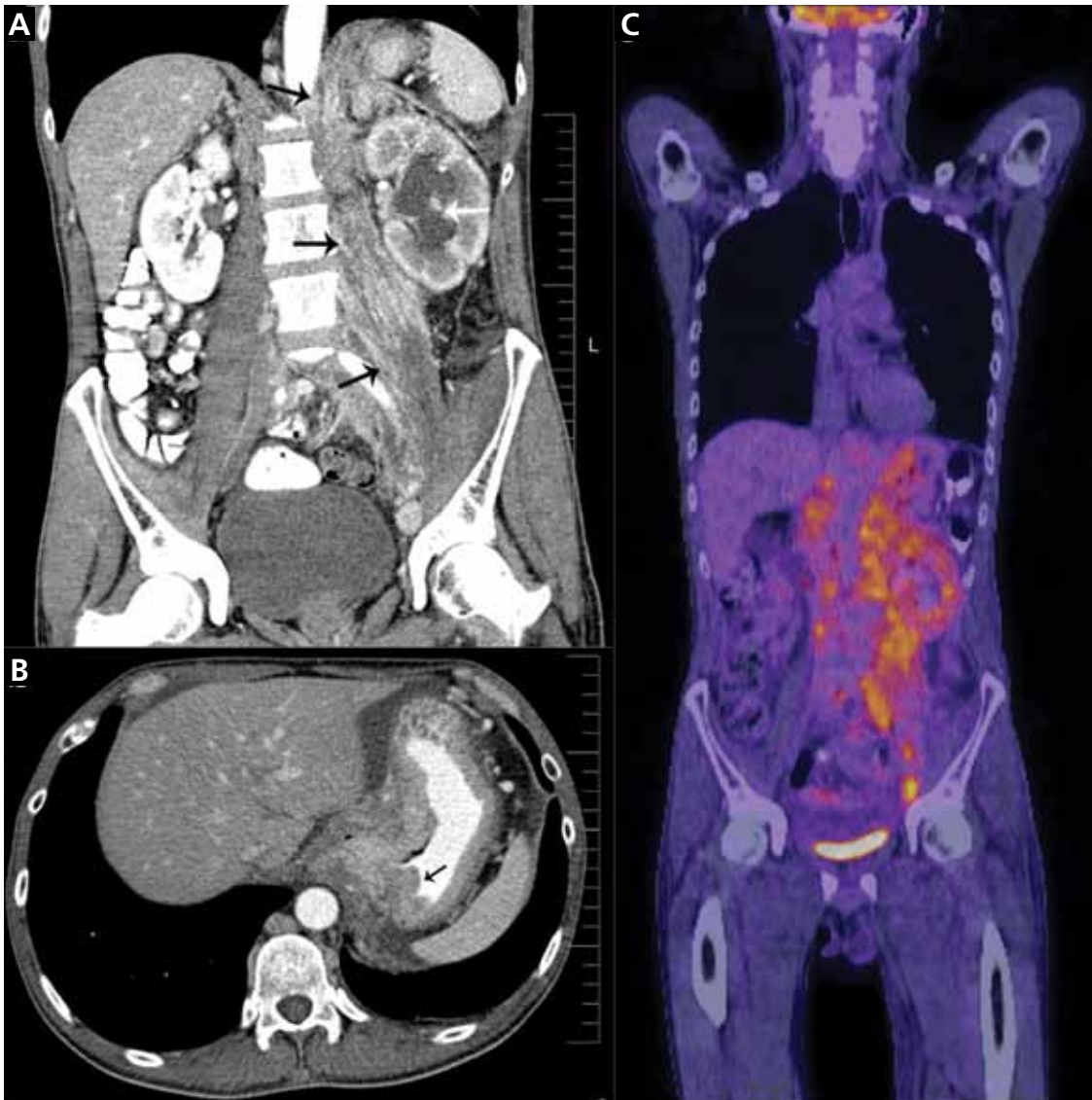

FIGURE 1. (A) Abdominal computed tomography reveals an extensive, heterogeneous, ill-defined infiltrative process in the retroperitoneum extending into the left pelvis and invading the left psoas, hemidiaphragm, and adrenal gland (black arrows), with associated left hydronephrosis (white arrow) related to compression of the left ureter. (B) Also visualized is stomach-wall thickening, particularly near the cardia (black arrow). (C) Positron emission tomography shows a retroperitoneal infiltrative process and shows the thickened gastric cardia to be hypermetabolic.

Diffuse gastric adenocarcinoma, on the other hand, has a uniform distribution worldwide, and its incidence is increasing. It typically carries a poor prognosis. Evidence thus far has shown its pathogenesis to be independent of chronic inflammation, but it has a strong tendency to be hereditary.³

Proximal gastric adenocarcinoma is ob-

served in the gastric cardia and near the gastroesophageal junction. It is often grouped with the distal esophageal adenocarcinomas and has similar risk factors, including reflux disease, obesity, alcohol abuse, and tobacco smoking. Interestingly, however, *H pylori* infection does not contribute to the pathogenesis of this type, and it may even have a protective role.³

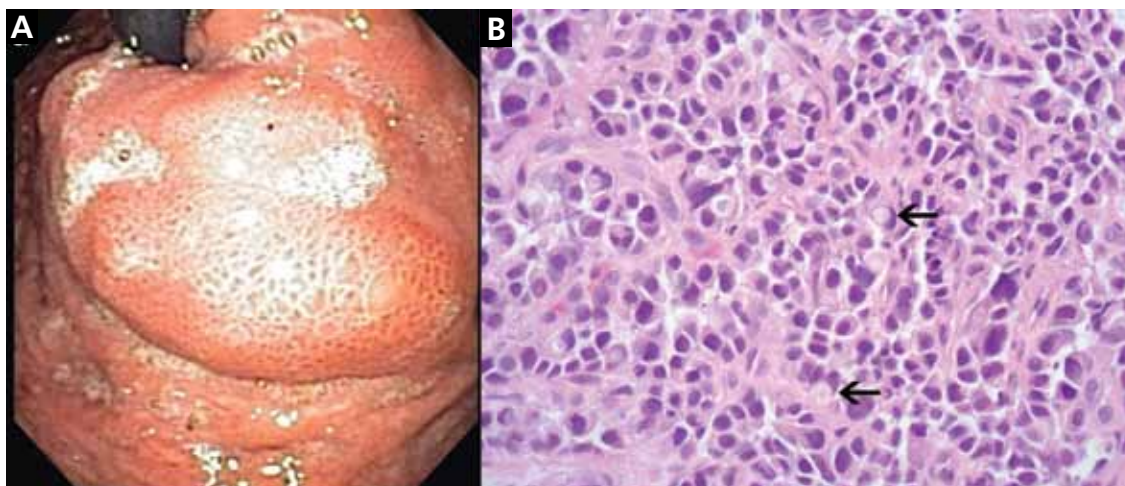

FIGURE 2. (A) Esophagogastroduodenoscopy shows a large, ulcerated, submucosal, nodular mass in the gastric cardia. (B) Biopsy shows poorly differentiated adenocarcinoma with scattered signet-ring cells (black arrows).

■ DIFFICULT TO DETECT EARLY

Gastric cancer is difficult to detect early enough in its course to be cured. Understanding its risk factors, recognizing its common symptoms, and regarding its uncommon symptoms with suspicion may lead to earlier diagnosis and more effective treatment.

Our patient's proximal gastric cancer was diagnosed late even though he had several risk factors for it (he was Japanese, he was a smoker, and he had gastroesophageal reflux disease) because of a late and atypical presentation with misleading paraneoplastic symptoms.

Early diagnosis is difficult because most

patients have no symptoms in the early stage; weight loss and abdominal pain are often late signs of tumor progression.

Screening may be justified in high-risk groups in the United States, although the issue is debatable. Diagnostic imaging is the only effective method for screening,⁵ with EGD considered the first-line targeted evaluation should there be suspicion of gastric cancer either from the clinical presentation or from barium swallow.⁶ Candidates for screening may include elderly patients with atrophic gastritis or pernicious anemia, immigrants from countries with high rates of gastric carcinoma, and people with a family history of gastrointestinal cancer.⁷ ■

■ REFERENCES

1. Parkin DM, Bray F, Ferlay J, Pisani P. Global cancer statistics, 2002. *CA Cancer J Clin* 2005; 55:74–108.
2. Crew KD, Neugut AI. Epidemiology of gastric cancer. *World J Gastroenterol* 2006; 12:354–362.
3. Shah MA, Kelsen DP. Gastric cancer: a primer on the epidemiology and biology of the disease and an overview of the medical management of advanced disease. *J Natl Compr Canc Netw* 2010; 8:437–447.
4. Fine G, Chan K. Alimentary tract. In: Kissane JM, editor. *Anderson's Pathology*. 8th ed. Saint Louis, MO: Mosby; 1985:1055–1095.
5. Kunisaki C, Ishino J, Nakajima S, et al. Outcomes of mass screening for gastric carcinoma. *Ann Surg Oncol* 2006; 13:221–228.
6. Cappell MS, Friedel D. The role of esophagogastroduodenoscopy in the diagnosis and management of upper gastrointestinal disorders. *Med Clin North Am* 2002; 86:1165–1216.
7. Hisamuchi S, Fukao P, Sugawara N, et al. Evaluation of mass screening programme for stomach cancer in Japan. In: Miller AB, Chamberlain J, Day NE, et al, editors. *Cancer Screening*. Cambridge, UK: Cambridge University Press; 1991:357–372.

ADDRESS: M. Chadi Alraies, MD, Department of Hospital Medicine, M2 Annex, Cleveland Clinic, 9500 Euclid Avenue, Cleveland, OH 44195; e-mail alraiec@ccf.org.