

Thoracic aspergillosis (part I)

Overview and aspergilloma¹

Mohammad A. Dar, M.D.
Muzaffar Ahmad, M.D.
Allan J. Weinstein, M.D.
Atul C. Mehta, M.D.
Joseph A. Golish, M.D.

With the increase in the number of patients receiving immunosuppressive therapy, the incidence of fungal infection is also on the rise. The fungus *Aspergillus*, a ubiquitous saprophyte, can produce pulmonary as well as systemic infection in several different forms. These include aspergilloma, primary pulmonary aspergillosis, allergic bronchopulmonary aspergillosis, invasive aspergillosis, and disseminated aspergillosis. The manifestations and treatment of these forms of infections vary greatly from one to another. In part I, the authors review the broad spectrum of thoracic aspergillosis with comments on the localized form, aspergilloma.

Index terms: Aspergillosis • Fungi • Review articles

Cleve Clin Q 51:615–630, Winter 1984

¹Departments of Pulmonary Disease (M.A.D., M.A., A.C.M., J.A.G.) and Infectious Diseases (A.J.W.), The Cleveland Clinic Foundation. Submitted for publication Dec 1983; revision accepted June 1984. lp

0009-8787/84/04/0615/16/\$5.00/0

Copyright © 1984, The Cleveland Clinic Foundation

Aspergillosis is produced by several different species of *Aspergillus*. *Aspergillus* occasionally may produce human infection. The lung is the most common site of infection. Aspergillosis is associated with a wide variety of clinical manifestations. These include a disseminated form, which develops in immunosuppressed patients; an allergic form, which represents a complex immunological reaction of the host to a relatively innocuous exposure to a noninvasive *Aspergillus*; and a localized form, aspergilloma, which generally is considered to be an opportunistic infection in individuals with underlying pulmonary disease. There also is a rare primary form, which develops in apparently normal hosts who have been exposed to a massive inoculum of *Aspergillus*. The purpose of this paper is to review the broad spectrum of thoracic aspergillosis with comments on the localized form, aspergilloma.

History

Ramazzini,¹ in 1713, described the development of respiratory symptoms in workers who had been exposed to the dust of overheated cereal grains, but did not relate these symptoms to exposure to a specific microorganism. Micheli,² in 1729, first described the stalks and spore heads of aspergilli. He noted that the spore chains radiated from a globelike structure. The name *Aspergillus* was chosen because of the similarity of these spore-bearing heads to the brush (*aspergillum*) which Micheli, as a priest, employed for sprinkling holy water. *Aspergillus* was found to be invasive in animals by Mayer and Emmert,³ who discovered the organism in the lungs of a jay in 1815. According to Hinson,⁴ Jäger, in 1816; Heusinger, in 1826; Deslongchamp, in 1841; and Robin, in 1853, described *Aspergillus* infection in other birds. Rivolta, in 1887, as cited by Hinson,⁴ discovered the organism in the laryngeal swelling of a horse.

Human infection probably was first described by Bennett,⁵ in 1842, in a patient with tuberculosis. The fungus isolated in this case was believed to be *Penicillium*, but may have been *Aspergillus*. As cited by Hinson,⁴ a similar case was described in the same year in Germany by Rayer. Also noted by Hinson,⁴ Küchenmeister, in 1855, discovered a fungal infection in patients with cancer of the lung. The first definite case of human *Aspergillus* infection was described by Sluyter,⁶ in 1847, in a woman who died of a chest illness. She had a fungal mass in a lung cavity. The fungus originally was reported as "mucor," but later was recognized as *Aspergillus*. In 1856, Virchow⁷ described four patients with aspergillosis who died of other causes and in whom secondary infection by *Aspergillus* developed in preexisting lung lesions. Friedreich,⁸ in the same year, and according to Hinson,⁴ Furbringer, in 1876, reported growth of the fungus in tuberculous cavities. Cohnheim,⁹ in 1865, identified the fungus in the alveoli of a man who had suffered from pulmonary infarction.

In 1887, Osler¹⁰ reported the case of a 19-year-old woman who for 11 years, at three-month intervals, had expectorated dark bodies, which consisted almost entirely of mycelia and spores of *Aspergillus*. In 1890, Wheaton¹¹ described a two-year-old child who died of pneumonia and had *Aspergillus* in the lungs and lymph nodes.

In 1890, at an international conference in Berlin, Dieulafoy et al¹² described aspergillosis in

three pigeon crammers (feeders) who had had chronic symptoms. They attributed the symptoms to infection with *Aspergillus* and called it *maladie des graveurs*. The disease was similar to chronic pulmonary tuberculosis, with symptoms of dyspnea, cough, purulent sputum, and repeated minor episodes of hemoptysis. The sputum did not contain acid-fast bacilli, but contained *Aspergillus fumigatus*. The authors suggested that the grain used to feed pigeons, known to be heavily contaminated with the fungus, had produced the disease. They named the disease *pseudotuberculose mycosque*.

In 1893, 1895, and 1897, Rénon^{13,14} reported two cases in hair combers who had used rye flour for removing grease from hair before fashioning wigs. These cases, in addition to those of Dieulafoy et al,¹² led Rénon to consider aspergillosis to be a trade disease among those involved in the artificial feeding of pigeons and those who worked with hair and hair products. The infecting agent was identified as *A fumigatus*, and rarely, *Aspergillus niger*, the spores of which might be mingled with grain, seeds, or flour. Rénon referred to primary and secondary aspergillosis, the latter consisting of instances in which the fungus was found in association with carcinoma, bronchopneumonia, or tuberculosis. The evidence cited to support the existence of a primary form of infection was the inability to discover tubercle bacilli in most of the cases and the death of rabbits and pigeons 10–20 days after inoculation with *A fumigatus*. However, there was no supporting postmortem evidence.

Boyce,¹⁵ in 1892, and Arkle and Hinds,¹⁶ in 1896, reported two more cases, the former in association with thrombosed vessels. As cited by Hinson,⁴ Mirsky was the first to identify *Aspergillus versicolor* in the sputum in 1903, and Steele¹⁷ reported similar findings in 1926. Holden¹⁸ described *Aspergillus nidulans* in the sputum in 1915, and Bethune and Moffatt¹⁹ reported *A niger* infection in 1933. Wahl²⁰ was first to discover *Aspergillus flavus* in the sputum in 1928. In 1912, Raether²¹ reported that a large inoculum of the fungus was required to produce disease in man because man was relatively resistant to *Aspergillus* infection. Kleberger,²² in 1920, and Kaufmann,²³ in 1922, suggested that grippe and diabetes might be predisposing causes of pulmonary aspergillosis.

In 1924, pleural cavity infection with *Aspergillus* was described by Cleland,²⁴ who reported a

patient in whom fungal infection followed an empyema produced by a gunshot wound. Further cases were reported by Barlow,²⁵ Golebiowski,²⁶ and Sochocky.²⁷

In 1887, Popoff, as cited by Hinson,⁴ described an allergic variety of aspergillosis in a 21-year-old woman who had symptoms of asthma and whose sputum did not contain acid-fast bacilli, but consisted of many casts comprised of *Aspergillus* mycelia and spores. In 1897, Rénon described an association between asthma and aspergillosis, and v. Leeuwen²⁸ et al, in 1925, drew attention to this association. Reports by Hammerman et al,²⁹ in 1925; Brenton,³⁰ in 1930; Flood,³¹ in 1931; and Brown,³² in 1932 and 1936, confirmed the association. In 1936, Feinberg³³ demonstrated that between 1% and 20% of asthmatics have positive skin tests to *Aspergillus* extract. In 1952, Hinson et al⁴ reported three patients with symptoms of recurrent asthma, pulmonary infiltrates, fever, eosinophilia, and plugging of bronchi produced by *A fumigatus* hyphae. It was at that time that allergic bronchopulmonary aspergillosis was recognized.

Aspergillus species are found more commonly in the sputum of patients with asthma than in those with other lung diseases. A large series of patients with allergic aspergillosis was reported by Campbell and Clayton,³⁴ in 1964, who described 87 patients with allergic bronchopulmonary aspergillosis and 27 with probable allergic bronchopulmonary aspergillosis. In 1968, Henderson³⁵ reported 32 such patients. Immediate skin reaction, bronchial hypersensitivity, and precipitating serum antibodies to *A fumigatus* extract were demonstrated by Pepys et al,³⁶ in 1959, and Longbottom et al,³⁷ in 1964. Also in 1964, Campbell and Clayton³⁴ reported positive skin tests in 99% and precipitins in 69% of patients with allergic aspergillosis. In 1966, Pepys³⁸ emphasized the possible role of precipitins in the pathogenesis of the disease. In 1968, Patterson and Golbert³⁹ described the first case of allergic bronchopulmonary aspergillosis in the American literature.

According to Villar and Pimentel,⁴⁰ Figuerra first reported aspergilloma in the Portuguese literature in 1862. In 1936, Leon-Kinderberg et al⁴¹ were the first to report aspergilloma simulating bronchogenic carcinoma. The French literature cites Dévé,⁴² in 1938, as the first to report aspergilloma, which he called *mega-mycetome intrabronchectasique*. Metras and Thomas,⁴³ in

1946, and Monod et al,⁴⁴ in 1952, attributed the formation of aspergilloma to the dilatation of a normal bronchus as a result of the pressure of a growing fungus colony, which had implanted on it. Levin,⁴⁵ in 1956, who reviewed the literature and reported four cases, and Vellios et al,⁴⁶ in 1957, disputed this theory and suggested that the fungus is a saprophyte that fortuitously invades preexisting pathologic foci.

In 1958, Foushee and Norris⁴⁷ reported a case of primary cavitory aspergillosis limited to the right upper lobe, but Orie et al,⁴⁸ in 1960, and Villar et al,⁴⁹ in 1963, doubted that primary aspergilloma exists. They suggested that there is a preexisting lung cavity or cyst in which the fungus grows saprophytically to produce the fungus ball. The role of bronchiectasis in the pathogenesis of secondary aspergilloma was established by Vantrappen et al,⁵⁰ in 1959, who demonstrated small fungal masses in bronchiectatic sacs. Goldberg,⁵¹ in 1962, and Macartney,⁵² in 1964, demonstrated enlargement of aspergillomata and their cavities. In 1973, Pepys⁵³ suggested that bronchial dilatation was due to the precipitin-mediated Arthus-type reaction in the bronchus, and that the aspergilloma was the source of the antigen.

Occupational history

Aspergillosis as an occupational disease in pigeon crammers, wigmakers, fur cleaners, farmers, and others exposed to large numbers of spores was described by Rénon,^{13,14} in 1893, 1895, and 1897; Dieulafoy et al,¹² in 1890; Schneider,⁵⁴ in 1930; Bethune and Moffatt,¹⁹ in 1933; Cannon,⁵⁵ in 1935; Stolow,⁵⁶ in 1939; Rubin,⁵⁷ in 1947; and Davidson,⁵⁸ in 1948. In 1945, Coe⁵⁹ reported the only case of aspergillosis for which financial compensation was awarded. The patient was a stockyard worker who had chronic respiratory symptoms that developed after he had worked in contact with hay, grain, corn, and straw for more than 20 years. Considerable doubt concerning the validity of aspergillosis as an occupational disease was raised by Macartney,⁵² in 1964; he noted that the only indisputable fact emerging from all previous reports was that the patients had been engaged in occupations that had exposed them to a high likelihood of fungal contamination. Riddell and Clayton,⁶⁰ in 1958, and Pepys et al,³⁶ in 1959, reported that 7% of sputum cultures in patients with a wide variety of chest diseases revealed *A*

Table 1. Classification

| |
|---|
| Noninvasive aspergillosis |
| Aspergilloma |
| Allergic bronchopulmonary aspergillosis |
| Mucoid impaction |
| Bronchocentric granulomatosis |
| Eosinophilic pneumonia |
| Extrinsic allergic alveolitis |
| Invasive aspergillosis |
| Primary invasive aspergillosis |
| Secondary invasive aspergillosis |
| Disseminated aspergillosis |

fumigatus, indicating that the presence of *A. fumigatus* does not confirm its pathogenic role. In 1946, Hunter and Perry⁶¹ studied bagasse shredder operators, and in 1961, Stallybrass⁶² investigated grain millworkers, in whose occupations the *Aspergillus* spore count in the environment is extremely high, but failed to demonstrate an increased incidence of pulmonary aspergillosis.

Epidemiology

The genus *Aspergillus* belongs to the order Moniliales and the class Deuteromycetes (higher fungi). *Aspergillus* is a ubiquitous saprophyte,⁶³ which is widely distributed in nature. It exists in soil, decaying vegetation,^{64,65} rotted wood,^{64,65} fur,⁶⁵ swimming-pool water, flour, human hair,⁶⁶ common foods,^{42,67} hospital wards, and as a common contaminant in bacteriology laboratories.^{63,68} It is a common pathogen of birds.⁶⁴

Foodstuffs may be invaded by aspergilli, and foods that are well preserved against decomposition by bacteria support the slow growth of *Aspergillus* at low temperatures. Approximately 350 species of *Aspergillus* have been identified⁶⁶; these have a worldwide distribution. Human infection is most commonly produced by *A. fumigatus*. Other species, which are occasionally pathogenic to man, are *A. flavus*,⁶⁹ *A. niger*,^{63,70} *Aspergillus terreus*,⁷¹ *A. nidulans*, *Aspergillus carneus*, *Aspergillus sulphureus*,⁷⁰ *Aspergillus glaucus*,⁷² *Aspergillus oryzae*, and *Aspergillus sycowi*.⁵² Aspergillosis is found in all races.⁶⁵ It is more common in adults than in children, and in males more than in females.⁶⁵ The respiratory tract, external auditory canal, skin, and nails are the most common sites of infection. Occasionally, when the infec-

tion becomes disseminated, meningitis, encephalitis, endocarditis, and involvement of the paranasal sinuses and orbit may occur.

Aspergillus species are filamentous fungi producing airborne spores. The number of *Aspergillus* spores in the air increases significantly during the autumn and winter months.^{34,73}

Because of the wide distribution⁶⁵ and the perennial presence of *Aspergillus*,⁶⁷ the fungal spores probably are inhaled and expectorated by the population at large.^{36,67,74} Since *Aspergillus* is a common contaminant of sputum and may, at times, be present in the respiratory tract without harmful effects, *Aspergillus* cultured from the sputum does not establish it as the organism responsible for clinical manifestations in a particular patient.^{34,36,52,65,67,68,75,76}

The manifestations of aspergillosis vary in severity from saprophytism to the production of fulminant fatal infection. The invasive capacity of the spores depends on the quantity of the inhaled spores and the physical condition of the person who has inhaled them.⁶⁵

Aspergillus may be grown on many media.⁶⁴ The most useful medium for isolation of the fungus is 2% malt extract in 2% agar without added peptone or glucose, but containing antibiotics. Blood agar or brain/heart infusion agar also are adequate for the growth of *Aspergillus*. Sabouraud's glucose and maltose agars often are used.^{75,76} However, these are not entirely satisfactory since growth of the fungus is predominantly vegetative.⁷⁷

To culture aspergilli, it is advisable to collect sputum specimens in sterile glass containers. *A. fumigatus*, if present, usually will appear within 48 hours, but it may be necessary to maintain the culture for as long as seven days. The culture may be incubated at 37°C–45°C, which may aid in differentiating *Aspergillus* from other fungi. Some cultures are grown on media containing streptomycin⁶⁵ or chloromycetin and penicillin,^{65,77} since aspergilli are resistant to these antibiotics, which serve to eliminate bacterial contamination of the culture. An adequate oxygen tension is essential to the development of spores, but mycelia grow under relatively anaerobic conditions.⁵²

The *Aspergillus* colony is a white mass of interweaving mycelial threads,^{4,64} from which occasional cells, known as "foot cells," enlarge.⁷⁷ The foot cells produce a shoot, which elongates upward (conidiophore) and bears a swollen vesicle

at its free extremity. From this vesicle, shorter stalks arise like the bristles of a brush (phialides). Each stalk bears a row of conidia or spores, which may be colored, producing varying tints to the mature colonies, from smoky green to gray or purplish-gray.^{4,20,77} In tissues, the mycelia seldom bear conidia or conidiophores; since these are necessary for identification, it is impossible to identify the organism or to determine its species without isolation on artificial media.²⁰ The ability to grow on many different substrates under a wide range of environmental conditions has enabled some aspergilli to colonize living and dead animal tissue. The normal life cycle of aspergilli in nature includes spore germination, substrate colonization, fructification, and airborne dissemination.

Classification

In 1952, Hinson et al⁴ classified aspergillosis; since then, various modified classifications have been proposed. *Table 1* lists the currently recognized forms of pulmonary disease produced by *Aspergillus* species. Mediastinal involvement may occur in both primary and secondary invasive forms of the disease.

ASPERGILLOMA

The essential feature of a mycetoma is a ball of mycelia lying free in a pulmonary cavity, which communicates with the bronchial tree. It usually is regarded as a saprophytic manifestation of a fungus growing in a preformed and poorly drained lung space. Mycetoma has occasionally been described with other fungi, including *Candida*,^{45,78} *Coccidioides immitis*,⁷⁹ Mucorales,⁸⁰ *Cephalosporium*,⁸¹ *Metschnikowia pulcherrima*,⁷¹ *Penicillium* species,⁸² and *allescheria boydii*,^{83,84} but these cases remain controversial.⁸² Aspergilloma is the most frequent form of aspergillosis.⁸⁵ Macpherson⁸⁶ found aspergilloma in 0.01% of a population of 60,000 who had undergone radiography performed during the preceding 10 years. The incidence of aspergilloma in the general population is unknown, but has been estimated to be 0.01%–0.02%.^{82,87} Pepys et al³⁶ found a 0.02% incidence of aspergilloma after studying 2,080 patients. In a series of 360 cases of pulmonary aspergillosis, Eckelmans⁸⁸ found 67.5% to have aspergilloma.

The most common disease antecedent to the development of an aspergilloma is tuberculosis. *Table 2* lists the conditions predisposing to asper-

Table 2. Diseases predisposing to the development of aspergilloma

| |
|---|
| Tuberculosis |
| Sarcoidosis |
| Pneumoconiosis |
| Pulmonary infarction |
| Histoplasmosis |
| Healed abscess cavities |
| Bullous emphysema |
| Ankylosing spondylitis |
| Congenital heart disease |
| Bronchiectasis |
| Allergic bronchopulmonary aspergillosis |
| Pneumothorax |
| Radiation fibrosis |
| Postlobectomy (bronchial stump) |
| Invasive aspergillosis |
| Blastomycosis |
| Cryptococcosis |
| Cavitary bronchogenic carcinoma |
| Congenital cysts |
| Alveolar proteinosis |

gilloma. Rzepecki et al,⁸⁹ in a review of 113 cases of pulmonary aspergillosis, found a 72% (85 cases) incidence of pulmonary tuberculosis as the predisposing disease. In most of the patients with pulmonary tuberculosis, the duration of infection was more than five years, but in more than 30 cases, the history suggested a duration of 10, 15, 20, and even 30 years. Unnecessarily prolonged or erroneous chemotherapy was found to be a common factor in these patients. Minárik et al⁹⁰ reported an 18% incidence of aspergilloma in patients with underlying pulmonary tuberculosis. In most of the patients, aspergilloma developed within the first three years of debacillization. Villar and Pimentel,⁴⁰ in a series of 68 cases, reported a 50% incidence of thoracic aspergilloma in patients with underlying pulmonary tuberculosis. During 1964–1965, the Research Committee of the British Thoracic and Tuberculosis Association reviewed 544 patients who had had sputa negative for tubercle bacilli for at least a year and who had a residual cavity of 2.5 cm or more in diameter.⁹¹ These patients were resurveyed after three to four years. In the initial survey, 11% of the precipitin-positive patients had definite radiological evidence of aspergilloma, and 4% were considered to have probable aspergilloma. At the time of the second survey, the incidence had changed to 17% and 3%, respectively.⁹² The highest maximum incidence of

Aspergillus infection occurred in those who had had cavitary tuberculosis for 7–11 years. McCarthy and Pepys,⁹³ in a series of 28 patients with aspergilloma, found that 25% (7 patients) had a history of pulmonary tuberculosis; similar observations have been made by others.^{48,82,87,93–106}

The second most common predisposing disease is sarcoidosis. In patients with sarcoidosis, cystic cavities frequently develop in the upper lobes. *Aspergilli* often proliferate to form a fungus ball in such patients.¹⁰⁷ Fougner and Gjone¹⁰⁸ were the first to recognize the association between sarcoidosis and aspergilloma. Israel and Ostrow¹⁰⁷ reported 10 patients with sarcoidosis in whom aspergilloma developed, and many others report the association between sarcoidosis and aspergilloma.^{88,93,98,107,109–111}

Aspergilloma has also been noted to be a sequela of pulmonary infarction, histoplasmosis, pneumoconiosis, ankylosing spondylitis, congenital heart disease, healed abscess cavities, radiation fibrosis, bullous emphysema, pneumothorax, cavitary bronchogenic carcinoma, bronchiectasis, alveolar proteinosis, postlobectomy bronchial stump, blastomycosis, cryptococcosis, echinococcus cysts, allergic bronchopulmonary aspergillosis, invasive aspergillosis in compromised hosts, and congenital pulmonary cysts.

Some investigators believe that the development of aspergilloma may take place in the absence of preexisting lung disease.^{47,73,112,113} Sawasaki et al¹¹⁴ presented experimental evidence in rabbits for a primary check valve mechanism in the production of pulmonary cavitary aspergilloma. This was produced when a fungal mass resulting from injected spores grew on an ulcerate bronchial wall, with an associated induced stenosis of a pulmonary or a bronchial artery. However, this concept remains highly controversial.

Antibiotics and corticosteroids have been thought to promote fungal growth in man. Minarik et al⁹⁰ observed stimulation of the growth of *Aspergillus*, and subsequent enlargement of an aspergilloma, in 5 patients who had received antibiotics and corticosteroids. The effect of corticosteroids and antibiotics on this fungal growth, however, is disputed by other investigators.^{40,93,106}

Pathogenesis and pathology of aspergilloma

Villar et al¹⁰² divided the life cycle of aspergilloma into five stages.

1. *Initial stage.* In this stage, the sporulating conidiophores grow on the wall of a cavity within an air space and subsequently peel off to form a fungus ball. Necrotic lung tissue is colonized by the fungus, which forms vegetative-type hyphae, which are always viable. The process varies with the degree of host resistance. In this stage, clinical symptoms or radiological signs are rarely observed. In most cases, the mycetoma develops slowly, but rapid growth has occasionally been observed in which fungus balls of 3.0 cm or more in diameter develop during the course of a few weeks.^{82,115}

2. *Second phase or fully developed stage.* In this stage, the fungus both grows and dies and the mycetoma is comprised of both living and dead fungus. The growing fungus forms one or more brownish balls as mycelia and debris are shed. The different staining characteristics of the fungus, fragmentation, softening, and deposition of calcium differentiates living from dead fungus. The epithelial lining of the cavity is rarely maintained, and its size increases as a result of the growth of mycelia and the inflammatory reaction caused by mycotoxins. Subsequently, fibrotic scarring develops following the formation of granulation tissue. The fungus grows in a partially filled cavity, causing the mycetoma to grow over a period of time.

3. *Third phase or calcified aspergilloma.* When the fungus dies, it undergoes regressive changes in structure, leading to softening, fragmentation, and focal calcification. In this phase, instead of remaining focal, the calcification involves the greater part of the fungus ball, which then becomes completely transformed into a calcified structure. This is believed to take place only in patients in whom the dead fungus remains within a cavity and subsequently forms a calcified aspergilloma. Pimentel¹¹⁶ reported nine cases of aspergilloma with evidence of calcification. Villar et al¹⁰² reported four of 30 aspergillomas that had calcified. Nime and Hutchins¹¹⁷ observed calcium oxalate deposition in the fungus ball in 11 patients with aspergilloma and suggested that the presence of calcium oxalate deposits depends on the *Aspergillus*, which is known to produce oxalic acid. The oxalic acid from the fungus combines with the calcium from the patient, producing deposits of calcium oxalate crystals adjacent to the mycelium. These investigators and others suggested that the tissue necrosis adjacent to the mycelium is due to oxalic acid deposition.^{117,118}

4. *Fourth or residual stage.* This stage is identified in two forms: (a) abscesses containing only fragments of mycelia and (b) bronchololiths and cavernoliths found in bronchial dilatations of pulmonary cavities as tiny concretions, either free or incorporated within the granulation tissue of the cavity wall.

5. *Fifth or abortive stage.* This form is considered pathologically similar to the residual form; the only difference is that it is not preceded by the fully developed stage.

Rarely, a patient with aspergilloma may experience progressive symptoms with increasing lung infiltrates. At necropsy, these patients have been found to have invasive aspergillosis.^{35,47,71,101,119-121} However, Varkey and Rose¹⁰¹ believe that the risk of aspergilloma progressing to invasive aspergillosis or producing hematogenous dissemination of the fungus is negligible, occurring only in patients who receive immunosuppressive and cytotoxic drugs.

The cavity in which the pulmonary aspergilloma forms often has an intact epithelial lining. The fungal colony acts as a foreign body, which keeps the cavity open, thus preventing healing of the underlying lung disease. In the case of erosion, the cavity wall usually is lined by chronically inflamed granulation tissue, which has no specific histological features. Multinucleated giant cells, some of which enclose fungal hyphae, sometimes may be seen. This is due to a phagocytic response to the incorporation of fungal elements in growing granulation tissue and does not indicate invasion by the fungus.

Spontaneous disappearance of aspergilloma has been observed on radiographs by many investigators.^{92,107,122-124} Nevertheless, the actual frequency of this phenomenon is difficult to determine. In two cooperative studies, Davies,¹²⁵ in 1970, and Hammerman et al,¹²³ in 1973, found spontaneous lysis in 10% of cases. Varkey and Rose¹⁰¹ reported the disappearance of aspergillomas in 4 patients after following 8 untreated patients for an average of 50 months.

Clinical features (Table 3)

Aspergilloma, in general, does not produce an adverse effect on health and body weight. This is particularly true in patients who do not have any allergic diatheses.^{45,77,126} The lesions may remain stable for long periods of time.⁴⁵ The diagnosis usually is made when the patient is in the fourth or fifth decade of life. The incidence

Table 3. Clinical features of aspergilloma

| |
|-------------------------|
| Hemoptysis |
| Cough and sputum |
| Clubbing |
| Fever |
| Malaise |
| Weight loss |
| Reactive airway disease |
| Pleuritis (uncommon) |

of aspergilloma is higher in males than in females.^{40,93} Villar et al⁴⁰ reported an age incidence between 10 and 63 years, with the highest between 30 and 40 years. In 8 patients reported by Laustela,¹⁰⁵ ages ranged between 20 and 47 years, and sex distribution was equal. Reddy et al¹²¹ reported an average age of 55 years and a male to female ratio of 4 to 1. The apical regions of the lung usually are involved by aspergilloma except in patients predisposed by allergic bronchopulmonary aspergillosis in whom the area most commonly involved is the midlung field. Atopic patients appear to suffer from generalized symptoms more than those who are not atopic. Davies and Somner¹⁰⁶ described two patients who had chronic ill health, weight loss, dyspnea, copious purulent, and frequent bloodstained sputum, without evidence of bacterial infection. Similar constitutional symptoms have been noted by other investigators, particularly in patients with hypersensitivity to *Aspergillus*.^{42,93,96,101,127} Patients with atopy have associated allergic bronchopulmonary aspergillosis with symptoms of asthma and large quantities of sputum production. Superimposed bacterial infection may be present and may be responsible, at least in part, for the sputum production in these patients.⁹³

The most common and important clinical feature is hemoptysis.⁹⁹ This may range from infrequent small episodes of blood-tinged sputum to massive and fatal exsanguinating hemorrhage.^{48,88,92,93,98,107,111} The incidence of hemoptysis varies between 50% and 80%. McCarthy and Pepys⁹³ reported an 82% incidence of hemoptysis in a series of 28 patients. Levin⁴⁵ found a 63% incidence in 27 patients. Villar and Pimental⁴⁰ suggested that patients with calcified aspergilloma have a higher incidence of hemoptysis; they attributed this to traumatization of vascular granulation tissue by the movement of the concentrations within the cavity, as the result of cough and respiratory movements.

Table 4. Modalities used to determine a diagnosis of aspergilloma

| |
|---------------------------------------|
| Radiology |
| Immunology |
| Mycology |
| Strontium isotope scanning |
| Transbronchial or percutaneous biopsy |

Hemoptysis developed primarily in patients harboring live fungi.⁴⁰ Solit et al⁹⁸ have reported five deaths due to massive hemoptysis in 32 patients with aspergilloma. In 36 patients with aspergilloma, whose course was assessed by Karas et al¹²⁸ over a period of one year, 8 of 23 patients with hemoptysis were considered to have life-threatening hemorrhage. Approximately 4% of patients died from hemoptysis and 5% of patients required surgical resection. The incidence of death was about three times higher than expected.¹²⁹ Once hemoptysis has occurred, the possibility of a fatal hemorrhage may be as high as 30%.¹¹¹ The cause of hemoptysis is disputed. Villar and Pimentel,⁴⁰ in 1962, and Pimentel,¹¹⁶ in 1966, suggested that it was due to mechanical movement of the fungus ball within the cavity, traumatizing highly vascular angiomatous granulation tissue. Macartney⁵² suggested that a hemolytic endotoxin isolated from *Aspergillus* might be responsible for hemoptysis. Others believed that a trypsinlike proteolytic enzyme and an anticoagulant produced by *Aspergillus* might be responsible for the bleeding.^{34,107}

Other symptoms include cough with sputum production, hemoptysis with or without asthma, and clubbing of the fingers, which is observed in approximately 33% of patients. McCarthy and Pepys,⁹³ in a series of 28 patients, reported cough with sputum production in 100% of the cases, asthma in 43%, flecks or brown pieces in the sputum in 22%, clubbing in 29%, airway obstruction in 43%, and localizing signs, including a dull percussion note, bronchial breath sounds, and crepitation in the region of the lesion, in 86%. Levin,⁴⁵ in a series of 27 patients, did not detect fever, pain, weight loss, or asthma. Cough with expectoration, however, was the second most common feature. Others have noted similar constitutional symptoms, particularly if the patient was hypersensitive to *Aspergillus*.^{101,127} Slowly progressive dyspnea occurs occasionally.¹⁰⁶ It may result from thickening of the pleura over

the cavity when aspergilloma appears.⁷⁷ Obstructive pneumonitis may occur if the fungus ball obstructs the bronchus leading from the cavity.

Diagnosis

The various diagnostic modalities that may be used to assist in the diagnosis of aspergilloma are noted (Table 4).

Roentgenography is probably the most important diagnostic tool. A posteroanterior chest radiograph, followed by laminography of suspected areas, has proved valuable. Pesle and Monod¹³⁰ described a characteristic radiographic sign: a rounded, dense opacity occupying some or most of the cavity and fully or partially surrounded with a crescent patch of air (Monod's sign) (Figure). This is the most frequently found radiological abnormality indicating aspergilloma.^{49,51,131} According to Vellios et al,⁴⁶ Dève, in 1938, was the first to use this finding when making a diagnosis. The mass may move within the cavity as the patient changes position, indicating that it is free within the cavity.^{131,132} The air space may not be detected on the chest radiograph if the fungus ball has completely filled the cavity. In such cases, laminography may be helpful.⁵¹ The aspergilloma cavity may be rounded, oval, elongated, or irregular. The most common abnormality is the round or oval cavity. The irregular form is most likely to be associated with preexisting lung disease.¹³¹ Although such a radiograph is characteristic of aspergilloma, it may also be seen rarely in a resolving blood clot in a cavity, a pulmonary hydatid cyst, a lung abscess containing necrotic tissue, a neoplasm with peripheral cavitation, and in liquefied infarcts.¹³¹ Irregular calcified densities may be present within the cavity.^{51,116} Pleural thickening overlying the cavity also has been described. Libshitz et al¹³³ have noted that pleural thickening is a frequent manifestation of *Aspergillus* superinfection in cystic and cavitary pulmonary disease, that it may precede the appearance of the aspergilloma by two or three years, and that, when seen, it should suggest the possibility of *Aspergillus* superinfection. Other radiographic findings that may be observed are bronchiectasis in the region of the aspergilloma, an extensive area of patchy infiltrate, and lobar shrinkage contiguous to the fungus ball cavity.⁸² Aspergilloma is predominantly located in the upper lobes.^{45,77} A report from the British Tuberculosis Association found that the fungus ball was located in the right upper zone

in 37% of the cases, in the left upper zone in 50% of the cases, in the right middle zone in 5% of the cases, and in the left middle zone in 7% of the cases.¹³⁴ Strontium-85 uptake by soft tissue infected by *Aspergillus* during radionuclide scanning was first reported by Ray et al,¹³⁵ who believed that the *Aspergillus* metabolized and concentrated the isotope and that the strontium was bound to the fungal hyphae. Yet, as noted by Adiseshan and Oliver,¹³⁶ this was not supported by the findings in resected aspergillomas; they found more radioactivity in the chronic inflammatory tissue surrounding the fungus ball than in the fungus ball itself.¹³⁷ Rawal and Adiseshan¹³⁸ found that culture filtrates and not the fungal hyphae contained measured proportions of radioactivity and that a fungal metabolite was responsible for strontium-85 binding. It was further suggested that *Aspergillus* metabolites may diffuse into the surrounding tissue of the cavity wall, accounting for the scanning results. These reports indicate that strontium lung scanning may provide a useful adjunct to the diagnosis of aspergilloma and other forms of aspergillosis. Other investigators, however, have reported a high rate of false positives.¹³⁹

Immunology

Immunological techniques, including estimation of precipitating antibody to *Aspergillus* antigen, have proved to be useful diagnostic tools. Precipitating antibodies against *Aspergillus* antigen have been found in 92% to 100% of patients. The presence of precipitating antibodies in the sera of patients suffering from pulmonary aspergillosis was reported by Pepys³⁶ in 1959. This was followed by the demonstration of precipitating antibodies in 98% of 57 patients studied by Longbottom et al.¹⁴⁰ These investigators applied agar gel double diffusion and immune electrophoresis tests and graded the tested serum according to the precipitation bands formed: grade I (positive in double diffusion tests or giving a single band in immune electrophoresis), grade II (two to four bands), grade III (five to seven bands), and grade IV (eight or more bands on immune electrophoresis). Many others have confirmed the significance of antibodies to *Aspergillus* antigen.^{45,87,88,91,93,96,102,107,141,142-146} A C-substance-like material, which may produce false-positive tests by reacting with C-reactive protein, has been found in some *Aspergillus* extracts; this may be eliminated by the addition of sodium



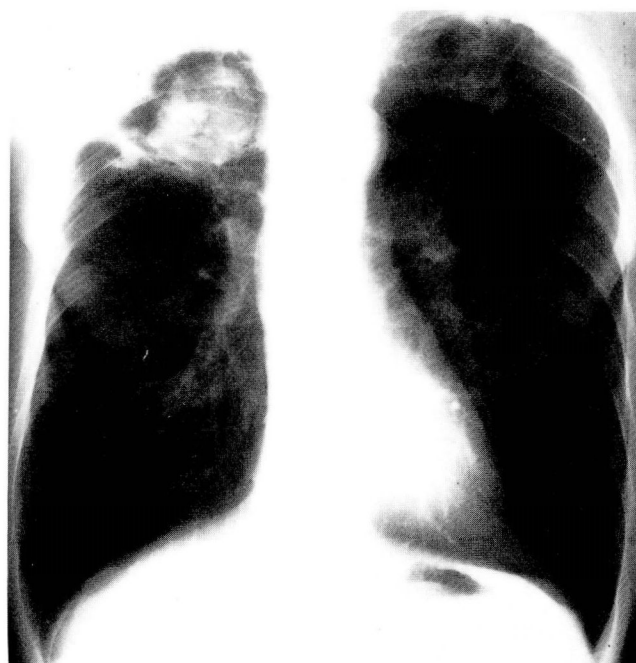

Fig. Aspergilloma in a preexisting right upper lobe cavity. Note the crescent sign.

citrate to the agar gel test.¹⁴⁷ The precipitins may become weaker, and even disappear after removal or regression of the aspergilloma.^{140,142,148-150} Postsurgical follow-up, however, has shown persistence of precipitins for as long as four years. These limitations make the test inadequate for serial determinations.⁸² A negative test may be due to a well-encapsulated fungus, excess circulating antigens, immunoglobulin deficiency, a fungus with poor antigenic qualities, and immunosuppressive treatment. It has been suggested that the presence of three or four serum precipitin bands may indicate the presence of aspergilloma.^{36,140}

Patients with aspergilloma have a strongly positive quantitative primary binding test, which provides serial quantitative measurements following therapy.^{104,151-153} They frequently have elevated serum IgG and IgA levels,¹⁵¹ and antibodies to *Aspergillus* components specific to both IgG and IgM have been found, most associated with immunoglobulin class IgG.¹⁵³ Patterson et al¹⁰⁴ have recently demonstrated that some patients with aspergilloma may have large quantities of serum IgE, the major portion of which is not specific for *Aspergillus*.

Positive skin reactions to the protein fraction of *A. fumigatus* have been described; these consist

of an immediate reaction occurring 10 to 15 minutes after the intradermal skin test (type 1) and a delayed reaction occurring 8–10 hours later (type 3).^{93,154} Although allergy has not been shown to play a part in the formation of aspergilloma, 30% to 40% of patients may demonstrate immediate skin-test reactions.^{134,140} Assem and Turner-Warwick¹⁵⁵ demonstrated IgE and IgG cytophilic antibodies in only 2 patients with aspergilloma who had symptoms of weight loss and fatigue. However, IgG precipitating antibodies in large quantities were found in all the aspergilloma patients who were investigated.¹⁵⁵ Hilvering et al⁹⁶ suggested that the rarity of the type 3 reaction may be due to localization of the fungus within the cavity. Johnson⁷⁷ believed that the presence of IgG cytophilic antibodies may be the underlying mechanism for the type 3 reaction. Stevens et al¹⁵⁶ suggested that the type 3 reaction may be responsible for exacerbating the disease in aspergilloma patients.

Cellular immunity in patients with *A fumigatus*-related lung disease was studied by Haslam et al,¹⁵⁷ who demonstrated only 1 patient out of 3 with aspergilloma to have significant lymphocyte transformation to five different batches of *A fumigatus* antigen. Goldstein¹⁵⁸ found that patients who had a negative lymphocyte transformation or intradermal skin tests had the highest levels of precipitins in the serum, and improvement in lymphocyte response in 3 out of 4 patients occurred after the aspergilloma had been resected. Forman et al,¹⁵⁹ who studied 4 patients with aspergilloma, found a significant lymphocyte response to *Aspergillus* antigens in 3; all of these patients had normal serum IgE levels. They concluded that T-cell and B-cell sensitization may play a role in aspergilloma; however, further investigation is necessary to establish the role of cellular immunity in aspergilloma.

Mycology

Sputum culture frequently yields the fungus in patients with aspergilloma. Culture confirmation of the fungus in the sputum depends on whether the fungus ball consists of viable or dead fungus and on the patency of the bronchus leading from the aspergilloma.⁹⁵ McCarthy and Pepys⁹³ demonstrated fungal mycelia under direct microscopic examination in 39% of patients; the fungus was cultured in 57% of patients, primarily in those with positive skin tests and associated allergic bronchopulmonary aspergillosis. In other

series, the fungus was cultured in 55%–100% of the patients studied.^{88,107,140,144} Recent reports indicate that fiberoptic bronchoscopy may significantly increase the likelihood of isolation of the fungus.^{128,160,161} Sputum eosinophilia may be present in patients with an associated allergic component. Pulmonary function studies are of little help in the diagnosis of aspergilloma. McCarthy and Pepys⁹³ found that most patients with positive skin tests and associated allergic bronchopulmonary aspergillosis had an obstructive pattern, while some patients in these two groups and patients with negative skin tests had a restrictive pattern. The diffusing capacity was reduced in all patients. Inhalation challenge with *Aspergillus* antigen, although not routinely used, may help to distinguish those patients who are hypersensitive to *Aspergillus* and who may benefit from corticosteroid therapy.

Therapy

Treatment should be individualized for each patient. The selection of a mode of therapy should be based on the presence or absence of hemoptysis and its severity, the underlying disease, the number and size of the aspergilloma, and the presence or absence of an allergic response. Many treatment modalities have been used, but most investigators agree that, if an aspergilloma is associated with hemoptysis, cough, and sputum production, the treatment of choice is resection, provided the patient is a reasonable operative risk.^{102,105,128,129,133,162} Gerstl et al⁹⁷ performed the first surgical resection for pulmonary aspergillosis. Soltanzadeh et al¹⁶³ reported 14 patients with aspergilloma, all of whom underwent surgical resection. Three of these underwent pneumonectomy, 10 underwent lobectomy, and 1 underwent segmental resection. One patient died due to congestive heart failure seven days after the pneumonectomy, and 1 had a persistent air leak following the lobectomy, which responded to prolonged thoracostomy drainage. Follow-up evaluations of 13 patients from six months to 10 years demonstrated no recurrence of the disease. Henderson et al¹⁶⁴ reported 24 patients with aspergillosis that underwent roentgenography; in 11 cases, a typical radiographic finding was noted (a fungal mass with air crescent), in 12 cases, the nonradiographic changes were nonspecific, and in one case, the radiograph demonstrated a bulla without evidence of aspergilloma. Of these patients,

13 underwent surgical resection because of major complications or progressive disease. The postoperative mortality was 38.5% (5 patients). Death occurred in patients who had major complications, including massive hemoptysis and infection. Of the 8 survivors, 3 underwent uncomplicated lobectomies, and 5 underwent extensive and difficult resections because of dense pulmonary adherence or direct growth of the aspergilloma through and into the chest wall. Thoracoplasty was necessary for 3 patients because of poor expansion of the residual lung. Rzepecki et al⁸⁹ collected 149 cases of aspergilloma, of which 90 patients underwent surgical resection. The operative and postoperative mortality was 4%. The late mortality was 3%. In 61 cases (62%), operative procedures included pneumonectomy, extended lobectomy, simple lobectomy, bilobectomy, and polysegmentectomy (6 patients). Postoperatively, renal failure, respiratory insufficiency, and pneumonia developed in 19 patients. In 17 cases, complications included four bronchopleural fistulas, four residual air-filled spaces, three aspergillomatous pleural empyemas, two nonspecific pleural empyemas, and isolated cases of respiratory insufficiency, long-standing pleural exudates, pulmonary edema, hemorrhage, cardiac arrest, paralysis of the diaphragm, and Horner's syndrome. The overall mortality was 7%; good results were obtained in 85%, satisfactory results in 5%, and poor results in 3%. Kilman et al¹⁶⁵ have reported an operative mortality of 7%. Robinson and McPherson,¹⁶⁶ in 1962, and Eguchi et al,¹⁶⁷ in 1971, noted a high incidence of bronchopleural fistula and pleural infection. These investigators regarded surgical resection as the treatment of choice. Karas et al¹²⁸ recommended surgical resection of all patients with aspergilloma, provided that they are reasonable operative risks, and noted that, because of the potential for massive hemoptysis, which may ensue suddenly, aspergilloma should be considered a life-threatening problem. Sarosi et al¹⁶⁸ proposed a conservative approach; however, they believed that surgical treatment was necessary in patients who subsequently have massive hemoptysis. Faulkner et al¹⁶⁹ reviewed their experience with 42 patients with aspergilloma, evaluated over a period of 22 years, to determine the need and advisability of surgical resection. Of these, 29 patients (69%) had sustained one or more episodes of gross hemoptysis; 11 underwent lobectomy, wedge resection, or cavernostomy. Five

of these 11 patients had hemoptysis preoperatively, including 1 patient with massive bleeding. One death among the 11 patients occurred; the patient was undergoing surgery for control of massive hemoptysis. Nonoperative treatment was selected in 31 patients because of chronic lung disease; 24 of these experienced 41 episodes of gross hemoptysis during an observation period of eight years. Superimposed bacterial infection usually accompanied the episodes of hemoptysis, and medical therapy with bed rest, antibiotics, and postural drainage was successful in controlling the bleeding in 40 of the 41 episodes. One patient died of massive hemoptysis. These investigators suggested that surgical resection for pulmonary aspergilloma is indicated only in patients with massive hemorrhage, and that individuals with underlying tuberculous cavities are most likely to benefit. Surgical treatment, including lobectomy, wedge resection, or segmentectomy, has been used with success in a large number of patients with localized disease.^{97,98,105,128,129,143,164,165} The operation of choice is lobectomy, but pneumonectomy and segmental resection is necessary in some cases.^{49,98} The operative mortality and morbidity depends on patient selection and has been minimal with proper patient selection. The overall mortality rate in 188 reported cases of surgical resection was approximately 7%.^{89,98,105} The most frequently encountered complications have been bronchopleural fistula and pleural infection.^{98,164,167,170,171} Extrapleural thoracoplasty, occasionally combined with localized instillation of amphotericin B, has frequently been successful in eliminating the pleural infection.^{105,165,172} A conservative approach, including medical therapy or limited surgical intervention, should be applied in patients with multiple aspergillomas. Pecora and Toll,¹⁷² however, have advocated surgery in selected cases of bilateral aspergilloma. Saliba et al¹⁷¹ suggested that presurgical treatment with amphotericin B may reduce the frequently encountered complications of bronchopleural fistula and pleural infection.

Various drugs with different routes of administration or a combination of medical and limited surgical therapy have been used to treat pulmonary aspergilloma, particularly in patients in whom the pulmonary or cardiac status has precluded surgical resection.¹²¹ Amphotericin B alone has been shown to be ineffective for aspergilloma.^{123,173} However, Reddy et al,¹²¹ after treating 8 patients with amphotericin B, con-

cluded that this drug has a favorable influence on the course of the disease by altering the mortality. Despite these observations, treatment with amphotericin B alone has not proved helpful,^{101,129,173} and according to the American Thoracic Society, amphotericin B plays no role in the treatment of aspergilloma.¹⁷⁴

Henderson and Pearson¹⁶² administered the antifungal agent, natamycin, either by inhalation or intrabronchial institution to 3 patients who then underwent evacuation of the cavity containing the aspergilloma through a small thoracotomy. This was followed by direct irrigation of the cavity with natamycin. This therapeutic approach resulted in relief of the hemoptysis and cure of the aspergilloma. These investigators stated that this approach is simple, effective, free of complications, and practicable. Ramirez¹⁷⁵ described a different approach in which, through a semi-permanent catheter, 1% or 2% sodium iodide and amphotericin B were instilled endobronchially; this proved effective in all 3 patients treated. Ikemoto¹⁷⁶ reported a similar technique in one patient. Adelson and Malcolm⁸³ and Aslam et al¹⁷⁷ used a percutaneous approach for instillation of sodium iodide and amphotericin B.

Hargis et al¹⁷⁸ described 6 patients with symptomatic pulmonary aspergilloma, whom they treated with percutaneous instillation of intracavitary amphotericin B. Four patients who received the full course of amphotericin B improved, 1 patient did not tolerate amphotericin B, and the other failed to respond. These investigators concluded that this mode of therapy is indicated in patients with persistent fever, weight loss, a worsening radiographic picture, repeated positive sputum cultures for *Aspergillus* and *Aspergillus* precipitins, and those who are inoperable. Cavernostomy with removal of the fungus ball, followed by thoracoplasty, has been successfully used in poor-risk surgical patients.¹⁶⁹ Clotrimazole has been reported to be ineffective for treatment of aspergilloma.^{179,180}

Some patients with aspergilloma may have systemic symptoms, including fever, weight loss, malaise, and cough productive of large amounts of sputum.^{42,93,106,127} It is believed that these symptoms are due to *Aspergillus* sensitization, and, according to Ein et al,¹⁸¹ such patients may have the complete clinical picture of allergic bronchopulmonary aspergillosis. Davies and Somner¹⁰⁶ treated 2 such patients with corticosteroids, which produced improvement in systemic

symptoms, although the aspergilloma remained. Some investigators have suggested that corticosteroids are capable of promoting fungal growth in man, and there is some risk that an aspergilloma may progress to invasive pulmonary disease.^{71,90,119,182,183} Israel and Ostrow¹⁰⁷ observed that 7 of their patients were receiving corticosteroids before the development of aspergilloma. Because of severe dyspnea, corticosteroids were continued in 3 patients; they did not demonstrate evidence of exacerbation. The investigators concluded that it was not certain that corticosteroid therapy was responsible for aspergilloma or its progression in their patients. The prognosis of patients with aspergilloma depends on the nature and severity of the underlying disease. The treatment of an uncomplicated aspergilloma remains controversial.

Atul C. Mehta, M.D.
Department of Pulmonary Disease
The Cleveland Clinic Foundation
9500 Euclid Ave.
Cleveland OH 44106

References

1. Ramazzini B. *De Morbus Artificum Diatriba*. Chicago, University of Chicago Press, 1940.
2. Micheli PA. *Nova Plantarum Genera Juxta Tournefortii Methodum Disposita*. Florence, 1729, p 234.
3. Mayer AC, Emmert L. Vershimmelung in Lebenden Körper. *Dtsch Arch Anat Physiol (Meckel)* 1815; 1:310.
4. Hinson KFW, Moon AJ, Plummer NS. Broncho-pulmonary aspergillosis: a review and report of eight new cases. *Thorax* 1952; 7:317-333.
5. Bennett JH. On the parasitic vegetable structures found growing in living animals. *Trans R Soc Edinburg* 1842.
6. Sluyter FT. *De Vegetabilibus Organismi Animalis Parasitis ac de Novo Epiphyto in Pityriasi Versicolore Obvio*. Berolini, G Schade, 1847.
7. Virchow R. Beiträge zur Lehre von den beim Menschen vorkommenden pflanzlichen Parasiten. *Virchows Arch Pathol Anat* 1856; 9:557.
8. Friedreich N. Fall von *Pneumonomycosis aspergillina*. *Virchows Arch Pathol Anat* 1856; 10: 510
9. Cohnheim J. Zwei Fälle von Mycosis der Lungen. *Virchows Arch Pathol Anat* 1865; 33:157.
10. Osler W. *Aspergillus* from the lung. *Trans Pathol Soc (Phil)* 1887; 13:108.
11. Wheaton SW. Case primarily of tubercle, in which a fungus (*Aspergillus*) grew in the bronchi and lung, simulating actinomycosis. *Trans Pathol Soc (Lond)* 1890; 41:34.
12. Dieulafoy G, Ghanthemmes A, Widai GFI. Une pseudo tub-

- erculose mycosique. Congress Internationale de Berlin, Gaz Hop Paris 1890; 63:821.
13. Rénon L. Recherches cliniques et expérimentales sur la pseudo-tuberculose aspergillaire (thesis). Paris (no. 89), 1893. Gaz Hebd Med Chir 1895; 32:542.
 14. Rénon L. Étude sur l'aspergillose chez les animaux et chez l'homme. Paris, Masson et cie, 1897.
 15. Boyce R. Remarks upon a case of aspergillar pulmonomycosi. J Path Bact 1892; 1:163.
 16. Arkle CJ, Hinds F. A case of pneumonumycosis. Trans Path Soc (Lond) 1896; 47:8-13.
 17. Steele AE. Infection with *Aspergillus versicolor*. Boston Med Surg J 1926; 195:536-538.
 18. Holden GW. A case of primary pulmonary aspergillosis. NY Med J 1915; 102:479.
 19. Bethune N, Moffatt W. Experimental pulmonary *Aspergillus niger*: superimposition of this fungus on primary pulmonary tuberculosis. J Thorac Surg 1933; 3:86-98.
 20. Wahl EF. Primary pulmonary aspergillosis. JAMA 1928; 91:200.
 21. Raether F. Über Pneumonumykosis aspergillina. Leipzig, Lehmann E, 1912.
 22. Kleberger K. *Aspergillus fumigatus* in lungs in influenza. Deutsche Med Wchnschr 1920; 46:1170.
 23. Kaufmann E. Lehrbuch der speziellen. Pathol Anatomie. Berlin, 8th ed, vol 1, 1922.
 24. Cleland JB. Aspergillosis of the pleura with sclerotium formation. Med J Aust 1924; 1:634-635.
 25. Barlow D. Aspergillosis complicating pulmonary tuberculosis. Proc R Soc Med 1954; 47:877.
 26. Golebiowski AK. Pleural aspergillosis following resection of pulmonary tuberculosis. Tubercle 1958; 39:111-112.
 27. Sochocky S. Infection of pneumonectomy space with *Aspergillus fumigatus* treated by "nystatin." Dis Chest 1959; 36:554-556.
 28. v Leeuwen WS, Bren Z, Kremer W, Varekamp H. On the significance of small spored types of aspergilli in etiology of bronchial asthma. Ztschr Immunitätsforsch 1925; 44:1.
 29. Hammerman KJ, Sarosi GA, Tosh FE. Amphotericin B in the treatment of saprophytic forms of pulmonary aspergillosis. Am Rev Resp Dis 1974; 109:57-62.
 30. Brenton HS. Asthma due to a mold—*Aspergillus fumigatus*. JAMA 1930; 95:189-191.
 31. Flood CA. Observations on sensitivity to dust and fungi in patients with asthma. JAMA 1931; 96:2094-2096.
 32. Brown GT. Sensitization to fungi. Ann Intern Med 1932; 6:655-671.
 33. Feinberg SM. Progress in asthma: literature for 1934-1935. J Allergy 1936; 7:268-294.
 34. Campbell MJ, Clayton YM. Bronchopulmonary aspergillosis. A correlation of the clinical and laboratory findings in 272 patients investigated for bronchopulmonary aspergillosis. Am Rev Resp Dis 1964; 89:186-196.
 35. Henderson AH. Allergic aspergillosis: review of 32 cases. Thorax 1968; 23:501-512.
 36. Pepys J, Riddell RW, Citron KM, Clayton YM, Short EI. Clinical and immunological significance of *Aspergillus fumigatus* in the sputum. Am Rev Resp Dis 1959; 80:167-180.
 37. Longbottom JL, Pepys J, Clive FT. Diagnostic and immunologic significance of antigens and C-substance in *Aspergillus fumigatus*. J Pathol Bacteriol 1964; 88:141-151.
 38. Pepys J. Pulmonary hypersensitivity disease due to inhaled organic antigens. Ann Intern Med 1966; 64:943-947.
 39. Patterson R, Golbert TM. Hypersensitivity disease of the lung. Univ Mich Med Cent J 1968; 34:8-11.
 40. Villar TG, Pimentel JC. Personal experience with pulmonary aspergillomas. Bull Int Un Tuberc 1970; 43:117-118.
 41. Leon-Kinderberg M, Parat M, Netter H. Tumeur mycosique du poumon (aspergillose pulmonaire primitive pseudo-cancéreuse). Press Med 1936; 44:1843-1837.
 42. Dèvé F. Une nouvelle forme anatomo-radiologique de mycose pulmonaire primitive. Le mega-mycetome intrabronchectasique. Arch Med Chir de L'app Respir 1938; 13:337-361.
 43. Metras H, Thomas P. "L'image en grelot" en radiologie pulmonaire. Press Med 1946; 54:644-645.
 44. Monod O, Pesle GD, Labeguerie M. L'aspergillome bronchectasiant. J Franc Med et Chir Thorac 1952; 6:229-244.
 45. Levin EJ. Pulmonary intracavitary fungus ball. Radiology 1956; 66:9-16.
 46. Vellios F, Crawford AS, Gatzimos CD, Haynes E. Bronchial aspergillosis occurring as an intracavitary "fungus ball." Am J Clin Pathol 1957; 27:68-75.
 47. Foushee JWS, Norris FG. Pulmonary aspergillosis: a case report. J Thorac Surg 1958; 35:542-548.
 48. Orie NGM, DeVries GA, Kikstra A. Growth of *Aspergillus* in the human lung. Aspergilloma and aspergillosis. Am Rev Resp Dis 1960; 82:649-662.
 49. Villar TG, Pimentel JC, Costa MFE. The tumour-like forms of aspergillosis. A report of five new cases and a review of the Portuguese literature of the lung (pulmonary aspergilloma). Thorax 1962; 17:22-38.
 50. Vantrappen G, Simons C, Van De Woestijne KP, Gyselen A. Intracavitary and intrabronchial fungus masses. Dis Chest 1959; 35:528-532.
 51. Goldberg B. Radiological appearances in pulmonary aspergillosis. Clin Radiol 1962; 13:106-114.
 52. Macartney JN. Pulmonary aspergillosis: a review and description of three new cases. Thorax 1964; 19:287-297.
 53. Pepys J. Immunopathology of allergic lung disease. Clin Allergy 1973; 3:1-22.
 54. Schneider LV. Primary aspergillosis of lungs. Am Rev Tuberc 1930; 22:267-270.
 55. Cannon GD. Secondary aspergillosis (*Aspergillus niger*) superimposed upon bronchiectosis: report of a case. J Thorac Surg 1935; 4:533-535.
 56. Stolon AJ. Primary broncho-pulmonary aspergillosis. J Med Soc NJ 1939; 36:484-485.
 57. Rubin EH. Diseases of the Chest. Philadelphia, WB Saunders, 1947, p 478.
 58. Davidson M. A Practical Manual of Diseases of the Chest. London, Oxford University Press, 3rd ed, 1948.
 59. Coe GC. Primary bronchopulmonary aspergillosis: an occupational disease. Ann Intern Med 1945; 23:423-425.
 60. Riddell RW, Clayton YM. Pulmonary mycoses occurring in Britain. Br J Tuberc 1958; 52:34-44.
 61. Hunter D, Perry KMA. Bronchiolitis resulting from handling of bagasse. Br J Ind Med 1946; 3:64-74.
 62. Stallybrass FC. A study of *Aspergillus* spores in the atmosphere of a modern mill. Br J Ind Med 1961; 18:41-46.
 63. Zimmerman RA, Miller WT. Pulmonary aspergillosis. AJR 1970; 109:505-515.
 64. Peer ET. Case of aspergillosis treated with amphotericin B. Dis Chest 1960; 38:222-230.
 65. Sochocky S. Pulmonary aspergillosis. SD J Med 1972; 25:19-25.
 66. Conen PE, Walker GR, Turner JA, Field P. Invasive primary pulmonary aspergillosis of the lungs with cerebral metastasis and complete recovery. Dis Chest 1962; 42:88-94.
 67. Slavin RG, Stanczyk DJ, Lonigro AJ, Broun GO Sr. Allergic bronchopulmonary aspergillosis: a North American rarity.

- Clinical and immunological characteristics. *Am J Med* 1969; 47:306-313.
68. Taksdal S, Omland T. Pulmonary aspergilloma. Report of a case treated by surgery. *Acta Chir Scand* 1967; 133:336-342.
 69. Mahgoub ES, El Hassan AM. Pulmonary aspergillosis caused by *Aspergillus flavus*. *Thorax* 1972; 27:33-37.
 70. Gerber J, Chomicki J, Brandsberg JW, Jones R, Hammerman KJ. Pulmonary aspergillosis caused by *Aspergillus fischeri* var. *spinosus*: report of a case and value of serological studies. *Am J Clin Pathol* 1973; 60:861-866.
 71. Kennedy WP, Milne LJ, Blyth W, Crompton GK. Two unusual organisms, *Aspergillus terreus* and *Metschnikowia pulcherrima* associated with the lung disease of ankylosing spondylitis. *Thorax* 1972; 27:604-610.
 72. Young RC, Bennett JE, Vogel CL, Carbone PP, Devita VT. Aspergillosis: the spectrum of the disease in 98 patients. *Medicine* 1970; 49:147-173.
 73. Sawkar LA, Dickerman JM, Esom HF. Primary pulmonary aspergillosis: a case report. *NC Med J* 1972; 33:776-778.
 74. O'Neill RP, Penman RW. Aspergillosis: a review and case report. *South Med J* 1971; 64:392-396.
 75. McCarthy DS, Pepys J. Allergic bronchopulmonary aspergillosis, clinical immunology. 1. Clinical features. *Clin Allergy* 1971; 1:261.
 76. McCarthy DS, Pepys J. Allergic bronchopulmonary aspergillosis, clinical immunology. 2. Skin, and bronchial test. *Clin Allergy* 1971; 1:415.
 77. Johnson DH. Pulmonary aspergilloma. *Br J Clin Pract* 1977; 31:207-216, 221.
 78. Gorske KJ, Fleming RJ. Mycetoma formation in cavitary pulmonary sarcoidosis. *Radiology* 1970; 95:279-285.
 79. Putnam JS, Harper WK, Greene JF Jr, Nelson KG, Zurek RC. *Coccidioides immitis*, a rare cause of pulmonary mycetoma. *Am Rev Resp Dis* 1975; 112:733-738.
 80. Ramsay GC, Meyer RD. Cavitary fungus disease of the lungs. *Radiology* 1973; 109:29-32.
 81. Craddock DR, McDonald PJ. Pulmonary mycetoma and its surgical management. *Med J Aust* 1972; 2:1477-1480.
 82. Bardana EJ Jr. The clinical spectrum of aspergillosis—part 2: classification and description of saprophytic, allergic, and invasive variants of human disease. *CRC Crit Rev Clin Lab Sci* 1981; 13:85-159.
 83. Adelson HT, Malcolm JA. Endocavitary treatment of pulmonary mycetomas. *Am Rev Respir Dis* 1968; 98:87-92.
 84. Rosen P, Adelson HT, Burleigh E. Bronchiectasis complicated by the presence of *Monosporium apiospermum* and *Aspergillus fumigatus*. *Am J Clin Pathol* 1969; 52:182-187.
 85. Nowicki J, Krakówaka P, Piekarniak K, Gowdzinski M. Surgical treatment of pulmonary aspergilloma. *Pol Med J* 1969; 8:594-600.
 86. Macpherson P. Pulmonary aspergillosis in Argyll. *Br J Dis Chest* 1965; 59:148-157.
 87. Henderson AH, English MP, Vecht RJ. Pulmonary aspergillosis: a survey of its occurrence in patients with chronic lung disease and a discussion of the significance of the diagnostic tests. *Thorax* 1968; 23:513-518.
 88. Ekelmans GA. Longaspergillose pulmonary aspergillosis (thesis). Utrecht, 1963.
 89. Rzepecki W, Wójcik B, Karaś A. Pulmonary aspergilloma in Poland and its surgical treatment: results of an inquiry from 18 centers. *Pol Med J* 1968; 7:643-652.
 90. Minárik L, Manych J, Votrubová V, et al. Incidence rate of pulmonary aspergillosis in the High Tatra Mountains Sanatoria for tuberculosis and respiratory disease of adults. *Mykosen* 1970; 13:607-615.
 91. *Aspergillus* in persistent lung cavities after tuberculosis. A report from the Research Committee of the British Tuberculosis Association. *Tubercle* 1968; 49:1-11.
 92. Aspergilloma and residual tuberculous cavities—the results of a resurvey. *Tubercle* 1970; 51:227-245.
 93. McCarthy DS, Pepys J. Pulmonary aspergilloma: clinical immunology. *Clin Allergy* 1973; 3:57-70.
 94. Rangaswamy V, Srinivasan V, Janakavalli. *Aspergillus* infection in tubercular cavities. *Indian J Chest Dis* 1972; 14:55-60.
 95. Kahanpää A. Bronchopulmonary occurrence of fungi in adults especially according to cultivation material. *Acta Pathol Microbiol Scand [B]* 1972; 227:1-147.
 96. Hilvering C, Stevens EA, Orie NG. Fever in *Aspergillus* mycetoma. *Thorax* 1970; 25:19-24.
 97. Gerstl B, Weidman WH, Newmann AV. Pulmonary aspergillosis: report of two cases. *Ann Intern Med* 1948; 28:662-671.
 98. Solit RW, McKeown JJ Jr, Smullens S, Fraimow W. The surgical implications of intra-cavitary mycetoma (fungus balls) *J Thorac Cardiovasc Surg* 1971; 62:411-422.
 99. Ikemoto H. Pulmonary aspergilloma or intracavitary fungus ball: report of 5 cases. *Sabouraudia* 1964; 3:167.
 100. Freundlich IM, Israel HL. Pulmonary aspergillosis. *Clin Radiol* 1964; 24:248-253.
 101. Varkey B, Rose HD. Pulmonary aspergilloma: a rational approach to treatment. *Am J Med* 1976; 61:626-631.
 102. Villar TG, Pimentel JC, Avila R. Some aspects of pulmonary aspergilloma in Portugal. *Dis Chest* 1967; 51:402-405.
 103. Riley EA, Tennenbaum J. Pulmonary aspergilloma or intracavitary fungus ball. Report of five cases. *Ann Intern Med* 1962; 56:896-910.
 104. Patterson R, Rosenberg M, Roberts M. Evidence that *Aspergillus fumigatus* growing in the airway of a man can be a potent stimulus of specific and nonspecific IgE formation. *Am J Med* 1977; 63:257-262.
 105. Laustela E. Pulmonary aspergilloma: report of eight cases treated by surgery. *Scand J Respir Dis* 1969; 50:309-313.
 106. Davies D, Somner AR. Pulmonary aspergillomas treated with corticosteroids. *Thorax* 1972; 27:156-162.
 107. Israel HL, Ostrow A. Sarcoidosis and aspergilloma. *Am J Med* 1969; 47:243-250.
 108. Fougner K, Gjone E. Pulmonary aspergilloma in a case of Boeck's sarcoidosis. *Nord Med* 1958; 59:303-305.
 109. Monod O. [Our experience in surgical treatment of pleuropulmonary aspergilloma.] *Rev Tuberc Pneumol* 1971; 35:449-460. (Fre)
 110. Garvey J, Crastnopol P, Weisz D, Khan F. The surgical treatment of pulmonary aspergillomas. *J Thorac Cardiovasc Surg* 1977; 74:542-547.
 111. Garvey J, Crastnopol P, Weisz D, Wisoff G. Surgical treatment of pulmonary aspergillomas. *NY State J Med* 1978; 78:1722-1725.
 112. Hunt W III, Broders AC Jr, Stinson JC, Carabasi RJ. Primary pulmonary aspergillosis with invasion of the mediastinal contents and lymph nodes. *Am Rev Resp Dis* 1961; 83:886-890.
 113. Montes M. Pathologic study of a case of primary pulmonary aspergillosis. *Am Rev Resp Dis* 1963; 87:409-415.
 114. Sawasaki H, Horie K, Naito Y, Watabe S, Tajima G. Experimental pulmonary aspergilloma. *Mycopathologia* 1967; 32:265-274.
 115. Symmers WSC. Histopathology of aspergillosis of the res-

- piratory system. [In] de Haller R, Suter F, eds. *Aspergillosis and Farmer's Lung in Man and Animal*. Bern, Huber, 1974, W3DA266, 1971a, pp 75-78.
116. Pimentel JC. Pulmonary calcification in tumor-like form of pulmonary aspergillosis: pulmonary aspergilloma. *Am Rev Resp Dis* 1966; **94**:208-216.
 117. Nime FA, Hutchins GM. Oxalosis caused by *Aspergillus* infection. *Johns Hopkins Med J* 1973; **133**:183-194.
 118. Kurrein F, Green GH, Rowles SL. Localized deposition of calcium oxalate around pulmonary *Aspergillus niger* fungus ball. *Am J Clin Pathol* 1957; **64**:566-563.
 119. Degott C, Potet F, Werner P, Lesobre R. [Diffuse pulmonary aspergillosis occurring 4 years after the excision of aspergilloma.] *Ann Med Interne (Paris)* 1973; **124**: 135-140. (Fre)
 120. Bruno MS, Ober WB. Nodular lesions within lung cavity. *NY State J Med* 1973; **73**:768-776.
 121. Reddy PA, Christianson CS, Brasher CA, Larsh H, Sutaria M. Comparison of treated and untreated aspergilloma. An analysis of 16 cases. *Am Rev Resp Dis* 1970; **101**:928-934.
 122. Aslam PA, Eastridge CE, Hughes FA Jr. Aspergillosis of the lung, an 18-year experience. *Chest* 1971; **59**:28-32.
 123. Hammerman KJ, Christianson CS, Huntington I, Hurst GA, Zelman M, Tosh FE. Spontaneous lysis of aspergillomata. *Chest* 1973; **64**:697-699.
 124. Ikemoto H, Watanabe K. Spontaneous disintegration of *Aspergillus* fungus ball of the lung. *Jpn J Med Mycol* 1971; **12**:11.
 125. Davies D. Aspergilloma in residual pulmonary lesions: report on a study in Great Britain. *Bull Int Union, Tubercle* 1970; **43**:115-116.
 126. Reiss E, Lehmann PF. Galactomannan, antigenemia in invasive aspergillosis. *Infect Immun* 1979; **25**:357-365.
 127. Safirstein BH. Aspergilloma consequent to allergic bronchopulmonary aspergillosis. *Am Rev Resp Dis* 1973; **108**:940-943.
 128. Karas A, Hankins JR, Attar S, Miller JE, McLaughlin JS. Pulmonary aspergillosis: an analysis of 41 patients. *Ann Thorac Surg* 1976; **22**:1-7.
 129. Aspergilloma (editorial). *Lancet* 1977; **1**:637.
 130. Pesle GD, Monod O. Bronchiectasis due to aspergilloma. *Dis Chest* 1954; **25**:172-183.
 131. Irwin A. Radiology of the aspergilloma. *Clin Radiol* 1967; **18**:432-438.
 132. Hemphill RA. Mycotic lung infection. *Am J Med* 1946; **1**:708-709.
 133. Libshitz HI, Atkinson GW, Israel HL. Pleural thickening as a manifestation of *Aspergillus* superinfection. *AJR* 1974; **120**:883-886.
 134. British Tuberculosis Association report from the Research Committee. *Tubercle* 1968; **49**:1.
 135. Ray GR, Denardo GL, King GH. Localization of strontium 85 in soft tissue infected by *Aspergillus niger*. *Radiology* 1971; **101**:119-124.
 136. Adiseshan N, Oliver WA. Strontium lung scans in the diagnosis of pulmonary aspergillosis. *Am Rev Resp Dis* 1973; **108**:441-449.
 137. Adiseshan N. Radiostrontium localization in normal lungs? Occult aspergillosis versus "apparently normal" lungs. *J Nucl Med* 1973; **14**:722-723.
 138. Rawal BD, Adiseshan N. Mechanism of uptake of strontium isotopes in *Aspergillus* lesions. *Am Rev Resp Dis* 1976; **113**:331-335.
 139. Rohatgi PK, Simon DB, Goldstein RA, Reba RC. Strontium 87-m lung scans in pulmonary aspergillosis. *AJR* 1977; **129**:879-882.
 140. Longbottom JL, Pepys J, Clive FT. Diagnostic precipitin test in *Aspergillus* pulmonary mycetoma. *Lancet* 1964; **1**:588-590.
 141. Turner-Warwick M. Immunology of the lower respiratory tract. *Clin Allergy* 1973; **3**(suppl):653-656.
 142. Avila R. Immunological study of pulmonary aspergilloma. *Thorax* 1968; **23**:144-152.
 143. Batten J. Clinical aspects of *Aspergillus* infection in man. [In] De Heller R, Suter F, eds. *Aspergillosis and Farmer's Lung in Man and Animal*. Bern, Huber, 1974, W3DA266, 1971a, pp 61-68.
 144. Krakówaka P, Halweg H, Podsiadlo B. Mycological and serological studies in the diagnosis of various forms of pulmonary aspergillosis. *Scand J Resp Dis* 1978; **102** (suppl): 213-216.
 145. Philpot CM, MacKenzie DWR. A comparison of *Aspergillus fumigatus* antigens by counterimmunoelectrophoresis. *Mycopathologia* 1976; **58**:19-20.
 146. Torpoco JO, Yousuffuddin M, Pate JW. Aspergilloma within a malignant pulmonary cavity. *Chest* 1976; **69**:561-563.
 147. Pulmonary mycetoma. *Lancet* 1968; **2**:439-441.
 148. North ML, Miech G, Roegel E, Witz JP, Waltz R. Anti-*Aspergillus fumigatus* serum precipitins before and after surgical and medical treatment. [In] De Heller R, Suter F, eds. *Aspergillosis and Farmer's Lung in Man and Animal*. Bern, Huber, 1974, W3DA266, 1971a, pp 124-126.
 149. Koneman EW, Truell JE. Diagnosis of pulmonary fungous infections. *Geriatrics* 1974; **29**:99-106.
 150. Halweg H, Cizek J, Krakówaka P. The reversal of serological reactions in patients with pulmonary and pleural aspergillosis after treatment. *Tubercle* 1968; **49**:404-409.
 151. Bardana EJ Jr, Gerber JD, Craig S, Cianciulli FD. The general and specific humoral immune response to pulmonary aspergillosis. *Am Rev Resp Dis* 1975; **112**:799-805.
 152. Jacoby B, Longbottom JL, Pepys J. The uptake of *Aspergillus fumigatus* protein by serum IgG antibody from patients with pulmonary aspergillosis. *Clin Allergy* 1977; **7**:117-125.
 153. Bardana EJ Jr. Measurement of humoral antibodies to aspergilli. *Ann NY Acad Sci* 1974; **221**:64-75.
 154. Pepys J. Hypersensitivity disease of the lungs due to fungi and organic dust. *Monogr Allergy* **4**:1, 1969.
 155. Assem ES, Turner-Warwick M. Cytophilic antibodies in bronchopulmonary aspergilloma and cryptogenic pulmonary eosinophilia. *Clin Exp Immunol* 1976; **26**:67-77.
 156. Stevens EAM, Hilvering C, Orie NGM. Inhalation experiments with extracts of *Aspergillus fumigatus* on patients with allergic aspergillosis and aspergilloma. *Thorax* 1970; **25**:11-18.
 157. Haslam P, Lukoszek A, Longbottom JL, Turner-Warwick M. Lymphocyte sensitization to *Aspergillus fumigatus* antigens in pulmonary diseases in man. *Clin Allergy* 1976; **6**:277-291.
 158. Goldstein RA. Cellular immune responses in aspergillosis. *J Allergy Clin Immunol* 1978; **61**:229-230.
 159. Forman SR, Fink JN, Moore VL, Wange J, Patterson R. Humoral and cellular immune responses in *Aspergillus fumigatus* pulmonary disease. *J Allergy Clin Immunol* 1978; **62**:131-136.
 160. Genoe GA, Morello JA, Fennessy JJ. The diagnosis of pulmonary aspergillosis by the bronchial brushing technique. *Radiology* 1972; **102**:51-55.
 161. George RB, Jenkinson SG, Light RW. Fiberoptic bronchoscopy in the diagnosis of pulmonary fungal and nocardial infections. *Chest* 1978; **73**:33-36.
 162. Henderson AH, Pearson JE. Treatment of bronchopul-

- monary aspergillosis with observations on the use of nystatin. *Thorax* 1968; **23**:519-523.
163. Soltanzadeh H, Wychulis AR, Sadr F, Bolanowski PJ, Naville WE. Surgical treatment of pulmonary aspergilloma. *Ann Surg* 1977; **186**:13-16.
164. Henderson RD, Deslaurier J, Ritcey EL, Delarue NC, Pearson FG. Surgery in pulmonary aspergillosis. *J Thorac Cardiovasc Surg* 1975; **70**:1088-1094.
165. Kilman JW, Ahn C, Andrews NC, Klassen K. Surgery for pulmonary aspergillosis. *J Thorac Cardiovasc Surg* 1969; **57**:642-647.
166. Robinson CL, McPherson AR. Bronchopulmonary aspergilloma. *Can J Surg* 1962; **5**:411-417.
167. Eguchi S, Endo S, Sakashita I, Terashima M, Asano KI, Yanagida H. Surgery in the treatment of pulmonary aspergillosis. *Br J Dis Chest* 1971; **65**:111-118.
168. Sarosi GA, Silberfarb PM, Saliba NA, Huggin PM, Tosh FE. Aspergilloma occurring in blastomycotic cavities. *Am Rev Resp Dis* 1971; **104**:581-584.
169. Faulkner SL, Vernon R, Brown PP, Fisher RD, Bender H Jr. Hemoptysis and pulmonary aspergilloma, operative versus nonoperative treatment. *Ann Thorac Surg* 1978; **25**:389-392.
170. Belcher JR, Plummer NS. Surgery in broncho-pulmonary aspergillosis. *Br J Dis Chest* 1960; **54**:335-341.
171. Saliba A, Pacini L, Beatty OA. Intracavitary fungus balls in pulmonary aspergillosis. *Br J Dis Chest* 1961; **55**:65-71.
172. Pecora DV, Toll MW. Pulmonary resection for localized aspergillosis. *N Engl J Med* 1960; **263**:785-787.
173. Hammerman KJ, Sarosi GA, Tosh FE. Amphotericin B in the treatment of saprophytic forms of pulmonary aspergillosis. *Am Rev Resp Dis* 1974; **109**:57-62.
174. American Thoracic Society, Medical Section of the American Lung Association. Treatment of fungal diseases. *Am Rev Resp Dis* 1979; **120**:1393-1397.
175. Ramirez ARJ. Bronchopulmonary aspergilloma. Endobronchial treatment. *N Engl J Med* 1964; **271**:1281-1285.
176. Ikemoto H. Treatment of pulmonary aspergilloma with amphotericin B. *Arch Intern Med* 1965; **115**:598-601.
177. Aslam PA, Larkin J, Eastridge CE, Hughes FA Jr. Endocavitary infusion through percutaneous endobronchial catheter. *Chest* 1970; **57**:94-96.
178. Hargis JL, Bone RC, Stewart J, Rector N, Hiller FC. Intracavitary amphotericin B in the treatment of symptomatic pulmonary aspergillomas. *Am J Med* 1980; **68**:389-394.
179. Freis A. Clinical investigation of clotrimazole in aspergillosis. [In] de Heller R, Suter F, eds. *Aspergillosis and Farmer's Lung in Man and Animal*. Bern, Huber, 1974, W3DA266, 1971a, pp 131-135.
180. Crompton GK, Milne LJ. Treatment of bronchopulmonary aspergillosis with clotrimazole. *Br J Dis Chest* 1973; **67**:301-307.
181. Ein ME, Wallace RJ Jr, Williams TW Jr. Allergic bronchopulmonary aspergillosis-like syndrome consequent to aspergilloma. *Am Rev Resp Dis* 1979; **119**:811-820.
182. Leggat PO, De Kretser DM. *Aspergillus* pneumonia in association with an aspergilloma. *Br J Dis Chest* 1968; **62**:147-150.
183. Strelling MK, Rhaney K, Simmons DA, Thomson J. Fatal acute pulmonary aspergillosis in two children of one family. *Arch Dis Child* 1966; **41**:34-43.