

Cryptosporidial enteritis in a homosexual male with an acquired immunodeficiency syndrome

Robert E. Petras, M.D.¹
William D. Carey, M.D.²
Alfonso Alanis, M.D.³

Enteritis associated with *Cryptosporidium* sp is described in a homosexual male with an acquired immunodeficiency syndrome.

Index terms: Cryptosporidiosis • Immunity, acquired immunodeficiency syndrome (AIDS)

Cleve Clin Q 50:41-45, Spring 1983

Infection in man by *Cryptosporidium* sp is an extremely unusual form of zoonosis.¹ The organism has been identified in approximately 12 different host animals² and has recently been implicated as an important cause of diarrhea in both animals^{1, 3-6} and man.^{1, 7-17} Of the 24 human cases reported, 16 occurred in previously healthy adults and were usually related to sporadic outbreaks of cryptosporidial enteritis in calves. Eight cases occurred in immunodeficient patients² who had been treated with chemotherapeutic agents.

To increase awareness of this unusual zoonosis as a cause of diarrhea, we present a case of cryptosporidial enteritis in a homosexual male with an acquired immunodeficiency syndrome.

Case report

A 38-year-old white male homosexual was well until 15 months before admission when proctitis and a perirectal abscess developed secondary to infection with *Entamoeba histolytica*. Soon after successful treatment with metronidazole, he complained

of fatigue, intermittent colds with fever, chills, night sweats, and a cough. Nine months later, profuse, watery, nonbloody diarrhea developed, with up to 15 stools per day associated with a 40-pound weight loss. His physical examination was unremarkable. Diarrhea averaged 1110 cc/day in volume (normal, ≤ 200 cc) with 9.7 g/day fat (normal, ≤ 7.0 g). Stool was negative for phenolphthalein and was nonosmolar (stool sodium, 122 mEq/L; potassium, 17 mEq/L; and osmolality, 346 mOsm). Multiple stool cultures were negative for *Shigella* sp, *Yersinia* sp, *Salmonella* sp, and *Clostridium difficile*. Stool volumes decreased markedly on fasting. Serum gastrin was 154 pg/ml. Sweat chloride test results were within normal limits.

Results of other studies included a cytomegalovirus serum titer of 1:128, positive serology for hepatitis-B surface antigen, white blood cell count (WBC) of 3000 cells/mm³ with 60% polysegmented neutrophils, 20% bands, and 10% lymphocytes. Hemoglobin was 8.8 g/dl, and the platelet count, 140,000/mm³. Serum IgG and IgM levels were within normal limits whereas serum IgA was slightly increased at 505 mg/dl (normal, up to 490 mg/dl). He manifested cutaneous anergy to a skin test panel consisting of purified protein derivative, *Monilia*, *Trichophyton*, Varidase and mumps. Lymphocyte transformations with the use of phytohemagglutinin, pokeweed mitogen, and concanavalin A performed twice, 16 days apart, were markedly reduced (Table). The following were either within normal limits or negative: antinuclear antibody, rheumatoid factor, upper gastrointestinal tract endoscopy, colonoscopy, abdominal and head CT scans, chest radiograph, bone marrow differential, and stool specimen for ova and parasites.

Table. Results of lymphocyte transformation tests

Mitogen	Counts per minute		
	Original test	Repeat test	Lower limit of normal
Phytohemagglutinin	11,508	18,617	56,280
Pokeweed mitogen	3,379	2,241	11,245
Concanavalin A	1,496	3,262	35,109

¹ Department of Pathology.

² Department of Gastroenterology.

³ Department of Infectious Disease.

Submitted for publication in November 1982; accepted in December 1982.

Cryptosporidium organisms were found on the biopsy specimen. Cytomegalovirus was subsequently identified in the urine. Routine blood cultures were negative. The patient was placed on successive trials of metronidazole and quinacrine. The diarrhea subsided only to return accompanied by a productive cough, fever, and dyspnea. Oral candidiasis was present and a chest radiograph revealed a new left lower lobe infiltrate. An open lung biopsy specimen demonstrated *Pneumocystis* pneumonitis. Culture obtained from the lung grew cytomegalovirus. The patient was treated with ketoconazole, sulfamethoxazole (Bactrim), vancomycin, tobramycin, erythromycin, 6 alpha-methylprednisolone (Solu-Medrol), and later carbenicillin. Despite therapy, his pulmonary status continued to deteriorate and he died after two months of hospitalization.

At autopsy a severe, bilateral pneumonitis secondary to cytomegalovirus, *Pneumocystis*, and *Pseudomonas aeruginosa* was found. In addition, cytomegalovirus was cultured from the liver, gallbladder, and lungs. Cytomegalovirus inclusions were identified histologically in the lungs, gallbladder, and throughout the gastrointestinal tract. *Cryptosporidium* organisms, however, were not identified on postmortem sections of the gastrointestinal tract.

Methods and materials

Small bowel biopsy specimen was obtained by Rubin tube. Specimens were fixed in both zinc-substituted Zenker's and buffered formalin. Routine paraffin-embedded sections of 4 μ thickness were stained with hematoxylin and eosin. For electron microscopy, tissue was salvaged from the formalin-fixed paraffin blocks and processed as follows: deparaffinization in xylol, graded alcohols to 50%, postfixation in osmium tetroxide, graded alcohols to 100%, and embedment in Spurr epoxy. Thin sections cut at 600–900 Å were stained with uranyl acetate and lead citrate and examined with a Philips 400 electron microscope.

Results

Examination of the small bowel biopsy specimen by light microscopy revealed moderate villous

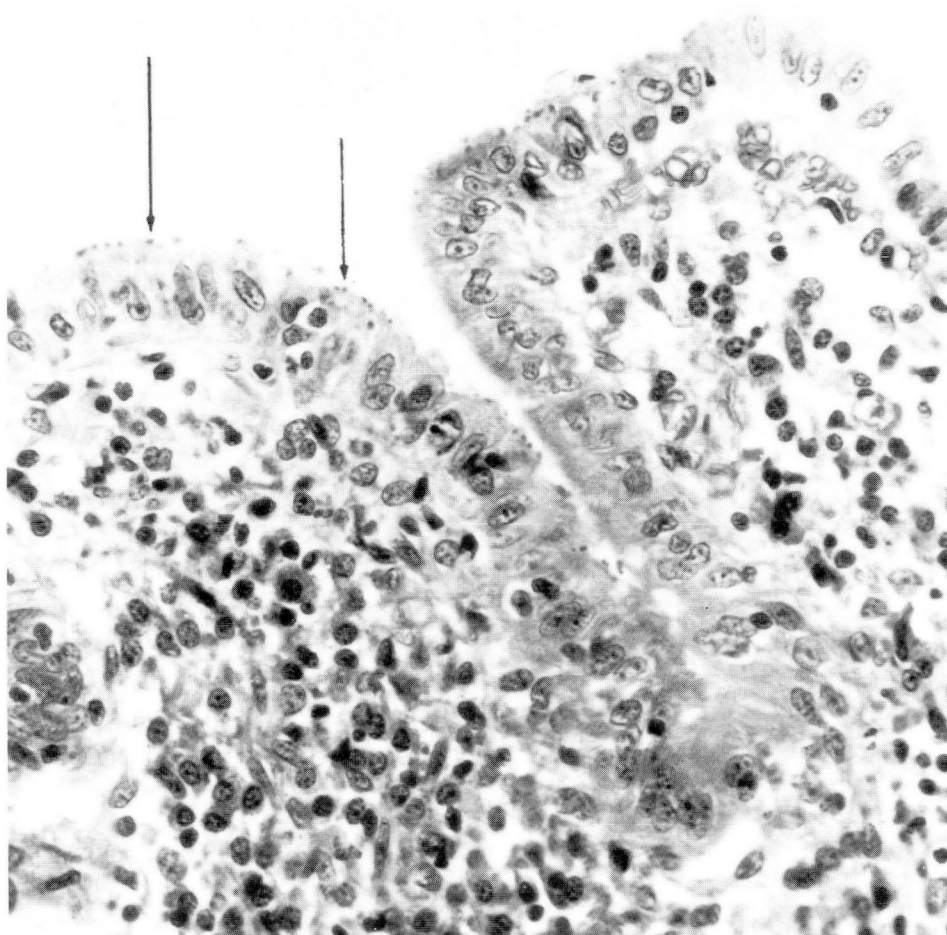

Figure 1. Small bowel biopsy specimen exhibiting shortened villi and increased inflammatory cell infiltrate throughout the mucosa. *Cryptosporidium* organisms appear as tiny dots (arrows) on the microvillous border (hematoxylin and eosin $\times 200$).

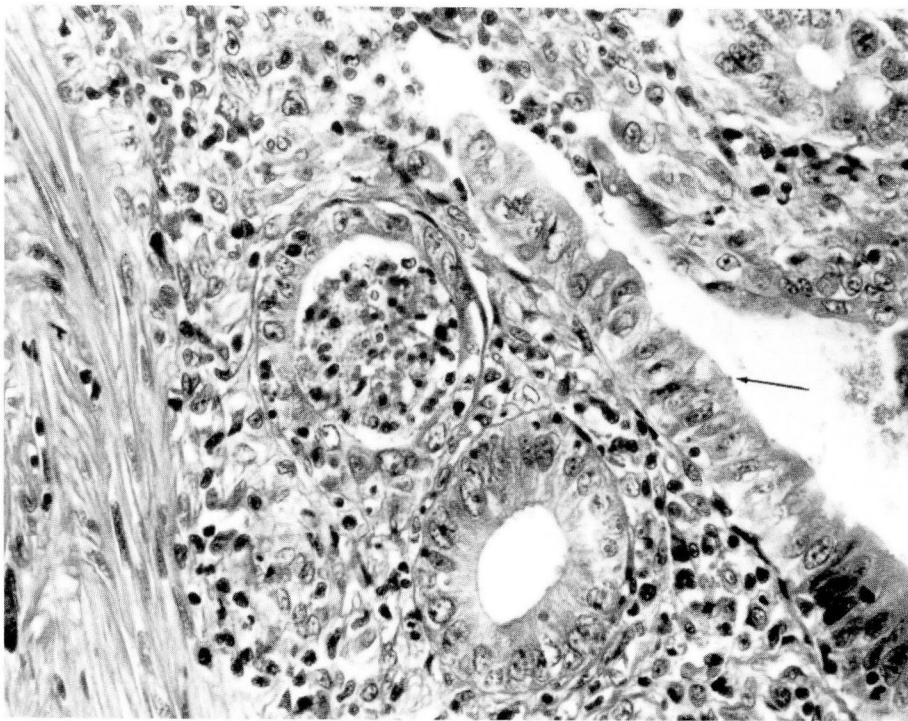

Figure 2. Small bowel biopsy specimen illustrating mixed inflammatory infiltrate and eosinophilic crypt abscess. Several *Cryptosporidium* organisms are also visible (arrow) (hematoxylin and eosin $\times 200$).

shortening with lengthened, hyperplastic crypts. An increased inflammatory cell infiltrate in the epithelium and lamina propria was composed of lymphocytes, plasma cells, and a few eosinophils. A single eosinophilic crypt abscess was identified. On the luminal villous border, numerous basophilic-staining spherical organisms approximately 3μ in diameter were seen (Figs. 1–3). No intracellular organisms were identified. Electron microscopy demonstrated developing trophozoites and macrogametocytes of *Cryptosporidium* sp. These were located exclusively in the microvillous border, adhering by a specialized attachment organelle. Macrogametocytes could be distinguished by their intracytoplasmic clear “polysaccharide” granules and dense granules (Fig. 4).

Discussion

Male homosexuality and an acquired immunodeficiency syndrome have been associated with an aggressive form of Kaposi's sarcoma and with infections by a number of opportunistic organisms, including viruses (CMV, herpes simplex, hepatitis A and B), bacteria (*Mycobacterium tuberculosis*, *Mycobacterium avium-intracellulare*, *Klebsiella pneumoniae*, and other aerobic gram-negative bacilli), fungi (*Candida*

albicans and *Cryptococcus neoformans*), and the following protozoans: *Pneumocystis carinii*, *Toxoplasma gondii*, and *Entamoeba histolytica*.^{18–22}

To this list of opportunistic infections we now add a new case of enteritis secondary to the coccidian *Cryptosporidium*. Our patient exhibited all of the clinical and immunologic stigmata of an acquired immunodeficiency state.

Cryptosporidium sp are thought to be acquired by ingestion of contaminated food and water.^{23,24} Although occasional human cases have been asymptomatic,⁷ the vast majority of infections have been associated with diarrhea. In the previously healthy host the disease is self-limiting, running a course of approximately two weeks with ultimate complete recovery.^{1,7} In the immunocompromised patient, however, the course tends to be protracted and refractory to drug therapy.^{8–14} Moreover, the diarrhea is often voluminous, exceeding 1 L/day,¹⁰ and many cases are fatal. No particular treatment has been shown to be of proved value in human cryptosporidiosis although quinacrine, metronidazole, trisulfapyrimidine, amphotericin, and chloroquine have all been tried.

The diagnosis of cryptosporidiosis depends upon demonstration of either the organism in biopsy ma-

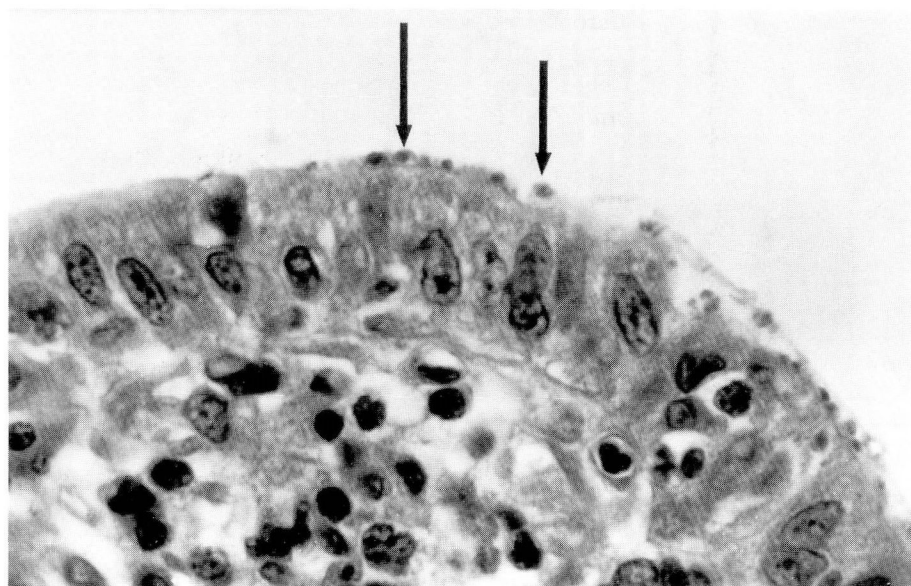

Figure 3. High magnification view of luminal surface of the small intestine. *Cryptosporidium* organisms appear as basophilic spherical bodies measuring approximately 3μ in diameter seen exclusively on the microvillous border (arrows) (hematoxylin and eosin $\times 1000$).

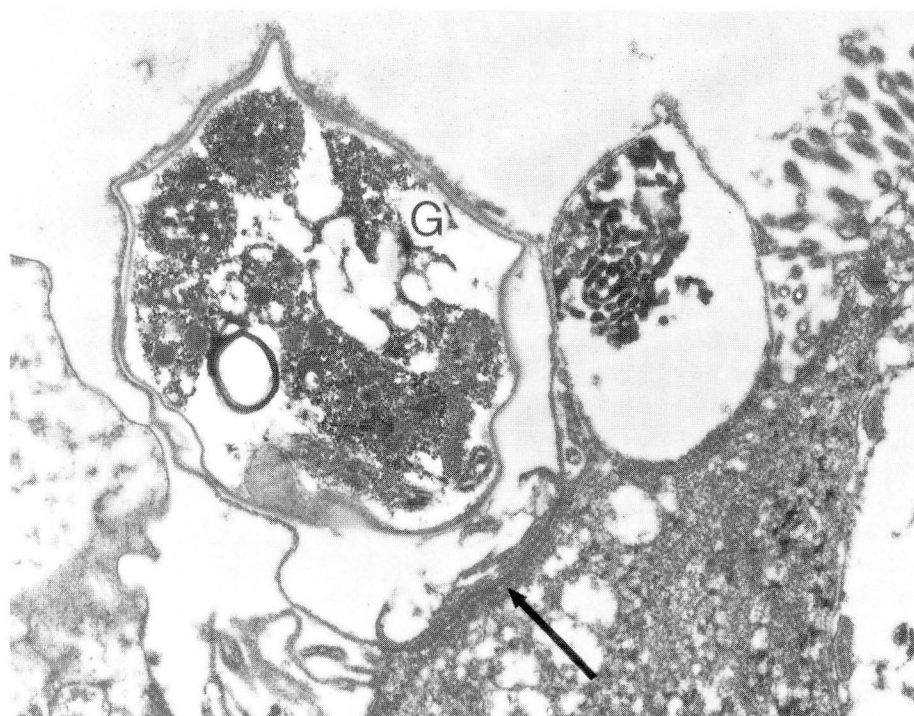

Figure 4. Electron photomicrograph illustrating developmental forms of *Cryptosporidium* organisms. Macrogametocyte (left) is distinguished from trophozoite (right) by presence of intracytoplasmic "polysaccharide" granules (G). Note the attachment organelle (arrow) (lead citrate and uranyl acetate $\times 24,000$).

terial or the infective oocyst in fecal or duodenal aspirate specimens. Coverslip flotation with the use of Sheather's sugar solution with phase-contrast microscopy has been successfully employed to demonstrate the infective oocyst in stool in most veterinary

and in some clinical cases.^{1,7} However, the majority of clinical cases have been documented by either small bowel biopsy or rectal biopsy specimens with subsequent demonstration of the organism by both conventional light and electron microscopy.

Cryptosporidium organisms must be differentiated from the flagellate *Giardia lamblia* and other coccidia. *Giardia lamblia* is much larger and has a characteristically different morphology.²⁵ *Cryptosporidium* *sp* is distinguished from other coccidia in that it inhabits exclusively the striated or microvillous border of the intestinal epithelium and adheres to it by a highly specialized attachment organelle.^{23, 24}

Recognition of this unusual cause of diarrhea requires a high index of suspicion on the part of both clinician and pathologist. Although coverslip flotation techniques with phase-contrast microscopy have been useful in the hands of some experienced investigators, the majority of cases have been diagnosed on the basis of characteristic light and electron microscopic findings in biopsy material. Only when additional cases are recognized will the various chemotherapeutic agents used for controlling this infection be adequately evaluated.

References

1. Reese N, Current W, Ernst J, Bailey W. Cryptosporidiosis of man and calf: a case report and result of experimental infections in mice and rats. *Am J Trop Med Hyg* 1982; **31**:226-229.
2. Levine N. Some corrections of coccidian nomenclature. *J Parasitol* 1980; **66**:830-834.
3. Tzipori S, Campbell I, Sherwood D, Snodgrass D. An outbreak of calf diarrhea attributed to cryptosporidial infection. *Vet Rec* 1980; **107**:579-580.
4. Pohlenz J, Moon H, Cheville N, Bemrick W. Cryptosporidiosis as a possible factor in neonatal diarrhea in calves. *J Am Vet Med Assoc* 1981; **172**:982-984.
5. Anderson B. Patterns of shedding of cryptosporidial oocysts in Idaho calves. *J Am Vet Med Assoc* 1981; **178**:982-984.
6. Tzipori S, Angus K, Gray E, Campbell I, Allan F. Diarrhea in lambs experimentally infected with *Cryptosporidium* isolated from calves. *Am J Vet Res* 1981; **43**:1400-1404.
7. Current W, Reese N, Ernst J, Bailey W. Human Cryptosporidiosis—Alabama. Morbidity and Mortality Weekly, pps 252-254, May 21, 1982.
8. Lasser KH, Lewin KJ, Rynning FW. Cryptosporidial enteritis in a patient with congenital hypogammaglobulinemia. *Hum Pathol* 1979; **10**:234-240.
9. Stemmermann GN, Hayashi T, Globor GA, Oishi N, Frankel RI. Cryptosporidiosis: report of a fatal case complicated by disseminated toxoplasmosis. *Am J Med* 1980; **69**:637-642.
10. Weinstein L, Edelstein SM, Madara JL, Falchuk KR, McManus BM, Trier JS. Intestinal cryptosporidiosis complicated by disseminated cytomegalovirus infection. *Gastroenterology* 1981; **81**:584-591.
11. Sloper KS, Dourmashkin RR, Bird RB, Slavin G, Webster AD. Chronic malabsorption due to cryptosporidiosis in a child with immunoglobulin deficiency. *Gut* 1982; **23**:80-82.
12. Bird RG, Smith MD. Cryptosporidiosis in Man: parasite life cycle and fine structural pathology. *J Pathol* 1980; **132**:217-233.
13. Weisburger WR, Hutcheon DF, Yardley JH, Roche JC, Hillis WD, Charache P. Cryptosporidiosis in an immunosuppressed renal transplant recipient with IgA deficiency. *Am J Clin Pathol* 1979; **72**:473-478.
14. Meisel JL, Perera DR, Meligro C, Rubin CE. Overwhelming watery diarrhea associated with a *Cryptosporidium* in an immunosuppressed patient. *Gastroenterology* 1976; **70**:1156-1160.
15. Nime FA, Burek JD, Page DL, Holscher MA, Yardley JH. Acute enterocolitis in a human being infected with protozoan *Cryptosporidium*. *Gastroenterology* 1976; **70**:592-598.
16. Tzipori S, Angus KW, Gray EW, Campbell I. Vomiting and diarrhea associated with cryptosporidial infection. *N Engl J Med* 1980; **303**:818.
17. Anderson B, Donndelinger T, Wilkins R, Smith J. Cryptosporidiosis in a veterinary student. *J Am Vet Med Assoc* 1982; **30**:408-409.
18. Gottlieb MS, Schroff R, Schanker HM, et al. *Pneumocystis carinii* pneumonia and mucosal candidiasis in previously healthy homosexual men: evidence of a new acquired cellular immunodeficiency. *N Engl J Med* 1981; **305**:1425-1431.
19. Masur H, Michelis MA, Greene JB, et al. An outbreak of community acquired *Pneumocystis carinii* pneumonia: initial manifestations of cellular immune dysfunction. *N Engl J Med* 1981; **305**:1431-1438.
20. Siegal FP, Lopez C, Hammer GS, et al. Severe acquired immunodeficiency in male homosexuals, manifested by chronic perianal ulcerative herpes simplex lesions. *N Engl J Med* 1981; **305**:1439-1444.
21. Durack D. Opportunistic infections and Kaposi's sarcoma in homosexual men. *N Engl J Med* 1981; **305**:1465-1467.
22. Center for Disease Control Task Force on Kaposi's Sarcoma and Opportunistic Infections. Epidemiologic aspects of the current outbreak of Kaposi's sarcoma and opportunistic infections. *N Engl J Med* 1982; **306**:248-252.
23. Levine N. Coccidiosis. *Ann Rev Microbiol* 1963; **17**:179.
24. Levine N. Introduction, history and taxonomy. [In] Hammond D, Long P, eds. *The Coccidia; Eimeria, Isospora, Toxoplasma, and Related Genera*. Baltimore: University Park Press, 1973.
25. Yardley J. Giardiasis. [In] Binford C, Conner D, eds. *Pathology of Tropical and Extraordinary Diseases*, Vol. 1. Washington, D.C., Institute of Pathology. 1976; 328-331.