

TABLE OF CONTENTS

FROM THE EDITOR

A tale of scale: Corticosteroids and pustular psoriasis 140

Guidelines and textbooks have recommended caution when using and withdrawing corticosteroids in patients with psoriasis, yet strong evidence that defines this association is hard to come by.

Brian F. Mandell, MD, PhD

THE CLINICAL PICTURE

Steroid use triggers severe psoriatic reaction 147

After tapering prednisone, the patient developed a circular plaque bordered with pustules superimposed on erythematous skin.

Sterling R. Wong; Christine J. Licata, MD; Eric D. Signoff, MD, FACP

1-MINUTE CONSULT

Is there a role for chronic suppressive therapy in herpes simplex virus infection? 151

Yes, in patients with recurrent oral and genital HSV-2 infection and oral HSV-1 infection.

Sandhya R. Nagarakanti, MD, FIDSA; Ahmed M. Zikri, PharmD

SYMPTOMS TO DIAGNOSIS

Multiple metabolic renal manifestations of a systemic disease 155

A 39-year-old woman who presented with 5 days of generalized weakness and right-upper-quadrant abdominal pain was found to have an acid-base disorder, prompting evaluation for the underlying cause.

Mohamad Hanouneh, MD; Jose M. Monroy Trujillo, MD

CONTINUED ON PAGE 139

Upcoming Features

- Severe hyponatremia: Are you monitoring the urine output?
- Nonhormonal therapies for vasomotor symptom management



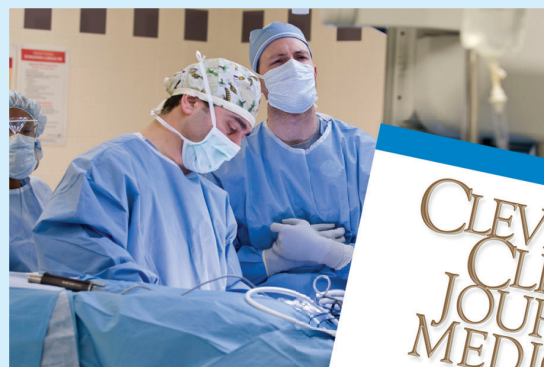

CLEVELAND
CLINIC
JOURNAL OF
MEDICINE

CONTINUED FROM PAGE 134

REVIEW

CME MOC

Medical management of benign prostatic hyperplasia**163**

The goal is to maximize quality of life and minimize “bothersome” symptoms. Choices about medical therapy are guided by indication, effectiveness, side effects, as well as patient preference.

Eiftu S. Haile, MD; Ayodeji E. Sotimehin, MD; Bradley C. Gill, MD, MS

COMMENTARY

**Artificial intelligence in clinical practice: A look at ChatGPT** **173**

Artificial intelligence is developing rapidly, but caution is needed when interpreting results from studies in clinical settings involving general-purpose platforms like ChatGPT.

Jiawen Deng, MS-2; Kiyan Heybati, MS-3, MSc(c); Ye-Jean Park, MS-2; Fangwen Zhou, MSc(c); Anthony Bozzo, MD, MSc, FRCSC

SYMPTOMS TO DIAGNOSIS

Hematologic complications after kidney and pancreas transplant in a patient with chronic myeloid leukemia **183**

This case highlights the complex interplay linking autoimmunity, solid-organ transplant, myeloid neoplasm, and Evans syndrome.

Binoy Yohannan, MD; Allen Omo-Ogboi, MD; Johncy John Kachira, MBBS; Harinder Juneja, MD

LETTERS TO THE EDITOR

2023 Update in ambulatory general internal medicine **145**

Ashley Lim

In Reply: 2023 Update in ambulatory general internal medicine **146**

Jason T. Alexander, MD; Simran K. Singh, MD; Sachin D. Shah, MD; Brianna Lambert, MD; Jeremy P. Smith, MD

DEPARTMENTS

CME Calendar **142****CME/MOC Instructions** **192****CME CREDIT TEST**

Visit **WWW.CCJM.ORG**
Test your knowledge
of clinical topics and earn
AMA PRA Category 1 Credit™
and **ABIM MOC points**

CLEVELAND
CLINIC
JOURNAL OF
MEDICINE