

# TABLE OF CONTENTS

## FROM THE EDITOR

### Unexplained pathology is not always autoimmune 395

Our success in understanding well-defined autoimmune diseases may make us too willing to attribute yet-unexplained conditions to autoimmunity simply because they share symptoms.

Brian F. Mandell, MD, PhD

## THE CLINICAL PICTURE

### Asymptomatic oral plaques and erosion 399

A 45-year-old man presented with a 4-week history of plaques and erosion on the left buccal mucosa and lower lip.

Li-wen Zhang, MD; Wen-ju Wang, MD; Tao Chen, MD, PhD; Rong-hua Xu, MD

## COMMENTARY

### Acute left-sided colonic diverticulitis: A surgeon's perspective on the ACP guidelines 403

The updated guidelines push for less-aggressive management of uncomplicated diverticulitis in select patients.

Michael J. Klingler, MD, MS; Jeremy M. Lipman, MD, MHPE

## 1-MINUTE CONSULT

### How do I diagnose and treat my patient's amiodarone-induced thyrotoxicosis? 409

Differentiating type 1 from type 2 amiodarone-induced thyrotoxicosis requires serologic testing, color Doppler ultrasonography, and radioisotope studies, and influences the choice of treatment.

Nikita Jhawar, MD; Razvan Chirila, MD

CONTINUED ON PAGE 393

## Upcoming Features

- Metformin for weight loss in adults with obesity
- Evaluating troponin elevation in chronic kidney disease



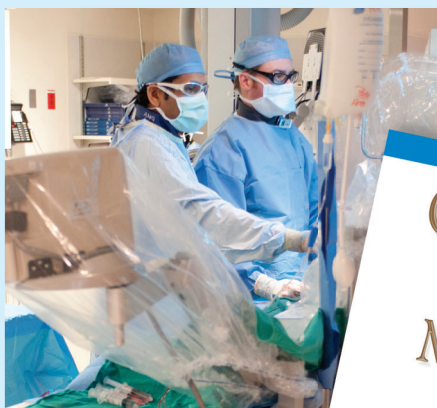

CLEVELAND  
CLINIC  
JOURNAL OF  
MEDICINE

CONTINUED FROM PAGE 389

## COMMENTARY

## A new paradigm for adult ADHD: A focused strategy to monitor treatment 413

In adults with attention deficit hyperactivity disorder, shifting the focus of treatment from reducing symptoms to increasing task completions can allow the physician and patient to quickly determine effectiveness of pharmacotherapy.

Michael J. Manos, PhD; Elizabeth J. Short, PhD

## REVIEW

CME MOC

## Atypical hyperplasia of the breast: Clinical cases and management strategies 423

The authors describe common clinical case scenarios for atypical hyperplasia of the breast and review management strategies for each scenario.

Suneela Vegunta, MD; Dawn M. Mussallem, DO; Aparna S. Kaur, MD; Sandhya Pruthi, MD; Christine L. Klassen, MD

## EDITORIAL

## Surgical de-escalation: Are we ready for 'observation' of benign high-risk breast lesions found on core needle biopsy? 433

Surgical de-escalation is part of a larger movement of de-escalation of multidisciplinary breast cancer treatment. The challenge is to balance oncologic outcomes with surgical morbidity and quality of life.

Holly J. Pederson, MD; Debra Pratt, MD; Benjamin C. Calhoun, MD, PhD

## REVIEW



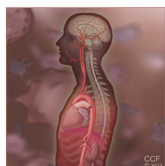

## Autoimmunity and postural orthostatic tachycardia syndrome: Implications in diagnosis and management 439

A review of the presentation and diagnostic evaluation, including atypical features that may suggest an alternative diagnosis requiring a more extensive evaluation.

Albert Aboseif, DO; J. Daniel Bireley, MD; Yuebing Li, MD, PhD; David Polston, MD; Justin R. Abbateamarco, MD

## DEPARTMENTS

**CME Calendar 394**

**CME/MOC Instructions 448**

## CME CREDIT TEST

Visit [WWW.CCJM.ORG](http://WWW.CCJM.ORG)  
Test your knowledge  
of clinical topics and earn  
**AMA PRA Category 1 Credit™**

CLEVELAND  
CLINIC  
JOURNAL OF  
MEDICINE