

Nina L. Tamashunas, MD

Department of Medicine, MetroHealth,
Cleveland, OH

Robert Simonds, MD

Department of Dermatology, Cleveland Clinic,
Cleveland, OH

Sarah Young, MD

Department of Dermatology, Cleveland Clinic,
Cleveland, OH

Nasal herpes simplex virus infection

A 37-YEAR-OLD MAN WITH EPILEPSY presented to the emergency department with a 1-week history of skin changes of the nose that began after being scratched on the nose. A few days after the scratch, he hit the tip of his nose on steel bundles during a seizure. He then developed a headache, and his nose began to swell and develop a black appearance at the tip. He had sought attention at another hospital, where he was prescribed doxycycline due to concern for a skin and soft-tissue infection.

At our emergency department, physical examination revealed hemorrhagic crusting, ulceration, and black eschar with peripheral erythema of the tip of the nose and extending upward to the dorsal surface (**Figure 1**), prompting concern for extensive nasal skin necrosis. Therefore, intravenous vancomycin, clindamycin, and piperacillin-tazobactam were started empirically.

■ EXTENSIVE EVALUATION

Laboratory testing demonstrated only an elevated C-reactive protein, and blood cultures and lumbar puncture were negative. Head, facial, and sinus computed tomography revealed soft-tissue edema without bony erosion. Nasal endoscopy showed healthy nasal mucosa.

Shave biopsy demonstrated ulceration with spongiosis, serous crust, and a lymphohistiocytic infiltrate. Tissue culture was negative for fungi and acid-fast bacilli but positive for group B *Streptococcus*. Polymerase chain reaction testing was negative for herpes simplex virus type 1 (HSV-1) and varicella-zoster virus but positive for HSV-2. Therefore, the patient was continued on vancomycin (total of 7 days) and started on acyclovir (for 2 days) during hospitalization, and was discharged with a 10-day course of oral valacyclovir 1 g twice daily and amoxicillin-clavulanate. The patient's nose continued to improve on this therapeutic regimen as an outpatient.

doi:10.3949/cjcm.89a.21096

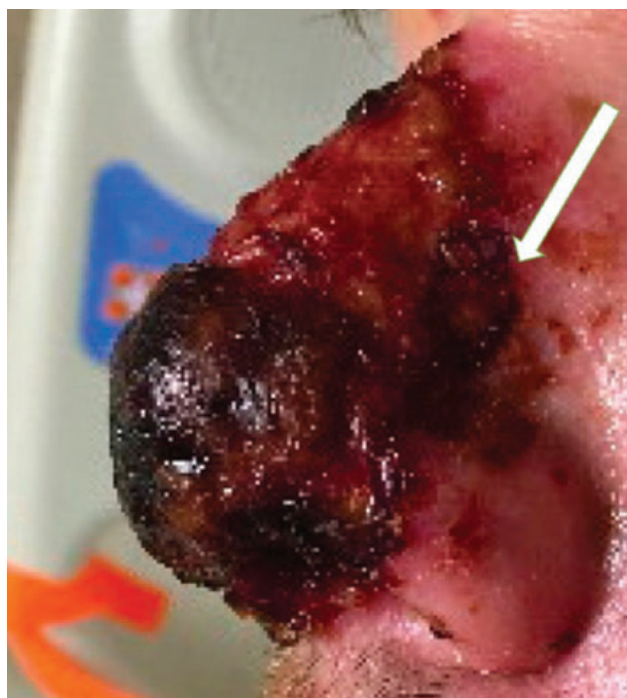

Figure 1. Herpes simplex virus infection of the nose with extensive ulceration with hemorrhagic crust, dark eschar, and peripheral erythema. Shave biopsy of the lateral border of the ulcerated plaque (arrow) revealed ulceration with spongiosis, serous crust, and a lymphohistiocytic infiltrate.

■ THE DIFFERENTIAL DIAGNOSIS

The differential diagnosis for this patient's presentation included infections such as HSV-1, HSV-2, Chikungunya virus, invasive fungal infections, rhinoscleroma, Hansen disease (formerly leprosy), and *Mycobacterium tuberculosis*; inflammatory conditions such as granulomatosis with polyangiitis; and neoplasms such as natural killer or T-cell lymphomas.

In this patient, hemorrhagic ulceration, immuno-

competence, limited comorbidities, and no known exposure to uncommon infectious agents served as clues for a diagnosis of HSV infection. HSV infection commonly presents as vesicles or ulcers, which may represent deroofed vesicles. Additionally, ulcers may have an overlying yellow crust due to serous exudate from the disrupted vesicles or from secondary impetiginization. Skin lesions caused by invasive fungal infection can be the result of a localized or disseminated process and are often characterized by central necrosis. These infections commonly affect patients with underlying immunosuppression (eg, human immunodeficiency virus infection, hematologic malignancy, glucocorticoid use) or diabetes mellitus. Lupus vulgaris, a cutaneous form of mycobacterial infection, usually presents on the head or neck in adults in a variety of ways including plaque, ulcerative, vegetative, papulonodular, and tumorlike forms, but lesions tend to be chronic and progressive in nature.

NASAL HERPES SIMPLEX VIRUS INFECTION

HSV infection may present as gingivostomatitis, eczema herpeticum, erythema multiforme, herpetic whitlow, genital ulcerations, keratitis, chorioretinitis, encephalitis, Bell palsy, esophagitis, and hepatitis. It

can be responsible for primary, latent, and recurrent infections as it is dormant in the dorsal root ganglion of sensory neurons. Potential triggers for reactivation include physical stress, psychological stress, and immunosuppression.

HSV is most commonly found in the oral mucosa but has also been detected in tears and nasal mucosa of immunocompetent adults.¹ Cutaneous or mucosal HSV can be assessed with polymerase chain reaction testing or culture of swabs of the base of the ulcerative lesions. As in this patient, vesiculation and ulceration of the dorsal surface of the nose without intranasal involvement due to HSV infection has been reported in an immunocompetent individual with a remote history of trauma to the nose.² Intranasal HSV infection with and without evidence of necrosis has been reported in immunocompromised individuals, and this presentation is frequently mistaken for invasive fungal rhinosinusitis.^{3,4} Management with systemic antiviral therapy is effective, and surgical debridement is required only in severe cases.

DISCLOSURES

The authors report no relevant financial relationships which, in the context of their contributions, could be perceived as a potential conflict of interest.

REFERENCES

1. Ramchandani M, Kong M, Tronstein E, et al. Herpes simplex virus type 1 shedding in tears and nasal and oral mucosa of healthy adults. *Sex Transm Dis* 2016; 43(12):756–760. doi:10.1097/OLQ.0000000000000522
2. Powell HR, Almeyda J. An immunocompetent patient presenting with severe nasal herpes simplex: a case report. *Cases J* 2009; 2:9079. doi:10.1186/1757-1626-2-9079

3. Kaplon A, Kedarisetty S, McLean C. Intranasal herpes simplex virus (HSV): a unique mimicker of acute invasive fungal rhinosinusitis. *Ear Nose Throat J* 2021; 100(5_suppl):498S–499S. doi:10.1177/0145561319885715
4. Grimmer JF, Zhou H, Vanderhooft SL. Necrotizing herpes simplex infection of the nose. *Otolaryngol Head Neck Surg* 2007; 137(4): 689–690. doi:10.1016/j.otohns.2006.11.035

Address: Nina L. Tamashunas, MD, Department of Medicine, MetroHealth, 2500 MetroHealth Drive, Cleveland, OH 44109; nlt23@case.edu