

Toshiyuki Yamaguchi, MD

Department of Surgery, Division of Breast Diseases, Asama Nanroku Komoro Medical Center, Nagano, Japan

Mondor disease of the breast

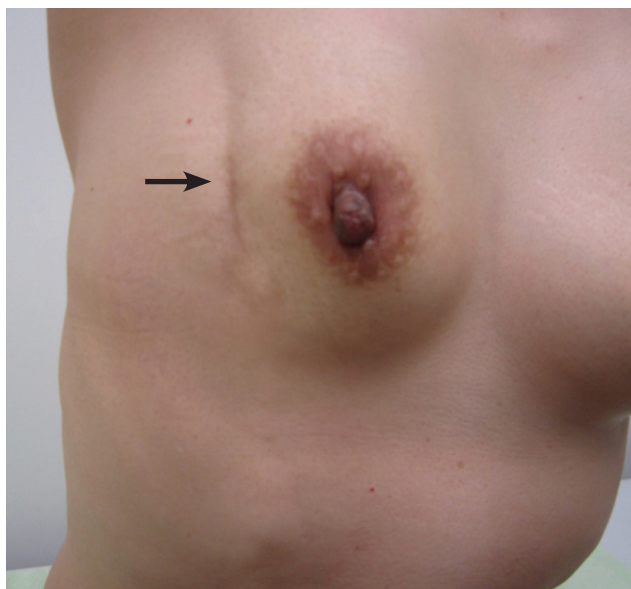

Figure 1. Anterolateral thoracoabdominal wall showing the vertical cord and groove (arrow) on the outer half of the right breast while stretching the right arm upward.

A 43-YEAR-OLD WOMAN PRESENTED to the outpatient breast clinic with a 2-week history of pain and skin tightness over the right breast. She had no history of breast-related surgeries or trauma and was not on any regular medication. Physical examination revealed a subcutaneous cord-like, fibrous, tender lesion running diagonally from the upper outer quadrant of the right breast to the right flank, causing skin retraction and a groove over the outer half of the right breast when the right arm was stretched upward (**Figure 1**).

Doppler ultrasonography revealed a noncompressible, dilated, subcutaneous vein without flow, supporting the diagnosis of Mondor disease of the breast, which commonly presents superficially in the lateral part of the breast. Mammography revealed no abnormality.

doi:10.3949/ccjm.89a.21097



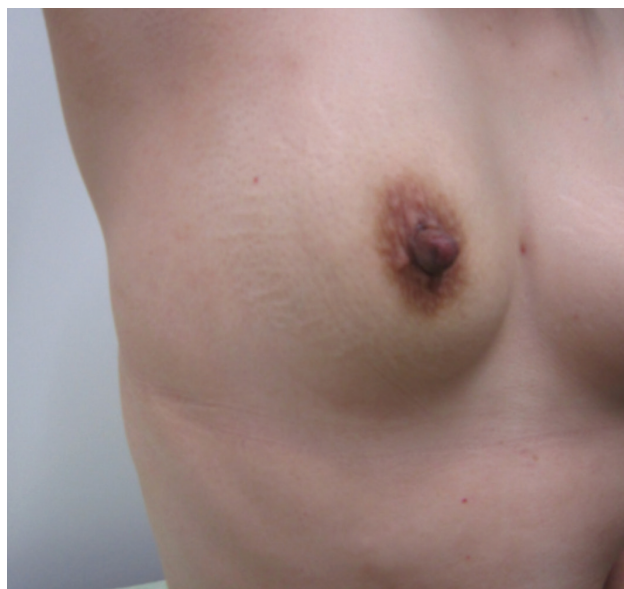

Figure 2. The skin lesion and tenderness resolved within 4 weeks, and relapse had not occurred at 6-month follow-up.

The lesion and pain resolved within 4 weeks of presentation without medication, and 6-months follow-up showed no recurrence (**Figure 2**).

MONDOR DISEASE OF THE BREAST

Mondor disease of the breast is a benign clinical condition characterized by thrombophlebitis of the superficial veins of the anterolateral thoracoabdominal wall, occurring most commonly in women in the third to fifth decades,^{1,2} with incidence ranging from 0.08% to 0.94% in breast studies in Greece, Ghana, and China.²⁻⁵ Diagnosis is usually based on history and physical examination and can be ultrasonographically confirmed.¹ In 45% of cases, primary Mondor disease of the chest wall is idiopathic. Secondary Mondor disease involves predisposing or underlying factors,

the most common causes being traumatic (22%) and iatrogenic (20%).¹

Although association with breast cancer is less frequent (5%),¹ Mondor disease can occasionally be caused by breast cancer (11.7%)⁶ and does not rule out the presence of a tumor. Therefore, a thorough breast evaluation including diagnostic imaging is recommended.^{1,6,7} In addition to local manifestations, concomitant symptoms such as fever and malaise should be considered to rule out the possibility of underlying systemic inflammatory disease.^{1,8}

REFERENCES

1. **Amano M, Shimizu T.** Mondor's disease: a review of the literature. *Intern Med* 2018; 57(18):2607–2612. doi:10.2169/internalmedicine.0495-17
2. **Okumura T, Ohhira M, Nozu T.** High rate of smoking in female patients with Mondor's disease in an outpatient clinic in Japan. *Int J Gen Med* 2012; 5:735–738. doi:10.2147/IJGM.S36616
3. **Salemi NS, Merkouris S, Kimpouri K.** Mondor's disease of the breast: a retrospective review. *Breast Dis* 2011; 33(3):103–107. doi: 10.3233/BD-2012-0332
4. **Clegg-Lamprey JN, Aduful HK, Yarney J, et al.** Profile of breast diseases at a self-referral clinic in Ghana. *West Afr J Med* 2009; 28(2): 114–117. PMID:19761175

Mondor disease of the breast is typically a self-limiting condition, with spontaneous resolution in 4 to 8 weeks.¹ Pain may be managed with anti-inflammatory and analgesic drugs.^{1,8} It is important for the clinician to recognize this condition, provide reassurance, and avoid unnecessary investigation.

DISCLOSURES

The author reports no relevant financial relationships which, in the context of his contributions, could be perceived as a potential conflict of interest.

5. **Hou MF, Huang CJ, Huang YS, et al.** Mondor's disease in the breast. *Kaohsiung J Med Sci* 1999; 15(11):632–639. PMID:10630059
6. **Catania S, Zurrida S, Veronesi P, Galimberti V, Bono A, Pluchinotta A.** Mondor's disease and breast cancer. *Cancer* 1992; 69(9):2267–2270. doi:10.1002/1097-0142(19920501)69:9<2267::aid-cncr2820690910>3.0.co;2-u
7. **Levi I, Baum M.** Mondor's disease as a presenting symptom of breast cancer. *Br J Surg* 1987; 74(8):700. doi:10.1002/bjs.1800740817
8. **Djebara S, Henckaerts L, Vanbrabant P.** Bilateral Mondor's disease in chikungunya virus infection. *Oxf Med Case Reports* 2020; 2020(8):omaa065. doi:10.1093/omcr/omaa065

Address: Toshiyuki Yamaguchi, MD, Department of Surgery, Asama Nanorku Komoro Medical Center. 3-3-21, Aioicho, Komoro-shi, Nagano 384-8588, Japan; koseihp@ctknet.ne.jp