

TABLE OF CONTENTS

FROM THE EDITOR

Heightening awareness of blistering disorders 308

The spectrum of associated disorders ranges from annoying to life-threatening.

Brian F. Mandell, MD, PhD

THE CLINICAL PICTURE

Evolving distal signs 310

The patient's evolving signs and symptoms prompted a reconsideration of his diagnosis.

Zackary D. Goff, MD; Sandra E. Zaeh, MD, MS; Michael K. Poku, MD; John N. Aucott, MD; Allan C. Gelber, MD

EDITORIAL

Famous and not-so-famous physical findings in infectious endocarditis: A look back 316

It is difficult to find a disease more emblematic of the practice of internal medicine.

Adam J. Brown, MD

SYMPTOMS TO DIAGNOSIS

New bullous lesions in a 72-year-old woman 319

Her history included psoriasis, chronic lower-extremity edema, and hypertension.

Hadrian Mendoza, MD; Justin Goodwin, MS; Jeffrey Gehlhausen, MD; Ian Odell, MD, PhD; Jennifer McNiff, MD; Karthik Gnanapandithan, MD

REVIEW

Dual antiplatelet therapy after percutaneous coronary intervention: Personalize the duration 325

A review of current guidelines on the duration of therapy and perioperative management.

Travis M. Howard, MD; Umesh N. Khot, MD

CONTINUED ON PAGE 307

Upcoming Features

- Asthma management: The GINA report
- Exercise in older women
- Tobacco cessation: Current management options



CONTINUED FROM PAGE 306

REVIEW **CME | MOC**
Medical complications of bulimia nervosa **333**

Complications can affect all body systems, but especially the renal and electrolyte systems.

Allison Nitsch, MD; Heather Dlugosz, MD; Dennis Gibson, MD; Philip S. Mehler, MD, FACP, FAED

REVIEW
Point-of-care ultrasonography for the hospitalist **345**

POCUS has emerged as a vital tool in various disciplines of medicine.

Guraminder Singh Thind, MD; Steven Fox, MD; Mohit Gupta, MD; Praveen Chahar, MD;
 Robert Jones, DO, FACEP; Siddharth Dugar, MD



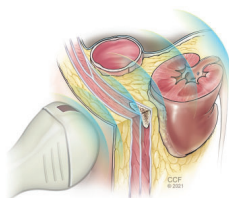

DEPARTMENTS
CME Calendar **312**

CME/MOC Instructions **360**

CLEVELAND CLINIC JOURNAL OF MEDICINE

Online Features

Access

Cleveland Clinic Journal of Medicine content is readily available to all and is free of charge at **www.ccm.org**.

Services

- Navigate quickly to articles in current and past issues via links on the home page and pull-down menus at the top of the page. Use the search function to find a specific article, or browse by topic or article type.
- Continuing medical education activities are accessible from article links and from a CME

pull-down menu on the home page. Participation is free.

- Follow links on the home page to news, summaries of recent scientific meetings, and interactive quizzes.

- Click on the PDF symbol at the top of any online article to read, download, or print the article in PDF format.

Social Networking

To post a *CCJM* article to Facebook or Twitter, just click on the icon at the top of any online article.