

Daniel S. Socha, MD

Department of Laboratory Medicine,
Robert J. Tomsich Pathology and Laboratory
Medicine Institute, Cleveland Clinic

Sherwin I. DeSouza, MD

Department of Hematology and Medical Oncology,
Taussig Cancer Institute, Cleveland Clinic

Aron Flagg, MD

Department of Pediatric Hematology and Oncology,
Yale School of Medicine, New Haven, CT

Mikael Sekeres, MD, MS

Department of Hematology and Medical Oncology and Department
of Translational Hematology and Oncology Research, Taussig
Cancer Institute, Cleveland Clinic; Professor, Cleveland Clinic Lerner
College of Medicine of Case Western Reserve, Cleveland, OH

Heesun J. Rogers, MD, PhD

Department of Laboratory Medicine, Robert J. Tomsich Pathology and
Laboratory Medicine Institute, Cleveland Clinic; Assistant Professor,
Cleveland Clinic Lerner College of Medicine of Case Western Reserve
University, Cleveland, OH

Severe megaloblastic anemia: Vitamin deficiency and other causes

ABSTRACT

Megaloblastic anemia causes macrocytic anemia from ineffective red blood cell production and intramedullary hemolysis. The most common causes are folate (vitamin B₉) deficiency and cobalamin (vitamin B₁₂) deficiency. Megaloblastic anemia can be diagnosed based on characteristic morphologic and laboratory findings. However, other benign and neoplastic diseases need to be considered, particularly in severe cases. Therapy involves treating the underlying cause—eg, with vitamin supplementation in cases of deficiency, or with discontinuation of a suspected medication.

KEY POINTS

The hallmark of megaloblastic anemia is macrocytic anemia (mean corpuscular volume > 100 fL), often associated with other cytopenias.

Dysplastic features may be present and can be difficult to differentiate from myelodysplastic syndrome.

Megaloblastic anemia is most commonly caused by folate deficiency from dietary deficiency, alcoholism, or malabsorption syndromes or by vitamin B₁₂ deficiency, usually due to pernicious anemia.

Both vitamin deficiencies cause hematologic signs and symptoms of anemia; vitamin B₁₂ deficiency also causes neurologic symptoms.

Oral supplementation is available for both vitamin deficiencies; intramuscular vitamin B₁₂ supplementation should be used in cases involving severe neurologic symptoms or gastric or bowel resection.

doi:10.3949/ccjm.87a.19072

NOT ALL MEGALOBlastic ANEMIAS result from vitamin deficiency, but most do. Determining the underlying cause and initiating prompt treatment are critical, as prognosis and management differ among the various conditions.

This article describes the pathobiology, presentation, evaluation, and treatment of severe megaloblastic anemia and its 2 most common causes: folate (vitamin B₉) and cobalamin (vitamin B₁₂) deficiency, with 2 representative case studies.

MEGALOBlastic ANEMIA OVERVIEW

Megaloblastic anemia is caused by defective DNA synthesis involving hematopoietic precursors, resulting in ineffective red blood cell production (erythropoiesis) and intramedullary hemolysis. Macrocytic anemia with increased mean corpuscular volume (MCV), defined as more than 100 fL, is the hallmark of megaloblastic anemia, but leukopenia and thrombocytopenia are also frequently present.

The incidence of macrocytosis is as high as 4% in the general population, but megaloblastic anemia accounts for only a small fraction.¹ Nonmegaloblastic causes of macrocytic anemia include ethanol abuse, myelodysplastic syndrome, aplastic anemia, hypothyroidism, liver disease, and drugs.^{2,3} Although these causes are associated with increased MCV, they do not lead to the other features of megaloblastic anemia.

The most frequent causes of megaloblastic anemia are deficiencies of vitamin B₉ (folate) or vitamin B₁₂ (cobalamin) (Table 1). Less-frequent causes include congenital disorders (inborn errors of metabolism), drugs (particu-

TABLE 1

Characteristics of vitamin B₁₂ vs folate deficiency

	Vitamin B₁₂ deficiency	Folate deficiency
Etiology	Lack of intrinsic factor: pernicious anemia Malabsorption: celiac disease, prior gastric or ileal surgery Dietary deficiency less common	Dietary deficiency: alcoholism, countries without food fortification Malabsorption: developed countries Increased demand: pregnancy, hemolytic anemia, eczema
Clinical presentation	Hematologic findings: cytopenias Neuropsychiatric symptoms: paresthesias, decreased proprioception and vibratory sense, dementia, confusion	Hematologic findings: cytopenias
Evaluation	Clinical history and physical examination: symptoms secondary to anemia and hemolysis, neurologic symptoms Laboratory testing: serum vitamin B ₁₂ , methylmalonic acid, homocysteine, antiparietal cell and anti-intrinsic factor antibodies, serum gastrin Gastric biopsy for suspected pernicious anemia	Clinical history and physical examination: similar to vitamin B ₁₂ deficiency, except no neurologic symptoms Laboratory testing: serum folate, red blood cell folate, methylmalonic acid, homocysteine
Differential diagnosis	Other macrocytic anemias without megaloblastic features: liver disease, thyroid dysfunction, alcohol abuse Myelodysplastic syndrome, acute myeloid leukemia Nitrous oxide exposure Medication effect	Other macrocytic anemias without megaloblastic features: liver disease, thyroid dysfunction, alcohol abuse Myelodysplastic syndrome, acute myeloid leukemia Medication effect
Treatment	Parenteral vitamin B ₁₂ 1–2 times per week until symptoms improve, then monthly High-dose oral vitamin B ₁₂ daily	Oral folate daily
Monitoring and follow-up	Clinical follow-up for improvement of neurologic symptoms Monitor hematologic response: complete blood cell count Pernicious anemia: consider monitoring methylmalonic acid	Monitor hematologic response: complete blood cell count

larly chemotherapeutics and folate antagonists), micronutrient deficiencies, and nitrous oxide exposure.^{4,5}

■ FOLATE DEFICIENCY

Folate is found in green leafy vegetables, fruits, nuts, eggs, and meats. Normal body stores of folate are 5 to 30 mg. The recommended daily allowance depends on age, sex, and pregnancy status, but is generally 400 µg in adults and 600 µg during pregnancy.⁶

Folate deficiency has 3 main causes^{4,5}:

- **Reduced intake** from diets lacking folate (rare in countries with vitamin fortification) and alcoholism (see **Case 1**)
- **Decreased absorption** from disorders affecting nutrient absorption in the small bowel, eg, celiac disease, inflammatory bowel disease, and tropical sprue
- **Increased demand** from pregnancy, hemolytic anemia, puberty, and eczematous conditions.

VITAMIN B₁₂ DEFICIENCY

Vitamin B₁₂ is produced by microorganisms and is found almost exclusively in foods of animal origin. Normal body stores of vitamin B₁₂ are 3 to 5 mg, and the recommended adult daily intake is 2.4 µg.^{7,8}

Causes of vitamin B₁₂ deficiency are listed in **Table 2**. Dietary deficiency of vitamin B₁₂ occurs less frequently than folate deficiency because body stores can last for years owing to efficient enterohepatic recycling mechanisms. Although uncommon, dietary B₁₂ deficiency can occur even in industrialized countries in strict vegans and vegetarians, or in breastfed infants of mothers with vitamin B₁₂ deficiency.

Complex absorption pathway

Dietary absorption of vitamin B₁₂ is a complex process that begins with haptocorrin (also known as transcobalamin I or R-binder) production by the salivary glands.

When food is digested in the stomach by gastric acid and pepsin, free vitamin B₁₂ is released and binds to haptocorrin.^{4,9}

Simultaneously, gastric parietal cells secrete intrinsic factor, which cannot interact with the vitamin B₁₂-haptocorrin complex. Not until food moves into the duodenum, where trypsin and other pancreatic enzymes cleave haptocorrin, is vitamin B₁₂ free to bind to intrinsic factor.⁹ The resultant vitamin B₁₂-intrinsic factor complex binds to the cubam receptor on the mucosal surface of enterocytes in the ileum. From there, vitamin B₁₂ is transported into the circulation by multidrug resistance protein 1, where it is readily bound by its transport protein transcobalamin II.^{7,9}

The vitamin B₁₂-transcobalamin complex then binds to the transcobalamin receptors on hematopoietic stem cells (and other cell types), allowing uptake of the complex, with subsequent lysosomal degradation of transcobalamin. Free vitamin B₁₂ is then available for cellular metabolism.

Nearly every step of this pathway can be disrupted in various pathologic states, but lack of intrinsic factor secondary to pernicious anemia is the cause of vitamin B₁₂ deficiency in most cases.

TABLE 2

Causes of vitamin B₁₂ deficiency

Common causes (related to malabsorption)

Autoimmune gastritis (pernicious anemia)
Celiac disease
Inflammatory bowel disease
Surgical gastrectomy, gastric bypass, ileal resection

Less common causes

Nutritional
(strict vegans, breastfed infants of mothers with vitamin B₁₂ deficiency)
Nitrous oxide abuse
Diphyllobothrium latum infection
Pancreatic insufficiency
Drug effect (metformin, proton pump inhibitors)
Inherited disorders affecting intrinsic factor or the cubam receptor
Rare inherited disorder
(eg, methylmalonic acidemia, transcobalamin II deficiency)

Information from references 4, 5, and 7.

Pernicious anemia and autoimmune gastritis

Chronic atrophic autoimmune gastritis is an autoimmune process directed specifically at either gastric parietal cells or intrinsic factor, or both.^{10–12} Parietal cell damage leads to reduced production of gastric acid and intrinsic factor, accompanied by a compensatory increase in serum gastrin levels. Decreased intrinsic factor leads to significantly reduced absorption of dietary vitamin B₁₂, resulting in pernicious anemia.

Chronic atrophic autoimmune gastritis affects the body and fundus of the stomach, replacing normal oxyntic mucosa with atrophic-appearing mucosa, often with associated intestinal metaplasia.¹¹

The associated inflammatory infiltrate consists predominantly of lymphocytes and plasma cells. Enterochromaffin-like cell hyperplasia is also seen in biopsies of the fundus or stomach body (highlighted by staining for chromogranin A and synaptophysin) and is thought to be a precursor to neuroendocrine (carcinoid) tumors. In addition to having vitamin B₁₂ defi-

Macrocytic anemia with a mean corpuscular volume > 100 fL is the hallmark of megaloblastic anemia

CASE 1:**An older man with suspected myelodysplastic syndrome**

A 68-year-old man with no significant past medical history presented from prison to the emergency department with fatigue, occasional shortness of breath, weight loss, and numbness and tingling of both hands.

Initial complete blood cell count findings showed pancytopenia with macrocytic anemia, with the following values:

- White blood cell count $1.81 \times 10^9/\text{L}$ (reference range 4.5–10)
- Hemoglobin 6.2 g/dL (14–18)
- Mean corpuscular volume 121.5 fL (80–95)
- Platelet count $41 \times 10^9/\text{L}$ (150–450).

Because of his clinical symptoms and severe pancytopenia with macrocytosis, bone marrow biopsy was performed to evaluate for myelodysplastic syndrome and acute leukemia.

Bone marrow biopsy results

Findings from bone marrow aspirate smear and core biopsy included the following (**Figure 1**):

- Hypercellularity (70%–80%; reference range 30%–70%)
- Erythroid hyperplasia, indicated by a reduced ratio of myeloid to erythroid precursor cells (0.7; reference range 2–4:1) and 2% blasts
- Severe megaloblastic changes in the erythroid and granulocytic lineages; erythroid precursors showed significant nuclear-cytoplasmic dyssynchrony, multinucleation, nuclear budding, nuclear irregularities, and basophilic stippling; granulocytic precursors showed hypersegmentation of mature

neutrophils and occasional giant metamyelocytes and band forms

- Mildly increased ring sideroblasts (10%) seen with iron stain
- Megakaryocyte dysplasia in the form of small hypolobated forms.

Bone marrow findings of multilineage dysplasia, in addition to megaloblastic changes, were strongly suggestive of myelodysplastic syndrome.

Further evaluation

Additional testing yielded the following results:

- Serum folate level 18.1 ng/mL (> 4.7)
- Serum vitamin B₁₂ level < 150 pg/mL (232–1,245)
- Parietal cell antibody positive (1:40)
- Conventional cytogenetics: normal male karyotype
- Hematologic neoplasm next-generation-sequencing panel (62 genes): negative for disease-associated mutations.

In conjunction with normal cytogenetic and next-generation-sequencing panel results, undetectable vitamin B₁₂ levels helped confirm severe vitamin B₁₂ deficiency. This may be the underlying cause of the cytopenias and dysplasia. It was speculated that a restricted diet during incarceration was the source of the problem.

Treatment

Intramuscular cyanocobalamin (1,000 µg) was started, followed by high-dose oral cyanocobalamin (1,000 µg/day). Abnormal complete blood cell count findings improved, as did neurologic symptoms.

ciency, patients with chronic atrophic autoimmune gastritis are at increased risk of gastric adenocarcinomas and neuroendocrine tumors.

Hyperplasia of gastrin cells can be identified using gastrin immunohistochemistry on gastric antral biopsies. Serologic testing for antiparietal and anti-intrinsic factor antibodies, as well as increased serum levels of gastrin, help confirm the diagnosis.^{10–12}

■ FOLATE AND VITAMIN B₁₂ METABOLISM ARE INTERTWINED

Folate and vitamin B₁₂ metabolism are intimately interconnected, so deficiency in either

vitamin leads to many similar manifestations. Both vitamins are involved in single carbon transfer (methylation), which is necessary for the conversion of deoxyuridylate to deoxythymidylate.⁷ Insufficient folate or vitamin B₁₂ leads to decreased thymidine available for DNA synthesis, hampering cell division and replication.

In pyrimidine synthesis, 5,10-methylene-tetrahydrofolate serves as the methyl donor,⁷ after which it is converted to dihydrofolate, which must be reduced and then methylated to be used again. The reduction of dihydrofolate to tetrahydrofolate by dihydrofolate re-

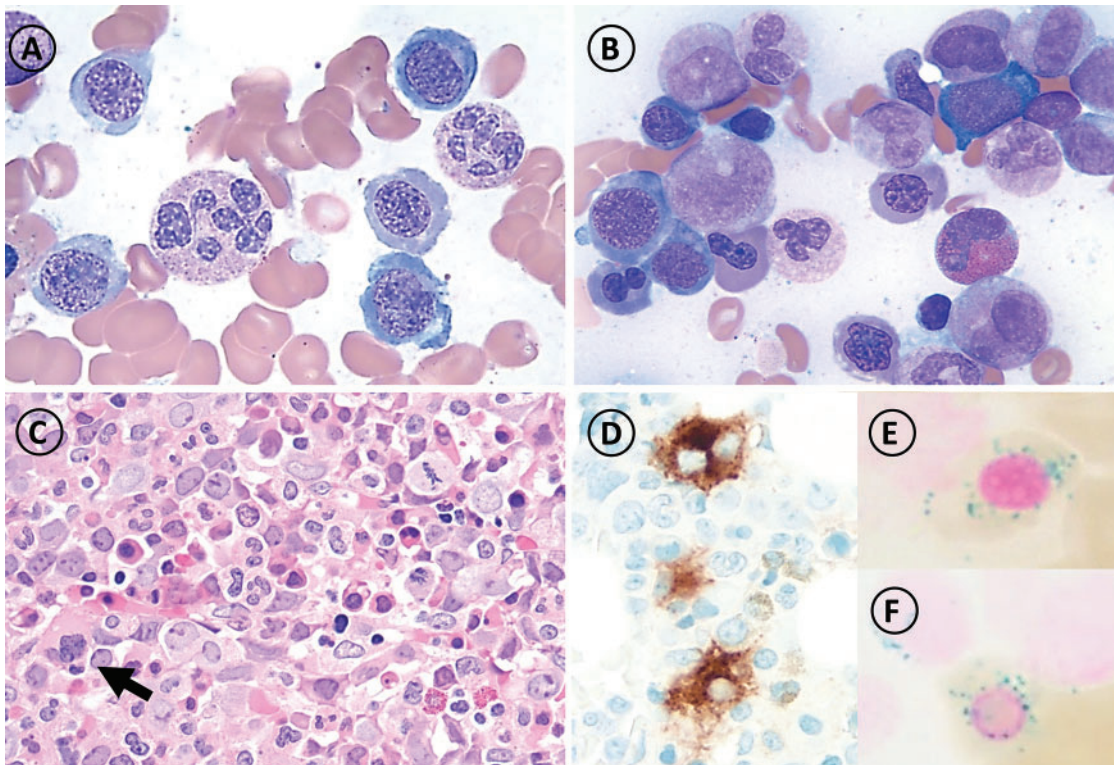

Figure 1. **A,B:** Bone marrow aspirate smears showing severe megaloblastic changes: nuclear-cytoplasmic dyssynchrony, binucleation, nuclear irregularity, and basophilic stippling in erythroid lineage cells, and also hypersegmentation, nuclear-cytoplasmic dyssynchrony, and giant metamyelocytes or band forms in granulocytes (Wright-Giemsa, $\times 1,000$). **C:** Bone marrow core biopsy showing hypercellularity, erythroid hyperplasia, left shift in maturation, and small dysplastic megakaryocytes (arrow) (hematoxylin and eosin, $\times 400$). **D:** Small dysplastic megakaryocytes highlighted by CD61 immunohistochemistry on the core biopsy. **E,F:** Increased ring sideroblasts in iron stain on the aspirate smears.

ductase is targeted by multiple drugs,^{5,13} which have the effect of decreasing available deoxythymidylate for DNA synthesis, resulting in megaloblastic anemia.

■ DRUG EFFECTS

Owing to vitamin fortification of common foods in developed countries, megaloblastic anemia related to vitamin deficiency is increasingly uncommon.^{2,14} However, this reduced incidence is offset by a growing list of drugs that can cause megaloblastic anemia by interfering with DNA synthesis in various ways.^{2,4,13}

Drugs that affect purine synthesis include^{2,13}:

- Immunosuppressants, eg, azathioprine and mycophenolate mofetil

- Chemotherapeutics, eg, purine analogues (fludarabine, cladribine, and thioguanine)
- Allopurinol, a xanthine oxidase inhibitor used to treat gout.

Drugs that affect pyrimidine synthesis include¹³:

- Immunomodulatory drugs, eg, leflunomide and teriflunomide
- Chemotherapeutics, eg, cytarabine, gemcitabine, and fluorouracil
- Methotrexate, an immunosuppressant and chemotherapeutic
- Sulfa drugs and trimethoprim.

Numerous drugs from multiple classes can reduce folate or vitamin B₁₂ absorption, although this rarely leads to clinically significant deficiency.

CASE 2:**A young woman with worsening anemia and family history of autoimmune disease**

A young woman, age 17, presented to the emergency department with headache and abdominal pain that had worsened over the previous month. She had sought medical care several times over the past 6 months with similar symptoms, when moderate anemia was attributed to iron deficiency from heavy menses (the most common cause of anemia in women of reproductive age). Family history was notable for her sister having autoimmune thyroid disease and type 1 diabetes mellitus. On additional questioning, she reported paresthesias in the hands. Physical examination revealed decreased proprioception and vibratory sense and a wide-based gait.

Results of initial testing were as follows:

- Hemoglobin 6.8 g/dL (down from 8.5 g/dL at her last visit)
 - Mean corpuscular volume 104.2 fL (elevated)
 - White blood cell count $6.91 \times 10^9/L$ (normal)
 - Platelet count $300 \times 10^9/L$ (normal)
 - Peripheral blood smear: several hypersegmented neutrophils with no left-shift in maturation (**Figure 2**).
- Further tests were performed:
- Direct antiglobulin test negative
 - Serum iron, ferritin, and total iron-binding capacity normal
 - Haptoglobin < 10 mg/dL (reference range 31–238)
 - Lactate dehydrogenase 4,131 U/L (135–214)
 - Relative reticulocytosis—reticulocyte count $48 \times 10^9/L$ (18–100); 2.6% (0.4%–2.0%).
 - Serum vitamin B₁₂ < 150 pg/mL (232–1,245)
 - Serum folate normal
 - Serum methylmalonic acid 8,361 nmol/L (79–376)

- Antiparietal cell antibody negative
- Anti-intrinsic factor antibody positive.

The laboratory and clinical findings were consistent with vitamin B₁₂ deficiency, and the presence of anti-intrinsic factor antibody confirmed the diagnosis of pernicious anemia. Although it tends to occur in older women, it is occasionally seen in young adults. A strong family history of autoimmune disease is common in patients with pernicious anemia.

She was also tested for the following:

- Serum thyroid-stimulating hormone level 6.72 $\mu U/mL$ (0.40–2.80)
- Free thyroxine 1.3 ng/dL (0.8–1.5)
- Thyroid peroxidase antibody 1,224 IU/mL (< 5.6).

These findings indicate she is at risk for developing symptomatic thyroid disease.

Treatment

Treatment was started with parenteral cyanocobalamin, at first with daily intramuscular 1,000- μg cyanocobalamin injections. Treatments were then weekly, then monthly, with rapid improvement of hematologic symptoms and slower but complete resolution of her neurologic symptoms.

Future considerations

Given the personal and family history of autoimmune disease, a diagnosis of polyglandular autoimmune syndrome should be considered. Extensive clinical and laboratory evaluation for other signs of autoimmune disease is warranted. Antiadrenal and GAD65 antibody testing should be performed to assess risk for developing adrenal insufficiency.

CLINICAL FEATURES

Vitamin B₁₂ deficiency causes hematologic and neuropsychiatric manifestations that may occur together or independently.^{15,16} Megaloblastic anemia due to folate deficiency and other causes shares the same hematologic manifestations as vitamin B₁₂ deficiency but lacks the neurologic features (see **Case 2**).^{4,7}

Hematologic features

The most common hematologic manifestation is megaloblastic anemia, which includes macrocytic erythrocytes in the peripheral blood and megaloblastic precursor cells in the bone

marrow that exhibit nuclear-to-cytoplasmic dyssynchrony.⁷ Ineffective erythropoiesis leads to intramedullary hemolysis, classically with high lactate dehydrogenase and undetectable haptoglobin, but without schistocytes in the peripheral blood.

Symptoms secondary to anemia include fatigue, shortness of breath, and poor exercise tolerance.

Neuropsychiatric features

Vitamin B₁₂ deficiency can cause subacute combined degeneration of the dorsal and lateral columns of the spinal cord. Patients may experience bilateral and symmetrical pares-

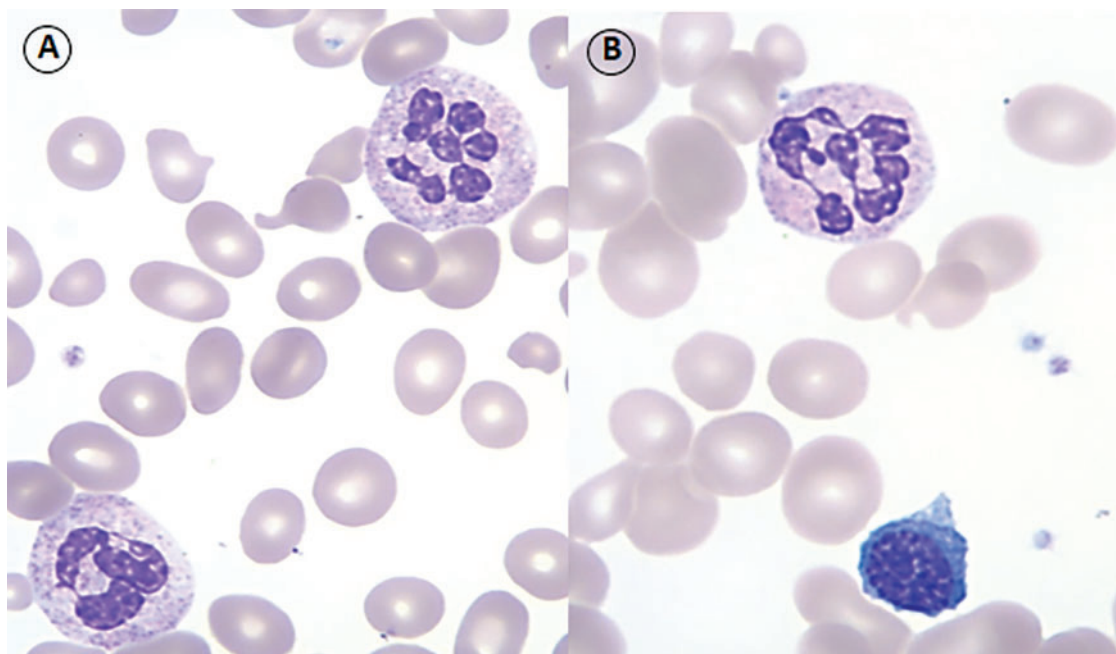

Figure 2. A,B: Two hypersegmented neutrophils (> 6 nuclear lobes) in a peripheral blood smear (Wright-Giemsa, $\times 1,000$).

thesia and decreased vibratory and positional sense. Psychiatric manifestations include memory loss, delirium, dementia, depression, mania, and hallucinations.^{15,17,18}

Atypical presentations

Although neuropsychiatric symptoms often develop after hematologic abnormalities, more than 25% of patients with neurologic manifestations of vitamin B₁₂ deficiency have either a normal hematocrit or a normal MCV.¹⁷

Why certain patients are prone to hematologic complications of vitamin deficiency and other patients have neurologic sequelae remains unclear, but those with underlying abnormalities such as pre-existing neurologic comorbidities or bone marrow failure conditions may be more likely to develop side effects related to those conditions.

Other findings

An increased risk of thrombosis is seen in vitamin B₁₂ and folate deficiency, possibly as a consequence of hyperhomocysteinemia.¹⁹ Atrophic glossitis (swollen, erythematous, smooth tongue) is a common, albeit nonspecific, finding in vitamin B₁₂ deficiency.

INITIAL EVALUATION

While there is no gold standard for diagnosing megaloblastic anemia, appropriate clinical and laboratory evaluation can usually establish the correct diagnosis.

History and physical examination

A complete history and physical examination are imperative. Targeted questions should cover the following areas²⁰:

- Diet—vegan or vegetarian?
- Surgical history—gastric or ileal resection?
- Gastrointestinal symptoms—celiac disease or gastritis?
- Neurologic symptoms such as paresthesias, numbness, ataxia, or gait disturbances?
- Medications—folate antagonists, chemotherapeutics?

Initial blood work

The complete blood cell count reveals anemia that is generally macrocytic (MCV > 100 fL). Anemia can be seen in isolation or with leukopenia or thrombocytopenia. Note that concurrent iron deficiency anemia can result in a normal MCV but increased red cell distribution width.

The peripheral blood smear shows morphologic changes in red blood cells (RBCs),

Diets lacking folate are rare in countries with vitamin fortification

including marked size variation (anisocytosis) and abnormal morphology (poikilocytosis), including macro-ovalocytes, teardrop cells, microcytes, and in severe cases, schistocytes, basophilic stippling, Howell-Jolly bodies, and nucleated RBCs.

Polychromasia is not typically present. In the setting of cytopenias and neurologic symptoms, absence of schistocytes excludes thrombotic thrombocytopenic purpura.

Hypersegmented neutrophils (ie, $\geq 1\%$ of neutrophils having 6 or more nuclear lobes, or $\geq 5\%$ of neutrophils with 5 nuclear lobes) in the setting of macrocytic anemia are considered specific for megaloblastic anemia and are rarely seen in other diseases.^{2,7}

Folate laboratory evaluation

Laboratory testing for suspected folate deficiency starts with evaluating serum or plasma folate. Fasting serum folate generally reflects tissue levels of folate; however, postprandial increases in folate occur and can cause falsely normal results in nonfasting samples.⁶ After a meal, increased serum folate occurs within 2 hours, then quickly returns to baseline. Falsely elevated folate levels can also be seen with sample hemolysis and vitamin B₁₂ deficiency. In the latter situation, inadequate vitamin B₁₂ causes folate to be trapped in the 5-methyltetrahydrofolate state.⁵

An alternative method of evaluating folate stores is RBC folate, which reflects the folate status of the prior 3 months and has the advantage of not being affected by recent dietary intake. Disadvantages include slower turn-around time and higher cost. Also, recent transfusion of RBCs can lead to inaccurate results, as it will reflect the folate level of the donor.

Vitamin B₁₂ laboratory evaluation

Specific laboratory evaluation for vitamin B₁₂ deficiency begins with total serum cobalamin levels.^{21,22} Vitamin B₁₂ levels lower than 200 pg/mL are highly suggestive of deficiency, although false-positive and false-negative results can happen. A normal cobalamin level makes deficiency unlikely, although it may occur in nitrous oxide exposure or abuse, which involves metabolically inactive vitamin B₁₂.⁷ In addition, in pernicious anemia, anti-intrinsic factor antibodies can interfere with vitamin B₁₂ assays, leading to falsely normal results.⁵ On

the other hand, pregnancy, drugs such as oral contraceptives and anticonvulsants, human immunodeficiency virus infection, and folate deficiency can falsely reduce vitamin B₁₂ levels.

For borderline cobalamin levels (200–400 pg/mL), additional laboratory testing, including serum methylmalonic acid and serum homocysteine levels, should be performed.⁵ Methylmalonic acid and homocysteine are intermediaries in vitamin B₁₂ metabolism and are increased in vitamin B₁₂ deficiency. Homocysteine is also elevated in folate deficiency and renal disease but methylmalonic acid is not, making it a more specific marker of vitamin B₁₂ deficiency.⁴

Vitamin B₁₂ deficiency secondary to increased intramedullary destruction of RBC precursors can cause undetectable haptoglobin levels and elevated lactate dehydrogenase and indirect bilirubin.

For suspected pernicious anemia, serologic testing for antiparietal cell and anti-intrinsic factor antibodies, as well as gastrin, are useful.¹⁰ Antiparietal cell antibodies in patients with autoimmune pernicious anemia demonstrate high sensitivity (81%) and specificity (90%), while anti-intrinsic factor antibodies have high specificity (100%) but low sensitivity (27%–50%). The combination of these 2 tests significantly increases their diagnostic performance, with 73% sensitivity and 100% specificity in pernicious anemia.^{23,24} Elevated gastrin is highly sensitive (85%) for pernicious anemia; however, it can also be elevated in Zollinger-Ellison syndrome, therapy with proton pump inhibitors or histamine 2 receptor blockers, *Helicobacter pylori* infection, or renal failure.^{4,24}

SPECIAL TESTING

Neuroimaging for atypical cases

Neuroimaging is unnecessary for patients with a classic clinical presentation of vitamin B₁₂ deficiency. However, in suspected cases without hematologic manifestations, magnetic resonance imaging is indicated. The most consistent finding in vitamin B₁₂ deficiency is a symmetric, abnormally increased T2 signal intensity, involving the posterior or lateral columns (or both) in the cervical and thoracic spinal cord.¹⁴

Lack of intrinsic factor secondary to pernicious anemia is the cause of vitamin B₁₂ deficiency in most cases

Bone marrow aspiration and biopsy

If vitamin deficiency or drug effects cannot be determined clinically and by laboratory testing as the cause of anemia, bone marrow biopsy may provide useful information. In megaloblastic anemia, the bone marrow shows the following:

- Hypercellularity for age
- Erythroid predominance, with a decreased myeloid-to-erythroid ratio
- A left-shift in hematopoietic maturation.

Megaloblastic changes are best appreciated with bone marrow aspirate smears using Wright-Giemsa stain. The typical findings in the erythroid lineage include increased overall size and nuclear-cytoplasmic dyssynchrony (ie, a large, immature-appearing nucleus with an open chromatin pattern accompanied by a mature-appearing cytoplasm).⁷ Findings are also apparent in the granulocytic lineage, as seen by giant metamyelocytes and bands.⁷ Hypersegmented neutrophils can be seen in either peripheral blood or bone marrow smears. Occasionally, megakaryocytes are also affected, with large forms having hyperlobation and decreased cytoplasmic granularity.

In severe vitamin deficiency, dysplastic features can be observed, most often involving the erythroid lineage in the form of nuclear irregularities, eg, binucleation, multinucleation, nuclear fragmentation, and nuclear budding, which resemble features seen in myelodysplastic syndrome (see “Differential diagnosis” below).

Severe ineffective hematopoiesis can markedly increase iron stores (detectable with iron stain), although ring sideroblasts are rarely seen in megaloblastic anemia.

Gastric biopsy

Gastric biopsy can confirm chronic atrophic autoimmune gastritis.

■ DIFFERENTIAL DIAGNOSIS

Establishing the correct diagnosis of megaloblastic anemia is paramount, as the treatment and prognosis for different conditions can be vastly different. The differential diagnosis includes conditions that cause nonmegaloblastic macrocytic anemia, such as medication effects, ethanol abuse, hypothyroidism, liver disease, and post-splenectomy status. A

detailed clinical and medication history and laboratory findings, including vitamin B₁₂ and folate levels, can help determine the correct diagnosis.

Megaloblastic anemia can also mimic malignant conditions. Cytopenias, combined with severe megaloblastic findings in the bone marrow, overlap with the neoplastic processes of low-grade myelodysplastic syndrome or acute myeloid leukemia.^{3,25,26} Diagnostic considerations include myelodysplastic syndrome with excess blasts and erythroid predominance, as well as pure erythroid leukemia (ie, a neoplastic proliferation of immature erythroid cells with > 80% erythroids and > 30% proerythroblasts) without increased myeloid blasts.²⁷

Although myelodysplastic syndrome and severe megaloblastic anemia have overlapping features, careful morphologic evaluation of the bone marrow aspirate and biopsy can identify differentiating characteristics. Dysplastic features characteristic of myelodysplastic syndrome that are not typical of megaloblastic anemia include the following:

- Hyposegmentation or hypogranulation of granulocytes
- Hypolobation or small forms of megakaryocytes
- Hypogranular platelets
- Increased blasts.

Laboratory findings, including vitamin B₁₂ and folate levels, conventional cytogenetics, and next-generation sequencing, can also help distinguish the 2 entities.²⁶ Identifying an acquired clonal abnormality, such as a myelodysplastic syndrome-associated cytogenetic abnormality or mutation, would strongly support a neoplastic process.

■ TREAT UNDERLYING PROBLEM

After establishing the diagnosis, treatment should be initiated promptly. Treatment is specific to the underlying condition and usually involves supplementing the deficient vitamin. With either vitamin B₁₂ or folate supplementation, the rapid bone marrow response can push borderline iron stores into deficiency, so patients should be monitored for iron and provided with supplementation as needed. Megaloblastic anemia secondary

Vitamin B₁₂ deficiency causes hematologic and neuropsychiatric manifestations

TABLE 3

Estimated cost of treatment per month for vitamin B₁₂ and folate deficiency^a

Formulation		Dose	Cost per month
Vitamin B ₁₂	Intramuscular injection	1,000 µg/mL, single vial of 1 mL	\$5–\$15
	Oral	1,000 µg/pill, 30 pills per month	\$2–\$5
	Nasal spray	500 µg/spray, single spray per day, carton of 4	\$500–\$640
	Sublingual lozenges	3,000 µg/lozenge, single lozenge per day, ~ 30 lozenges per month	\$5
Folic acid		1 mg/pill, 30 pills per month	\$3–\$5

^aThe dose and cost are adapted from GoodRx.com.

to drug effect is best treated by stopping the causative agent if feasible.

Generally, response to therapy is rapid, with hemoglobin levels improving within a week. Neurologic symptoms of vitamin B₁₂ deficiency generally resolve more slowly than hematologic symptoms and may not resolve completely.

■ FOLATE SUPPLEMENTATION

Megaloblastic anemia secondary to folate deficiency is generally treated with oral folate, as it is most often caused by dietary deficiency rather than malabsorption. For supplementation and treatment, it is available as either of the following:

- The synthetic form, known as folic acid or pteroylglutamic acid
- The naturally occurring form, folinic acid.

Folate deficiency is typically treated with oral folic acid 1 to 5 mg per day.²⁸ This dosage is more than the recommended dietary allowance of 400 µg per day, thereby allowing for adequate repletion even in the setting of malabsorption. Treatment is continued for the duration of hematologic recovery or until the cause of deficiency is addressed. In patients with malabsorption, treatment is continued indefinitely.

■ VITAMIN B₁₂ SUPPLEMENTATION

Prompt treatment is particularly important for patients with vitamin B₁₂ deficiency in order to prevent neurologic symptoms from becoming permanent.

Multiple supplementation options are available, with the choice depending on clinical and nonclinical factors. All forms are generally well tolerated, but adverse reactions such as hypersensitivity have been reported.^{28,29}

Formulations vary

Vitamin B₁₂ can be supplemented in different forms; noted preferences vary worldwide: cyanocobalamin in the United States, hydroxycobalamin in Europe, and methylcobalamin in Asia.³⁰ Although all forms are well absorbed, hydroxycobalamin may be best for those with inherited errors of cobalamin metabolism. Cyanocobalamin is more expensive but appears to be more stable for oral supplementation.

Vitamin B₁₂ is available as a pill, sublingual lozenge, intranasal spray, and intramuscular injection. Oral and intramuscular administration are the most widely studied and used.

Oral vs intramuscular vitamin B₁₂

About 1.2% of oral cobalamin is passively absorbed unbound, while the remainder requires intrinsic factor to be absorbed in the ileum.³¹ Eussen et al³² found that high-dose oral vitamin B₁₂ (> 200 × the recommended dietary allowance of 2.4 µg/day) produces adequate reductions in methylmalonic acid. However, despite multiple studies demonstrating the effectiveness of oral vitamin B₁₂ even in pernicious anemia, a 2018 Cochrane review³³ found a lack of data demonstrating equivalence to intramuscular administration, mainly due to a limited number of quality randomized studies.

Hypersegmented neutrophils in the setting of macrocytic anemia are considered specific for megaloblastic anemia

The most common oral dosage is 1,000 to 2,000 µg daily, compared with 1,000 µg intramuscularly daily for 7 days, then weekly for a month, then monthly thereafter.³⁴

Advantages of intramuscular administration include improved adherence and less-frequent dosing during the monthly maintenance stage of treatment. As intramuscular administration avoids reliance on gastrointestinal tract absorption, it is particularly useful in patients who have undergone bowel surgeries or in patients with severe neurologic impairments who need optimal and quick repletion of vitamin B₁₂. Unless the patient self-administers it, the main disadvantages are the inconvenience and increased costs associated with receiving it at a medical facility. Actual monthly costs of oral and intramuscular formulations are otherwise similar (Table 3).³⁵

In general, mild vitamin B₁₂ deficiency should be treated with oral dosing, reserving intramuscular dosing for patients with significant neurologic symptoms, adherence issues, or extensive gastric or bowel resections. Patients with neurologic symptoms should have frequent injections until neurologic symptoms have disappeared and undergo more extended treatment if symptoms are severe.

Intranasal

Given the variable absorption of intranasal supplementation, closer clinical and serum methylmalonic acid monitoring is indicated to ensure therapeutic response. If the response is inadequate, switching to the intramuscular route should be considered.

Monitoring

There is no standard approach to monitoring response. Symptoms of anemia usually improve fairly quickly, but neurologic symptoms tend to resolve slowly or incompletely. The

severity of neurologic symptoms at diagnosis may be predictive of outcome.^{3,36}

Serum vitamin B₁₂ levels fluctuate significantly with the timing of oral or intramuscular dosing, making testing of little value except in diagnosis. Serum methylmalonic acid levels do not necessarily correlate well with clinical improvement, as patients sometimes continue to report symptoms after levels have normalized. Therefore, a combination of clinical and laboratory testing is used to monitor therapy response.

Laboratory testing should include complete blood cell and reticulocyte counts. The reticulocyte count should increase after approximately 2 to 3 days, peaking at 5 to 7 days.³⁷ We recommend checking a complete blood cell count and reticulocyte count 4 weeks after the initiation of vitamin B₁₂ therapy. The time point will also give an opportunity to reassess the symptoms and plan a transition to less-frequent dosing, if the response is adequate.

Hemoglobin typically starts increasing in a week, with expected complete normalization in 4 to 8 weeks.³⁷ Delayed or incomplete response should prompt further evaluation for other causes of anemia, including iron deficiency. In their dose-finding study, Eussen et al³² reported absolute reductions of serum methylmalonic acid concentrations of at least 0.22 µmol/L at initial testing at 8 weeks and also at 16 weeks. Although the expected reduction of methylmalonic acid level is not standardized to vitamin B₁₂ dosage, evidence nevertheless supports monitoring methylmalonic acid levels to assess response to B₁₂ supplementation, especially in patients with pernicious anemia.^{32,37} We recommend doing this at 4 weeks after initiation and on follow-up every 6 months to a year, as long as the complete blood cell count remains normal and there are no new symptoms. ■

**Testing
for suspected
folate
deficiency
starts with
serum or
plasma folate**

REFERENCES

1. Seppä K, Heinilä K, Sillanaukee P, Saarni M. Evaluation of macrocytosis by general practitioners. *J Stud Alcohol* 1996; 57(1):97–100. doi:10.15288/jsa.1996.57.97
2. Aslinia F, Mazza JJ, Yale SH. Megaloblastic anemia and other causes of macrocytosis. *Clin Med Res* 2006; 4(3):236–241. PMID:16988104
3. Steensma DP. Dysplasia has a differential diagnosis: distinguishing genuine myelodysplastic syndromes (MDS) from mimics, imitators, copycats and impostors. *Curr Hematol Malig Rep* 2012; 7(4):310–320. doi:10.1007/s11899-012-0140-3
4. Stabler SP. Clinical practice. Vitamin B₁₂ deficiency. *N Engl J Med* 2013; 368(2):149–160. doi:10.1056/NEJMcp1113996
5. Green R, Datta Mitra A. Megaloblastic anemias: nutritional and other causes. *Med Clin North Am* 2017; 101(2):297–317. doi:10.1016/j.mcna.2016.09.013
6. Sobczynska-Malefora A, Harrington DJ. Laboratory assessment of folate (vitamin B9) status. *J Clin Pathol* 2018; 71(11):949–956. doi:10.1136/jclinpath-2018-205048
7. Green R. Vitamin B₁₂ deficiency from the perspective of a practicing hematologist. *Blood* 2017; 129(19):2603–2611. doi:10.1182/blood-2016-10-569186
8. Institute of Medicine (US) Standing Committee on the Scientific Evaluation of Dietary Reference Intakes and its Panel on Folate,

- other B Vitamins, and Choline. Dietary Reference intakes for Thiamin, Riboflavin, Niacin, Vitamin B₆, Folate, Vitamin B₁₂, Pantothenic Acid, Biotin, and Choline. Washington, DC: National Academies Press (US); 1998.
9. Schjonsby H. Vitamin B₁₂ absorption and malabsorption. *Gut* 1989; 30(12):1686–1691. doi:10.1136/gut.30.12.1686
 10. Bizzaro N, Antico A. Diagnosis and classification of pernicious anemia. *Autoimmun Rev* 2014; 13(4–5):565–568. doi:10.1016/j.autrev.2014.01.042
 11. Coati I, Fassan M, Farinati F, Graham DY, Genta RM, Rugge M. Autoimmune gastritis: pathologist's viewpoint. *World J Gastroenterol* 2015; 21(42):12179–12189. doi:10.3748/wjg.v21.i42.12179
 12. Cavalcoti F, Zilli A, Conte D, Massironi S. Micronutrient deficiencies in patients with chronic atrophic autoimmune gastritis: a review. *World J Gastroenterol* 2017; 23(4):563–572. doi:10.3748/wjg.v23.i4.563
 13. Hesdorffer CS, Longo DL. Drug-induced megaloblastic anemia. *N Engl J Med* 2015; 373(17):1649–1658. doi:10.1056/NEJMra1508861
 14. Briani C, Dalla Torre C, Citton V, et al. Cobalamin deficiency: clinical picture and radiological findings. *Nutrients* 2013; 5(11):4521–4539. doi:10.3390/nu5114521
 15. Lachner C, Steinle NJ, Regenold WT. The neuropsychiatry of vitamin B₁₂ deficiency in elderly patients. *J Neuropsychiatry Clin Neurosci* 2012; 24(1):5–15. doi:10.1176/appi.neuropsych.11020052
 16. Wang YH, Yan F, Zhang WB, et al. An investigation of vitamin B₁₂ deficiency in elderly inpatients in neurology department. *Neurosci Bull* 2009; 25(4):209–215. doi:10.1007/s12264-009-0224-9
 17. Lindenbaum J, Heaton EB, Savage DG, et al. Neuropsychiatric disorders caused by cobalamin deficiency in the absence of anemia or macrocytosis. *N Engl J Med* 1988; 318(26):1720–1728. doi:10.1056/NEJM198806303182604
 18. Hector M, Burton JR. What are the psychiatric manifestations of vitamin B₁₂ deficiency? *J Am Geriatr Soc* 1988; 36(12):1105–1112. doi:10.1111/j.1532-5415.1988.tb04397.x
 19. Remacha AF, Souto JC, Pinana JL, et al. Vitamin B₁₂ deficiency, hyperhomocysteinemia and thrombosis: a case and control study. *Int J Hematol* 2011; 93(4):458–464. doi:10.1007/s12185-011-0825-8
 20. Gnanaraj J, Parnes A, Francis CW, Go RS, Takemoto CM, Hashmi SK. Approach to pancytopenia: diagnostic algorithm for clinical hematologists. *Blood Rev* 2018; 32(5):361–367. doi:10.1016/j.blre.2018.03.001
 21. Hunt A, Harrington D, Robinson S. Vitamin B₁₂ deficiency. *BMJ* 2014; 349:g5226. doi:10.1136/bmj.g5226
 22. Oberley MJ, Yang DT. Laboratory testing for cobalamin deficiency in megaloblastic anemia. *Am J Hematol* 2013; 88(6):522–526. doi:10.1002/ajh.23421
 23. Lahner E, Norman GL, Severi C, et al. Reassessment of intrinsic factor and parietal cell autoantibodies in atrophic gastritis with respect to cobalamin deficiency. *Am J Gastroenterol* 2009; 104(8):2071–2079. doi:10.1038/ajg.2009.231
 24. Dacha S, Razvi M, Massaad J, Cai Q, Wehbi M. Hypergastrinemia. *Gastroenterol Rep (Oxf)* 2015; 3(3):201–208. doi:10.1093/gastro/gov004
 25. Bastida JM, Lopez-Godino O, Vicente-Sanchez A, et al. Hidden myelodysplastic syndrome (MDS): a prospective study to confirm or exclude MDS in patients with anemia of uncertain etiology. *Int J Lab Hematol* 2019; 41(1):109–117. doi:10.1111/ijlh.12933
 26. Wang SA, Hasserjian RP. Acute erythroleukemias, acute megakaryoblastic leukemias, and reactive mimics: a guide to a number of perplexing entities. *Am J Clin Pathol* 2015; 144(1):44–60. doi:10.1309/AJCPRKYAT6EZQHC7
 27. Swerdlow SH, Campos E, Harris NL, et al, eds. WHO Classification of Tumours of Haematopoietic and Lymphoid Tissues. WHO Classification of Tumours, Revised 4th ed, vol 2. Lyon; 2017.
 28. Devalia V, Hamilton MS, Molloy AM; British Committee for Standards in Haematology. Guidelines for the diagnosis and treatment of cobalamin and folate disorders. *Br J Haematol* 2014; 166(4):496–513. doi:10.1111/bjh.12959
 29. Carmel R. How I treat cobalamin (vitamin B₁₂) deficiency. *Blood* 2008; 112(6):2214–2221. doi:10.1182/blood-2008-03-040253
 30. Obeid R, Fedosov SN, Nexø E. Cobalamin coenzyme forms are not likely to be superior to cyano- and hydroxyl-cobalamin in prevention or treatment of cobalamin deficiency. *Mol Nutr Food Res* 2015; 59(7):1364–1372. doi:10.1002/mnfr.201500019
 31. Berlin R, Berlin H, Brante G, Pilbrant A. Vitamin B₁₂ body stores during oral and parenteral treatment of pernicious anaemia. *Acta Med Scand* 1978; 204(1–2):81–84. doi:10.1111/j.0954-6820.1978.tb08402.x
 32. Eussen SJ, de Groot LC, Clarke R, et al. Oral cyanocobalamin supplementation in older people with vitamin B₁₂ deficiency: a dose-finding trial. *Arch Intern Med* 2005; 165(10):1167–1172. doi:10.1001/archinte.165.10.1167
 33. Wang H, Li L, Qin LL, Song Y, Vidal-Alaball J, Liu TH. Oral vitamin B₁₂ versus intramuscular vitamin B₁₂ for vitamin B₁₂ deficiency. *Cochrane Database Syst Rev* 2018; 3:CD004655. doi:10.1002/14651858.CD004655.pub3
 34. Chan CQ, Low LL, Lee KH. Oral vitamin B₁₂ replacement for the treatment of pernicious anemia. *Front Med (Lausanne)* 2016; 3:38. doi:10.3389/fmed.2016.00038
 35. Vidal-Alaball J, Butler CC, Potter CC. Comparing costs of intramuscular and oral vitamin B₁₂ administration in primary care: a cost-minimization analysis. *Eur J Gen Pract* 2006; 12(4):169–173. doi:10.1080/14017430601049449
 36. Vasconcelos OM, Poehm EH, McCarter RJ, Campbell WW, Quezado ZM. Potential outcome factors in subacute combined degeneration: review of observational studies. *J Gen Intern Med* 2006; 21(10):1063–1068. doi:10.1111/j.1525-1497.2006.00525.x
 37. Hillman RS, Adamson J, Burka E. Characteristics of vitamin B₁₂ correction of the abnormal erythropoiesis of pernicious anemia. *Blood* 1968; 31(4):419–432. PMID:5646056

Address: Heesun J. Rogers, MD, PhD, Department of Laboratory Medicine, L-30, Cleveland Clinic, 9500 Euclid Avenue, Cleveland, OH 44195; rogersj5@ccf.org