

MICHAEL CHEW, MD

Department of Internal Medicine,
University of California Davis
Sacramento

PAUL ARONOWITZ, MD

Department of Internal Medicine,
University of California Davis,
Sacramento

Primary livedo reticularis of the abdomen



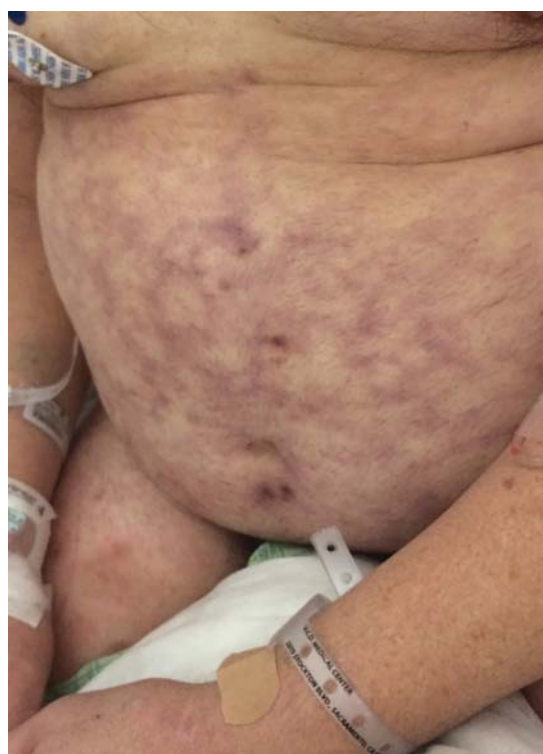

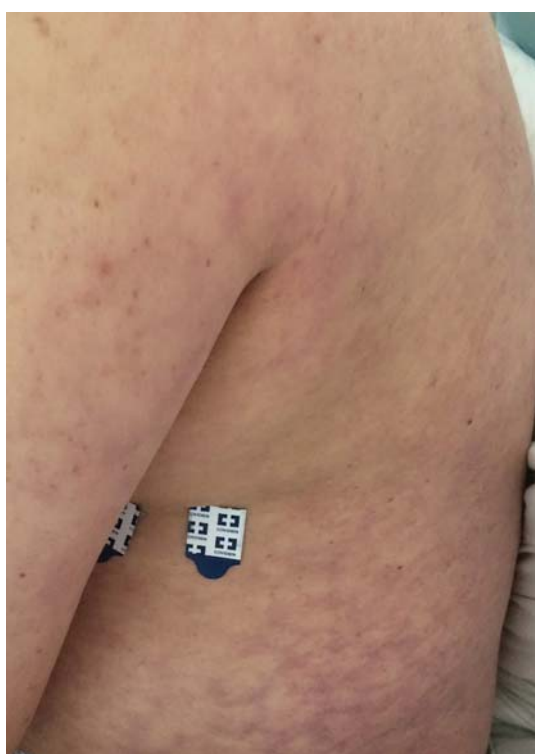

The lesions resolved without definitive therapy by day 3

Figure 1. On hospital day 2, the patient developed macular, violaceous lesions with a reticular pattern on the abdomen and back. The extensive distribution of the lesions prompted an evaluation for an underlying systemic condition.

A 53-YEAR-OLD MAN presented with acute altered mental status secondary to methamphetamine intoxication. On hospital day 2, he developed macular, violaceous skin lesions with interconnecting rings on his abdomen and back, consistent with livedo reticularis (**Figure 1**). The extensive distribution of the lesions on the abdomen raised concern for underlying disease.

Livedo reticularis can be the manifestation of a wide range of conditions: hematologic and hypercoagulable states, embolic events, connective tissue disease, infection, vasculitis, malignancy, neurologic and endocrine conditions, and medication effects.¹ Our patient had no recent history of vascular procedures or peripheral eosinophilia to suggest cholesterol embolization, and he had not recently started taking any new medications. His current medications included aspirin 81 mg, atorvastatin 40 mg, amlodipine 10 mg, and insulin glargine

doi:10.3949/ccjm.85a.17047

LIVEDO RETICULARIS

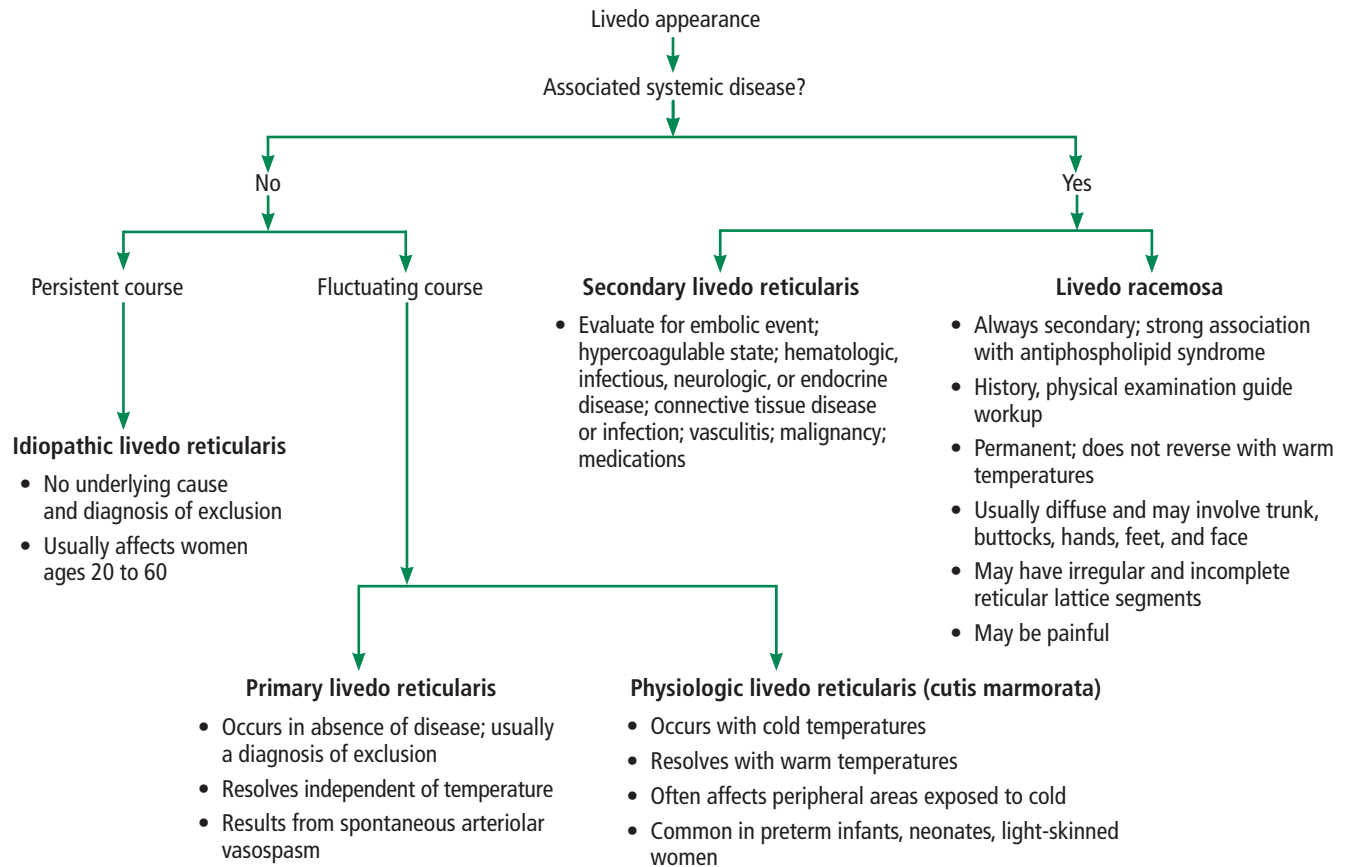

Figure 2. Algorithmic approach to the workup of livedo reticularis.

Adapted from information in References 1 and 4.

20 units. Tests for cryoglobulin and antiphospholipid antibodies were negative. There was no evidence of malignancy, and evaluations for infectious and autoimmune diseases were negative.

Biopsy study of a skin lesion showed features consistent with livedo reticularis, with no evidence of vasculitis. The lesions resolved without definitive therapy by hospital day 3. This, in addition to other features of the lesions (eg, uniformity, unbroken reticular segments) and the extensive negative workup for systemic disease, suggested primary livedo reticularis.

CAUSES, TYPES, SUBTYPES

Livedo reticularis results from changes in the cutaneous microvasculature, composed of central arterioles that drain into an interconnecting, netlike venous plexus.^{1,2} Conditions such as arteriolar deoxygenation and venous plexus venodilation that result in a prominent

venous plexus can give rise to clinical livedo reticularis.³

Livedo reticularis is divided into 2 broad categories depending on whether it is associated with systemic disease or not (**Figure 2**).^{3,4} In the absence of systemic symptoms, it can be further divided into 3 subcategories: idiopathic, physiologic, and primary.¹ It is considered idiopathic if it is persistent, whereas physiologic and primary forms have a fluctuating course.⁴ Physiologic livedo reticularis often occurs in the periphery due to exposure to cold temperatures that cause vasospasm that resolves in warm temperatures.

Primary livedo reticularis is thought to occur from spontaneous arteriolar vasospasm. It is a diagnosis of exclusion. An evaluation for underlying disease is important, as livedo reticularis can be associated with the range of conditions listed above.

In our patient, methamphetamine was considered a possible cause, but the findings

of livedo reticularis were delayed and persisted longer than expected if they were drug-related.

Livedo racemosa

Distinguishing livedo reticularis from livedo racemosa is important. Livedo racemosa is always secondary and is often associated with antiphospholipid syndrome. It is present in 25% of cases of primary antiphospholipid syndrome and in up to 70% of cases of antiphospholipid

syndrome associated with systemic lupus erythematosus.⁵ The reticular pattern of livedo racemosa is permanent and often has irregular and incomplete segments of reticular lattice, with a distribution that is more generalized, involving the trunk or buttocks (or both) in addition to the extremities.^{3,4} Consequently, a thorough history and physical examination are needed to guide additional workup. ■

REFERENCES

1. **Gibbs MB, English JC 3rd, Zirwas MJ.** Livedo reticularis: an update. *J Am Acad Dermatol* 2005; 52:1009–1019.
2. **Kraemer M, Linden D, Berlit P.** The spectrum of differential diagnosis in neurological patients with livedo reticularis and livedo racemosa. A literature review. *J Neurol* 2005; 252:1155–1166.
3. **Uthman IW, Khamashta MA.** Livedo racemosa: a striking dermatological sign for the antiphospholipid syndrome. *J Rheumatol* 2006; 33:2379–2382.
4. **Dean SM.** Livedo reticularis and related disorders. *Curr Treat Options Cardiovasc Med* 2011; 13:179–191.
5. **Chadachan V, Dean SM, Eberhardt RT.** Cutaneous changes in peripheral arterial vascular disease. In: Goldsmith LA, Katz SI, Gilchrist BA, Paller AS, Leffell DJ, Wolff K, eds. *Fitzpatrick's Dermatology in General Medicine*. 8th ed. New York, NY: McGraw-Hill Education; 2012.

ADDRESS: Michael Chew, MD, Department of Internal Medicine, University of California Davis, 4150 V Street, Ste. 3400, Sacramento, CA 95817; mtchew@ucdavis.edu