

# TABLE OF CONTENTS

## FROM THE EDITOR .....

### **Deprescribing:** 179

#### **When trying for less is more**

We should periodically revisit the goals and rationale for all prescribed medications.

B.F. MANDELL

## THE CLINICAL PICTURE.....

### **Primary livedo reticularis of the abdomen** 181

Livedo reticularis can be the manifestation of a wide range of conditions—or not.

M. CHEW AND P. ARONOWITZ

## THE CLINICAL PICTURE.....

### **Methemoglobinemia in an HIV patient** 186

He had restarted his home dapsone prophylaxis, but his dyspnea worsened and his urine became dark.

R. RAIKER, W.C. LIPPERT, AND R. CHADHA

## THE CLINICAL PICTURE.....

### **Ascites from intraperitoneal urine leakage after pelvic radiation** 188

Six years earlier, the patient had undergone hysterectomy and chemoradiotherapy for cervical cancer.

T. FUJIKAWA AND Y. TOKUDA

## 1-MINUTE CONSULT .....

### **Hypertension in older adults:** 193 **What is the target blood pressure?**

Goal: systolic pressure below 130 mm Hg if the patient can take multiple medications and be followed closely.

A. GARG AND B.J. MESSINGER-RAPPORT

## CME CREDIT IM BOARD REVIEW.....

### **A 67-year-old woman with bilateral hand numbness** 200

Her history includes type 2 diabetes mellitus, dyslipidemia, hypertension, diastolic heart failure, and thyroid surgery.

S.S. RADWAN, K.M. HAMO, AND A.A. ZAYED

CONTINUED ON PAGE 178

CLEVELAND  
CLINIC  
JOURNAL OF  
MEDICINE

## Online Features

### Access

*Cleveland Clinic Journal of Medicine* content is readily available to all and is free of charge at [www.ccjm.org](http://www.ccjm.org). On your first visit, we will ask you to take a few minutes to register, but subsequent visits will be unencumbered except for an occasional request for your e-mail address when you visit using another device (eg, mobile phone, tablet).

### Services

- Navigate quickly to articles in current and past issues via links on the home page and pull-down menus at the top of the page. Use the search function to find a specific article, or browse by topic or article type.
- Continuing medical education activities are accessible from article links and from a CME pull-down menu on the home page. Participation is free.
- Follow links on the home page to news, summaries of recent scientific meetings, and interactive quizzes.
- Click on the PDF symbol at the top of any online article to read, download, or print the article in PDF format.

### Social Networking

To post a *CCJM* article to Facebook or Twitter, just click on the icon at the top of any online article.

[www.ccjm.org](http://www.ccjm.org)

**CME CREDIT REVIEW** ..... 209

**Alzheimer dementia:  
Starting, stopping drug therapy**

It is reasonable to consider discontinuing therapy when a patient has progressed to advanced dementia.

L.D. KIM AND R.M. FACTORA

**CME CREDIT REVIEW** ..... 215

**Primary care management  
of chronic pelvic pain in women**

While referral may eventually be indicated, primary care doctors can take steps to diagnose and manage the condition.

R. BONNEMA, M. McNAMARA, J. HARSH, AND E. HOPKINS

**CME CREDIT REVIEW** ..... 224

**Which test for CAD should be used  
in patients with left bundle branch block?**

CT angiography is the first-line test in those under 65; for older patients there are SPECT and dobutamine echocardiography.

B. XU, P. CREMER, W. JABER, S. MOIR, S.C. HARB, AND L.L. RODRIGUEZ

**CME CREDIT REVIEW** ..... 231

**Acute cardiorenal syndrome:  
Mechanisms and clinical implications**

Volume overload is central to its pathogenesis, and accurate assessment of volume status is critical.

G.S. THIND, M. LOEHRKE, AND J.L. WILT



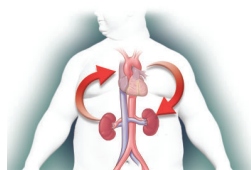

**EDITORIAL** ..... 240

**Hemodynamically, the kidney is at the heart  
of cardiorenal syndrome**

In heart failure, the heart and the kidneys share a rocky relationship.

J.L. GRODIN

**DEPARTMENTS** ..... 189

**Correction**

Errors occurred in: Bartholomew JR. Update on the management of venous thromboembolism. *Cleve Clin J Med* 2017; 84(suppl 3): 39–46.

**CME Calendar**

**CME instructions**

# Upcoming Features

■ **Female athlete triad:  
It takes a team**

■ **Gallstones:  
Intervene or observe?**

■ **Should we supplement  
calcium and vitamin D?**

■ **Troponin elevation:  
Not just in acute  
coronary syndrome**

■ **Genitourinary syndrome  
of menopause:  
A proactive approach**

■ **Renal disease in surgical  
patients:  
Minimizing the impact**

■ **Hypertrophic  
cardiomyopathy:  
It's complicated**



DEDICATED TO LIFELONG LEARNING  
**CLEVELAND  
CLINIC  
JOURNAL OF  
MEDICINE**