

## Online Features

### Access

Cleveland Clinic Journal of Medicine content is readily available to all and is free of charge at [www.ccjm.org](http://www.ccjm.org). On your first visit, we will ask you to take a few minutes to register, but subsequent visits will be unencumbered except for an occasional request for your e-mail address when you visit using another device (eg, mobile phone, tablet).

### Services

- Navigate quickly to articles in current and past issues via links on the home page and pull-down menus at the top of the page. Use the search function to find a specific article, or browse by topic or article type.
- Continuing medical education activities are accessible from article links and from a CME pull-down menu on the home page. Participation is free.
- Follow links on the home page to news, summaries of recent scientific meetings, and interactive quizzes.
- Click on the PDF symbol at the top of any online article to read, download, or print the article in PDF format.

### Social Networking

To post a CCJM article to Facebook or Twitter, just click on the icon at the top of any online article.

[www.ccjm.org](http://www.ccjm.org)

JULY 2016

## TABLE OF CONTENTS

### FROM THE EDITOR

#### LGBT care: 477 There has been progress

A tectonic shift has taken place in how we perceive and interact with lesbian, gay, bisexual, and transgender people.

B.F. MANDELL

### THE CLINICAL PICTURE

#### A serpiginous, itchy rash on the foot 494

Cutaneous larva migrans is caused by helminth larvae, usually parasites of the small intestines of cats and dogs.

E. GÓMEZ-MOYANO, L.M. PILAR, S.B. SIMONSEN, AND A. VERA-CASAÑO

### SMART TESTING

#### Are we causing anemia 496 by ordering unnecessary blood tests?

Iatrogenic anemia from blood draws is common, serious, and unnecessary.

C. LUTZ AND H.J. CHO

### 1-MINUTE CONSULT

#### A female liver transplant recipient asks: 498 Can I become pregnant?

Pregnancy is possible, but not immediately after transplant, and it involves risks.

L. CHELALA, G. ILAIWY, AND I.A. HANOUNEH

### THE CLINICAL PICTURE

#### Ovarian hyperstimulation syndrome 504 as a complication of molar pregnancy

An 18-year-old woman, 14 weeks pregnant, presented with bleeding, cramping, and a fundal height of 23 cm.

K. ALHALABI, B.S. LAMPL, AND G. BEHR

### REVIEW

#### Alpha-1 antitrypsin deficiency: 507 An underrecognized, treatable cause of COPD

Known cases of this common genetic disease are just the tip of the iceberg.

J.K. STOLLER



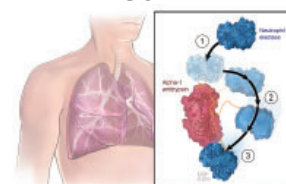

CONTINUED ON PAGE 486

**CME CREDIT REVIEW** ..... **515**

**Detecting cancer:  
Pearls for the primary care physician**

Primary care physicians play a vital role in detecting cancers at earlier stages.

S.B. ZEICHNER AND A.J. MONTERO

**CME CREDIT REVIEW** ..... **524**

**Premature ventricular contractions:  
Reassure or refer?**

Many patients need only reassurance and do not need to see a cardiologist.

B. AKDEMIR, H. YARMOHAMMADI, M. CHADI ALRAIES, AND W.O. ADKISSON

**CME CREDIT REVIEW** ..... **531**

**Best practices in LGBT care:  
A guide for primary care physicians**

Myths, disparities, and a step-by-step approach to the care of lesbian, gay, bisexual, and transgender patients.

M.C. McNAMARA AND H. NG

**REVIEW** ..... **542**

**The evolution of office notes and the  
electronic medical record: The CAPS note**

CAPS—concern, assessment, plan, and supporting data—improves on the SOAP format.

J.F. STYRON AND P.J. EVANS

**DEPARTMENTS** .....

**CME Calendar** ..... **478**

**Letters to the Editor** ..... **487**

Readers comment on the Systolic Blood Pressure Intervention Trial (March 2016).

**CME Test Directions** ..... **Inside back cover**

# Upcoming Features

- Dual antiplatelet therapy: How long to continue?
- Is TSH enough to monitor thyroid disease?
- Hormone therapy: Is there a time limit?
- Renal anemia: Treat, but not too aggressively
- Thrombotic thrombocytopenic purpura: Role of ADAMTS13
- Dermatologic signs of nutritional deficiencies
- Information management for the busy clinician
- The ABCs of heart failure
- Stable ischemic heart disease: When to revascularize

