

# TABLE OF CONTENTS

## FROM THE EDITOR

### An uncommon syndrome makes us reflect on our approach to diagnosis 609

Antisynthetase syndrome reminds us to stay grounded in the fundamentals of clinical care: careful listening, purposeful examination, and directed use of tests.

B.F. MANDELL

## 1-MINUTE CONSULT

### Is anticoagulation appropriate for all patients with portal vein thrombosis? 611

No. The decision is complex and depends on whether the thrombosis is acute or chronic and on other factors.

B.D. CONFER, I. HANOUNEH, M. GOMES, AND M.C. ALRAIES

## COMMENTARY

### The overdiagnosis of pneumonia 616

We are hospitalizing more patients with "pneumonia," but it has not improved outcomes.

V. PRASAD

## EDITORIAL

### Another perspective: Reducing the overtreatment of pneumonia 619

Needed are better and faster ways to diagnose pneumonia and find the cause.

T.M. FILE JR.

## THE CLINICAL PICTURE

### Peripheral opacity on plain chest radiography 621

Sometimes, careful observation can detect unusual signs of a common and serious condition.

M.A.R. CHAMSI-PASHA, A.H. ALRAIYES, I. MAMOUN, AND M.C. ALRAIES



## CURRENT DRUG THERAPY

### A practical approach to prescribing antidepressants 625

Although antidepressant drugs do not differ much in their efficacy, a particular drug may be a better choice in a given patient.

E. SHULTZ AND D.A. MALONE JR.

CONTINUED ON PAGE 608

# CLEVELAND CLINIC JOURNAL OF MEDICINE

## Online Features

### Free e-mail alerts

To receive your free e-mail Table of Contents (eTOC) when a new issue of the *Cleveland Clinic Journal of Medicine* is released, just click on "Alerts" from any page at [www.ccm.org](http://www.ccm.org).

It is quick and easy. All you need is your e-mail address. No other registration information is required.

### Social Networking

To post a *CCJM* article to Facebook or your favorite social networking site, just click on the icon at the bottom of any online article.



CONTINUED FROM PAGE 604

THE CLINICAL PICTURE.....

**More than skin-deep** 632

The patient had oral ulcers, a truncal rash, and blistering lesions on his hands, all of which had been getting worse for 9 months.

J.J. LIANG, S.F. CORDES, AND T. E. WITZIG



REVIEW .....

**The jugular venous pressure revisited** 638

Few physical findings are as useful but as undervalued as the estimation of the jugular venous pressure.

J.M.S. CHUA CHIACO, N.I. PARIKH, AND D.J. FERGUSON



REVIEW .....

**Hepatocellular carcinoma: Options for diagnosing and managing a deadly disease** 645

Because early diagnosis improves the chances of survival, it is important to identify patients who would benefit from surveillance.

A.R. MURALI, C. ROMERO-MARRERO, F. AUCEJO, AND K.V.N. MENON



REVIEW .....

**Antisynthetase syndrome: Not just an inflammatory myopathy** 655

With its variety of clinical presentations, it should be in the differential diagnosis for patients with unexplained interstitial lung disease.

S. CHATTERJEE, R. PRAYSON, AND C. FARVER

DEPARTMENTS .....

**CME Calendar** 667

**Directions for taking CME tests online** 668

To receive CME credit, read any or all of the CME-certified articles in this issue (those that carry the CME logo), then go to [www.ccm.org](http://www.ccm.org) to take the test for the article or articles you select. It should take up to 1 hour to complete the activity for each article.

Release date: October 1, 2013

Expiration date: September 30, 2014

# UPCOMING FEATURES

- A new class of drugs for type 2 diabetes
- Dense breasts: What do we tell patients?
- Obesity in the elderly: Controversies, challenges
- Insomnia in cancer patients: Underrecognized, undertreated
- Myasthenia gravis: Newer therapies, sustained improvement
- Albuminuria: Whom to test, how to test, what to do
- How to spot heritable breast cancer
- How to manage insulin before surgery



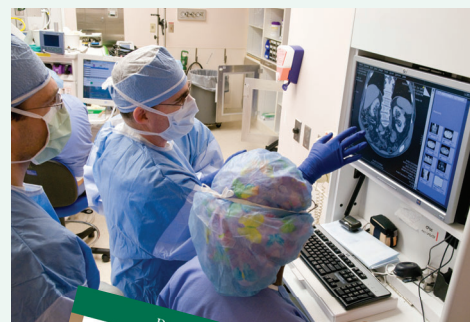

DEDICATED TO LIFELONG LEARNING  
CLEVELAND CLINIC JOURNAL OF MEDICINE