

# TABLE OF CONTENTS

## FROM THE EDITOR .....

### Fire, skin, and fat: 376

#### Inflammation, psoriasis, and cardiovascular disease

The connection between psoriasis and atherosclerosis is not well understood, but we should be vigilant about cardiovascular risk factors in these patients.

B.F. MANDELL

## COMMENTARY .....

### The apples and oranges of cost-effectiveness 377

Cost-effectiveness analysis, our best tool for comparing apples and oranges, is itself a lot like apples and oranges.

V. PRASAD

## THE CLINICAL PICTURE.....

### Anemia, leukocytosis, abdominal pain, flushing, and bone and skin lesions 384

Physical examination revealed hepatosplenomegaly and an erythematous, maculopapular, confluent rash on the trunk. What is the most likely diagnosis?

I. ÁLVAREZ-TWOSE, S. VAÑÓ-GALVÁN, L. SANCHEZ-MUÑOZ,  
S. FERNANDEZ-ZAPARDIEL, AND L. ESCRIBANO



## MEDICAL GRAND ROUNDS.....

### Acute community-acquired bacterial meningitis 393 in adults: An evidence-based review

Can we rule it out based on the history and physical examination? Is lumbar puncture needed, and should computed tomography of the head be done first? Which drugs should we start empirically?

A. BHIMRAJ



## IM BOARD REVIEW.....

### Sudden hypoxia during knee surgery 401

Fat embolism syndrome is an unpredictable condition with varied presentation.

U.A. GALWAY AND D. GUGLIOTTI

## THE CLINICAL PICTURE.....

### Superior vena cava syndrome 410

A 60-year-old man developed superior vena cava syndrome due to thrombosis of a central venous catheter used for dialysis.

K. SHAHEEN AND M.C. ALRAIES

CONTINUED ON PAGE 374

# CLEVELAND CLINIC JOURNAL OF MEDICINE

## Online Features

### Free e-mail alerts

To receive your free e-mail Table of Contents (eTOC) when a new issue of the *Cleveland Clinic Journal of Medicine* is released, just click on "Alerts" from any page at [www.ccm.org](http://www.ccm.org).

It is quick and easy. All you need is your e-mail address. No other registration information is required.

### Social Networking

To post a *CCJM* article to Facebook or your favorite social networking site, just click on the icon at the bottom of any online article.



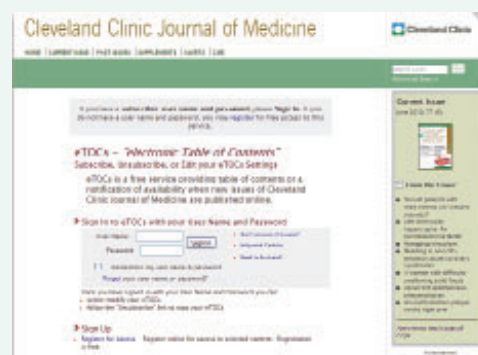

CONTINUED FROM PAGE 372



REVIEW

**Psoriasis:  
Evolving treatment for a complex disease** 413

Although topical steroids and phototherapy are mainstays of treatment, biologic agents give new hope to patients with severe disease.

J. VILLASEÑOR-PARK, D. WHEELER, AND L. GRANDINETTI

THE CLINICAL PICTURE

**A skin lesion after cardiac catheterization** 424

Two days after coronary angiography, the patient developed pain, cyanosis, and lesions on the sole of his foot. What is the most likely diagnosis?

S. ARIAS-SANTIAGO, J. ANEIRO-S-FERNÁNDEZ, V. CARRIEL, J. ORGAZ-MOLINA, M. GONZÁLEZ-ANDRADES, A. BUENDÍA-EISMAN, AND M. ALAMINOS



REVIEW

**UV protection and sunscreens:  
What to tell patients** 427

Some measures are straightforward, but sunscreens have been a source of confusion in their labeling and SPF ratings.

P.C. JOU, R.J. FELDMAN, AND K.J. TOMECKI



PATIENT INFORMATION

**How to avoid damaging ultraviolet light** 437

DEPARTMENTS

**CME Calendar** 438

**Directions for taking CME tests online** 439

To receive CME credit, read any or all of the CME-certified articles in this issue (those that carry the CME logo), then go to [www.ccjm.org](http://www.ccjm.org) to take the test for the article or articles you select. It should take up to 1 hour to complete the activity for each article.

Release date: June 1, 2012

Expiration date: May 31, 2013

# UPCOMING FEATURES

- **Renal denervation:**  
What role in treating resistant hypertension?
- **Dengue fever:**  
A reemerging concern for travelers
- **Heart failure:**  
Can left ventricular devices fill the transplant gap?
- **Chronic kidney disease in African Americans:**  
Earlier onset, faster course
- **Genetic counselors:**  
Our partners in personalized care
- **Cellulitis and its mimics**



DEDICATED TO LIFELONG LEARNING  
**CLEVELAND CLINIC JOURNAL OF MEDICINE**