TABLE OF CONTENTS

FROM THE EDITOR.....

Zoster is more than 'just' a viral infection

For some viruses, such as varicella-zoster virus, striking and confusing clinical manifestations can appear long after the initial infection.

B.F. MANDELL

REVIEW

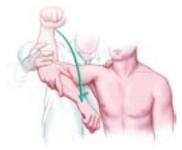

The painful shoulder: 473 When to inject and when to refer

Many physicians find shoulder pain difficult to sort out and treat. However, most cases can be diagnosed in a 5-minute history and physical examination and treated with a combination of physical therapy, injections, and time.

M.J. CODSI

The protean neurologic manifestations of varicella-zoster virus infection

Varicella-zoster virus reactivation can produce a number of neurologic complications, including herpes zoster (shingles), postherpetic neuralgia, vasculopathy, myelitis, neurologic disease without rash, and necrotizing retinitis.

M.A. NAGEL AND D.H. GILDEN

MEDICAL GRAND ROUNDS ...

Cardiovascular medicine update 2007: Perioperative risk, carotid angioplasty, drug-eluting stents, stronger statins

Should patients with coronary artery disease who need noncardiac surgery undergo angioplasty first to lessen their perioperative risk? Is percutaneous carotid angioplasty an acceptable alternative to open surgery? Are drug-eluting stents safe in the long term? What is the best regimen and goal for managing lipid levels in patients with coronary artery disease?

M.S. LAUER

CONTINUED ON PAGE 471

■ The Cleveland Clinic Journal of Medicine is peer-reviewed and indexed in *Index Medicus*.



EDITORIAL STAFF

BRIAN F. MANDELL, MD, PhD Editor-in-Chief DAVID D. K. ROLSTON, MD Deputy Editor PHILLIP E. CANUTO Executive Editor RAY BORAZANIAN Managing Editor
DAVID A. HUDDLESTON Manuscript Editor
JOSEPH A. PANGRACE Medical Art Director AMY SLUGG MOORE Patient Education Editor

PUBLISHING OPERATIONS

PETER G. STUDER Publisher
BRUCE M. MARICH Production Manager
IRIS TRIVILINO Department Coordinator LAURIE WEISS Billing/Accounting

CUSTOM PROGRAMS

GLENN R. CAMPBELL Executive Editor
KATHY DUNASKY Production Manager

ASSOCIATE EDITORS

472

489

505

DREW ALLEN, DO ALEJANDRO C. ARROLIGA, MD ARMAN T. ASKARI, MD MIHIR R. BAKHRU, MD DAVID BRONSON MD DANIEL J. BROTMAN, MD WILLIAM D. CAREY, MD GARY FRANCIS, MD KATHLEEN FRANCO-BRONSON, MD STEVEN M. GORDON, MD BRIAN GRIFFIN, MD GARY HOFFMAN, MD BYRON J. HOOGWERF, MD AMIR JAFFER, MD GURJIT KAUR, DO DERK W. KRIEGER, MD MANDY C. LEONARD, PharmD ANGELO A. LICATA, MD, PhD ATUL C. MEHTA. MD FRANKLIN A. MICHOTA, MD

ROBERT M. PALMER, MD

CURTIS RIMMERMAN, MD DOUGLAS SEIDNER, MD BERNARD J. SILVER, MD DONALD G. VIDT, MD WILLIAM S. WILKE, MD MARC WILLIAMS, MD

EDITORS EMERITI

JOHN D. CLOUGH, MD HERBERT P. WIEDEMANN, MD JAMES S. TAYLOR, MD

CLEVELAND CLINIC

DELOS M. COSGROVE, MD President and Chief Executive

CLEVELAND CLINIC DIVISION OF EDUCATION

ANDREW J. FISHLEDER, MD Administrator

REPRINTS: Laurie Weiss 216-444-2661 E-mail ccjm@ccf.org

Cleveland Clinic Journal of Medicine (ISSN 0891-1150) is published monthly by Cleveland Clinic from editorial offices at 9500 Euclid Avenue, Cleveland, OH 44195. Periodicals postage paid at Cleveland, OH, and at additional mailing offices POSTMASTER: Send address changes to the Cleveland Clinic Journal of Medicine, NA32, 9500 Euclid Avenue, Cleveland, OH 44195

STATEMENTS AND OPINIONS expressed in the Cleveland Clinic Journal of Medicine are those of the authors and not necessarily of Cleveland Clinic or its **Board of Trustees**

SUBSCRIPTION RATES: U.S. and possessions: personal \$108; institutional \$134; single copy/back issue \$20. Foreign: \$134; single copy/back issue \$20. Institutional (multiple-reader rate) applies to libraries, schools, hospitals, and federal, commercial, and private institutions and organizations. Individual subscriptions must be in the names of, billed to, and paid by individuals.

SUBSCRIPTIONS, EDITORIAL, BILLING/ACCOUNTING, AND PRODUCTION: (same address as above) • Phone (216) 444-2661 • Fax (216) 444-9385 • E-mail ccjm@ccf.org • Web site www.ccjm.org

ADVERTISING: Joseph Dennehy, Director, Sales and Marketing, 120 Castle Ridge Rd, Manhasset, NY 11030 • Phone (516) 365-8640 • Fax (516) 365-0587 • E-mail JoeDennehv24@aol.com

AUTHORIZATION TO PHOTOCOPY items for internal or personal use is granted by the *Cleveland Clinic Journal of Medicine*, ISSN 0891-1150, published by The Cleveland Clinic, provided that the appropriate fee is paid directly to Copyright Clearance Center, 222 Rosewood Drive, Danvers, MA 01923 USA 978-750-8400. Prior to photocopying items for educational classroom use, please contact Copyright Clearance Center, Inc., at the address above. For permission to reprint material, please fax your request with complete information to the Republication department at CCC, fax (978) 750-4470. For further information visit CCC online at www.copyright.com. To order bulk reprints, see above.

DISCLAIMER: The information in this educational activity is provided for general medical education purposes only and is not meant to substitute for the independent medical judgment of a physician relative to diagnostic and treatment options of a specific patient's medical condition. The viewpoints expressed in this CME activity are those of the authors. They do not represent an endorsement by The Cleveland Clinic Foundation. In no event will The Cleveland Clinic Foundation be liable for any decision made or action taken in reliance upon the information provided through this CME activity.

COPYRIGHT© 2007 THE CLEVELAND CLINIC FOUNDATION. ALL RIGHTS RESERVED. PRINTED IN U.S.A.





UPCOMING FEATURES

- New insights into ischemic heart disease in women
- More shots for teens: HPV, pertussis, meningococcus
- Atypical antipsychotics: New drugs, new challenges
- Modafinil (Provigil) for daytime sleepiness
- Jury still out on lumbar disc surgery vs medical therapy
- Perioperative care of patients with inflammatory bowel disease
- The two faces of HDL
- Better dry than wet: Fluid management in ARDS



JULY 2007

CONTINUED FROM PAGE 471

THE CLINICAL PICTURE

Bilateral parotitis and facial nerve palsy

512

The patient also has anterior uveitis and a small skin lesion. Which underlying condition is most likely?

C.S. KING AND M. ZAPOR

CURRENT DRUG THERAPY.....

514

Buprenorphine maintenance: A new treatment for opioid dependence

New regulations allow physicians who are certified in buprenorphine therapy to offer it in their offices, substantially increasing patient access to treatment for opioid dependence.

G.B. COLLINS AND M.S. MCALLISTER

CARDIOVASCULAR BOARD REVIEW

521

A young woman with severe hypoxemia, electrocardiographic changes, and altered mental status

This case highlights the importance of thorough history-taking and the need to maintain a broad

differential diagnosis, even if the test results seem definitive.

A. KRISHNASWAMY AND A.T. ASKARI

IMAGING IN PRACTICE......

A small pulmonary nodule, found incidentally 531

Most very small nodules are benign, but once identified, they need to be followed.

A.A. CHOWDHRY, P.J. MAZZONE, AND T-L.H. MOHAMMED

DEPARTMENTS...

CME Calendar
CME Self-test Online

534 535

JULY 2007 **471**

■ VISIT OUR WEB SITE AT WWW.CCJM.ORG

CLEVELAND CLINIC JOURNAL OF MEDICINE VOLUME 74 • NUMBER 7